Skeleton



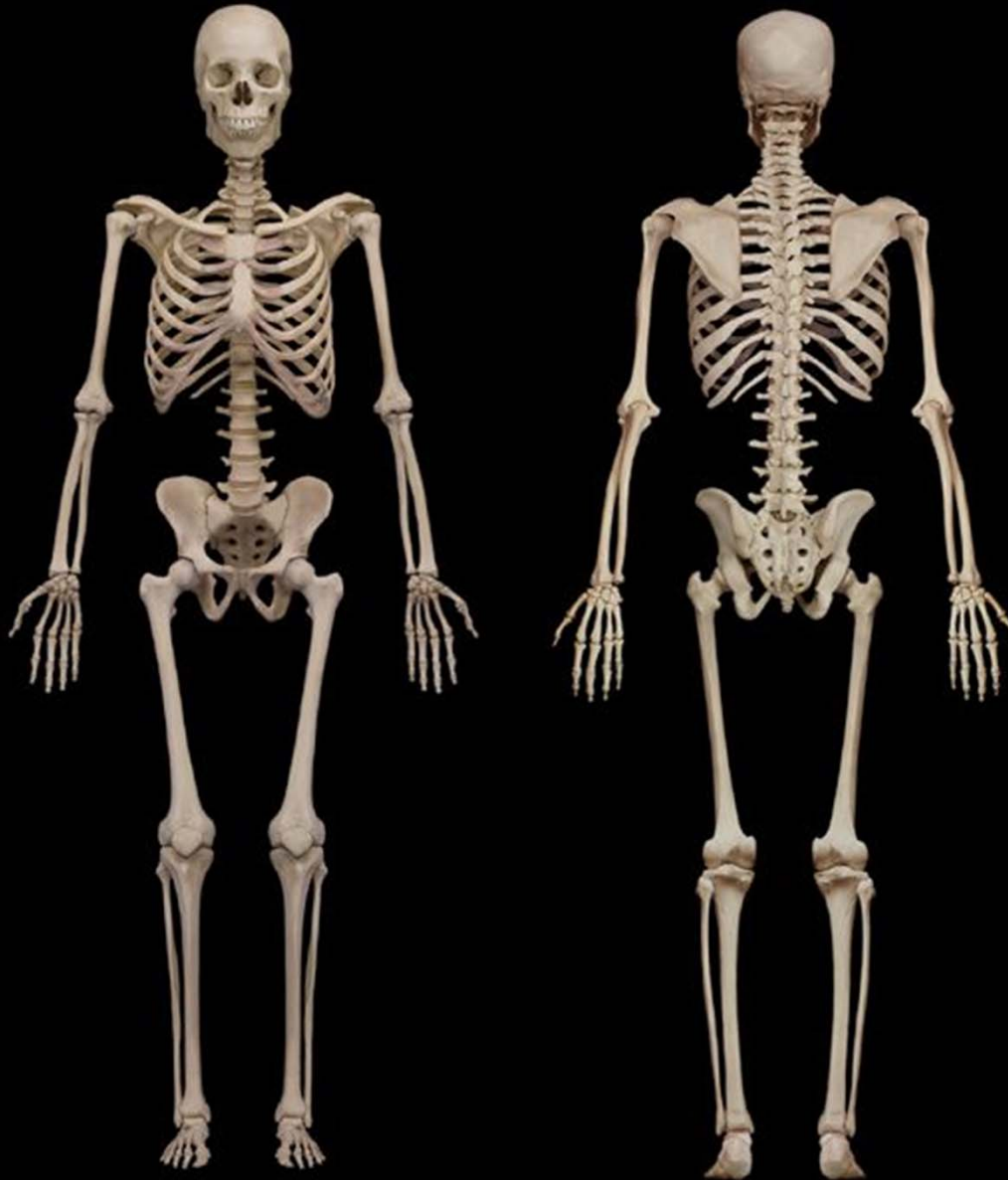

Axial Skeleton



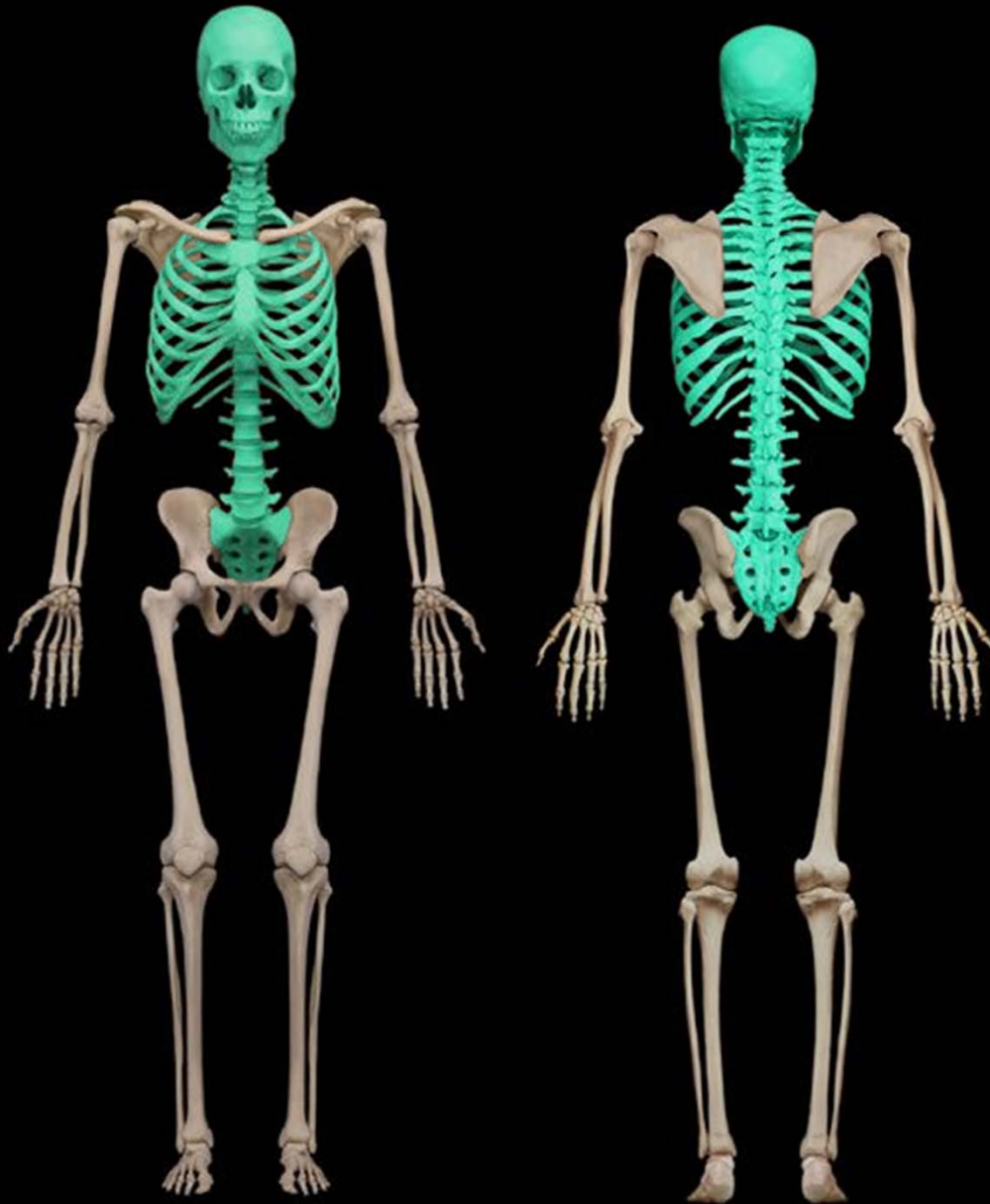

Appendicular Skeleton



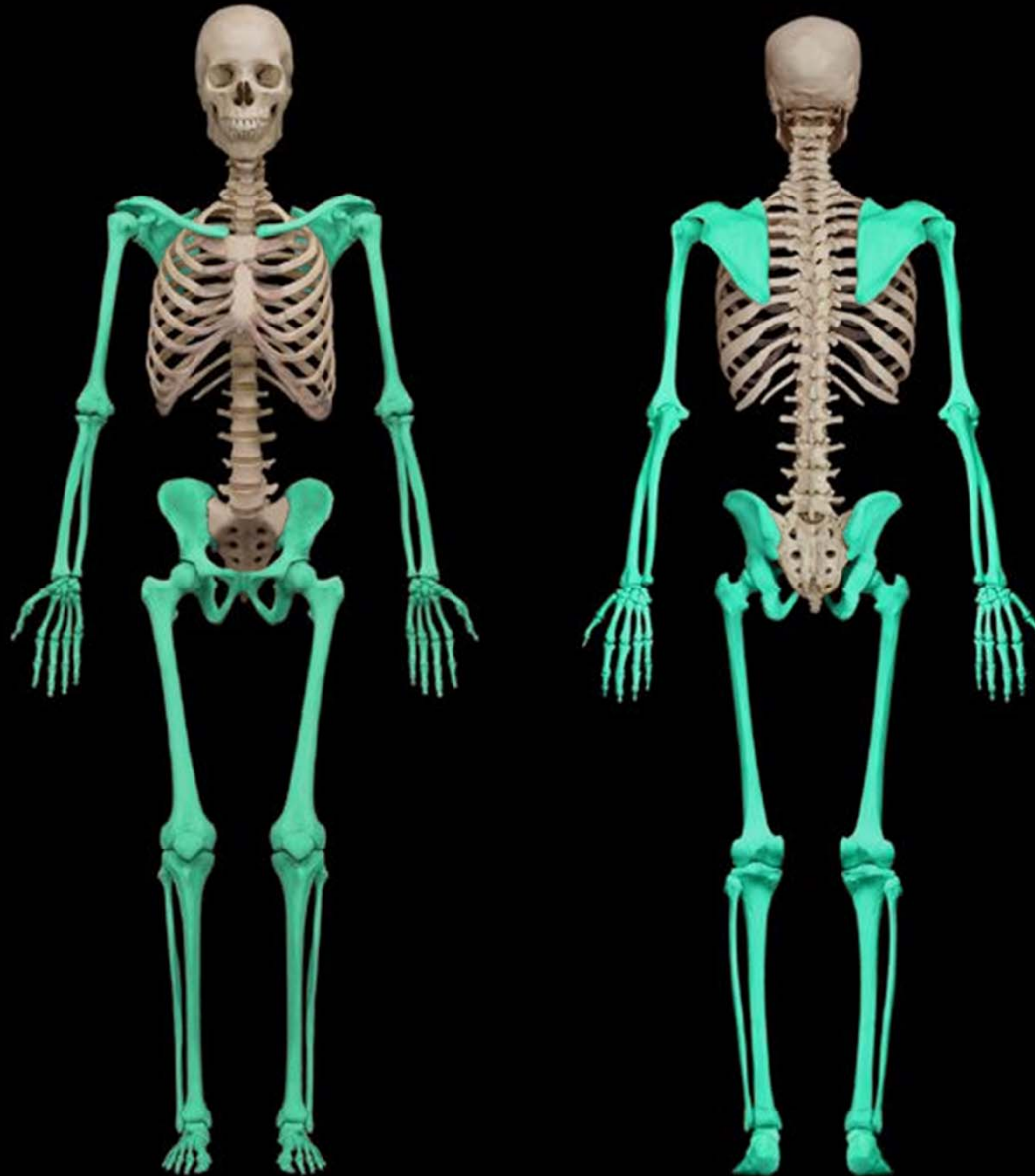

Skull





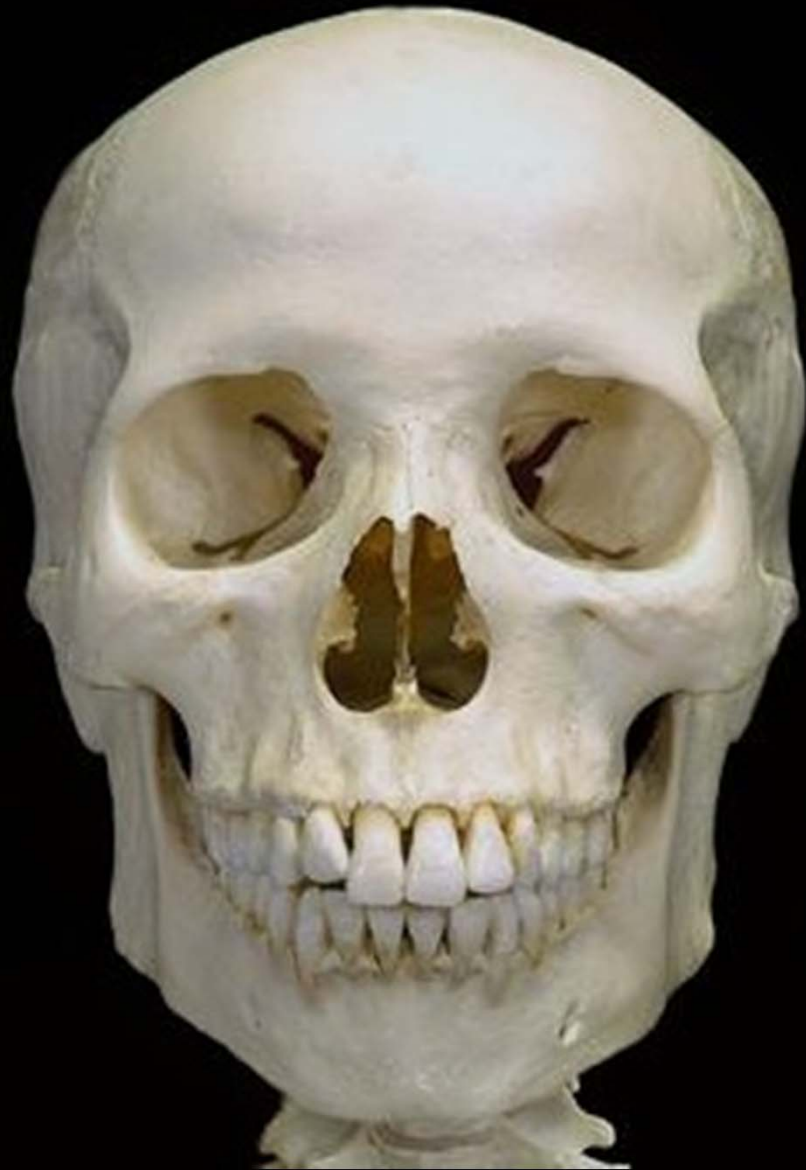

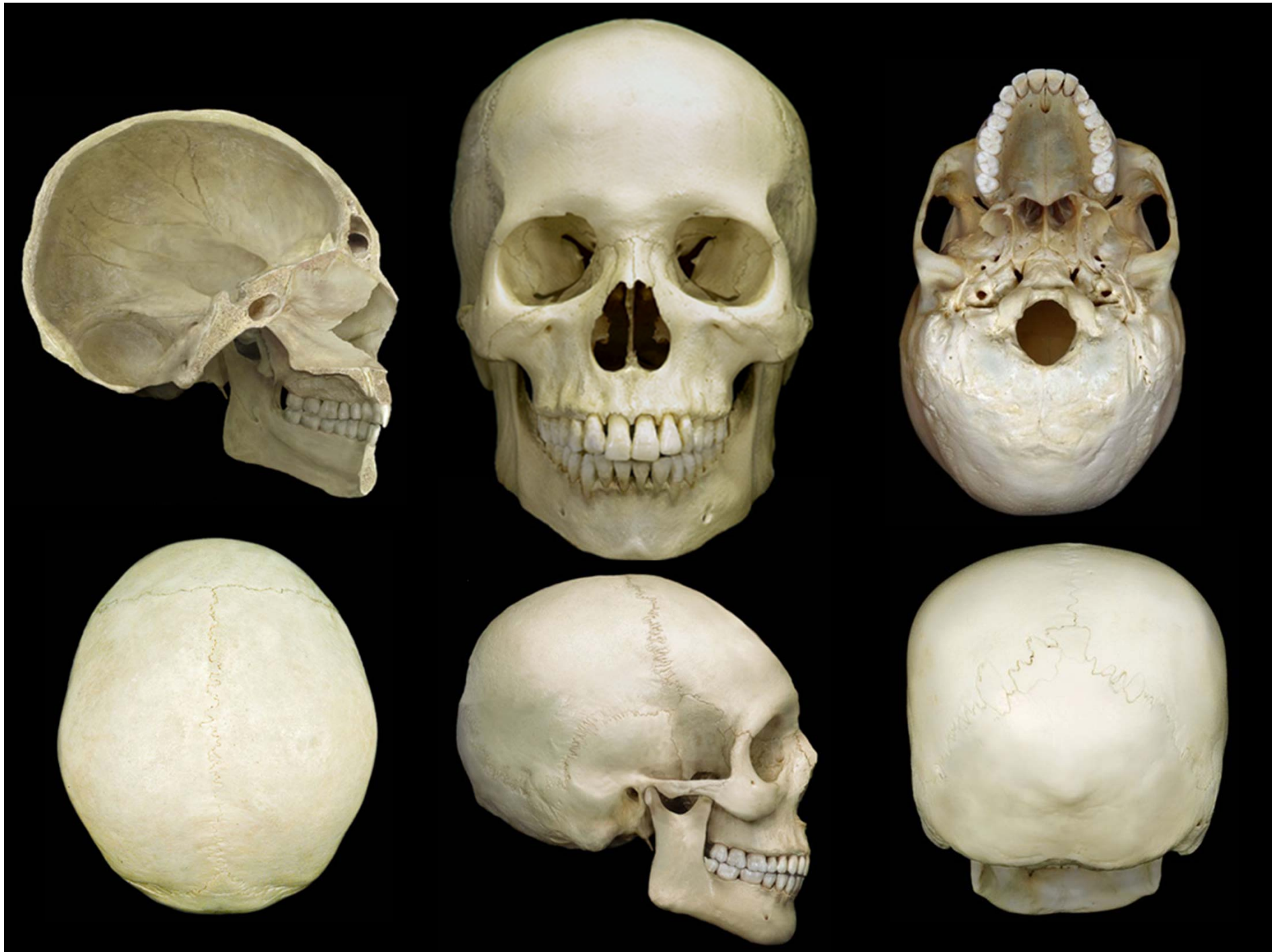

Anterior cranial fossa



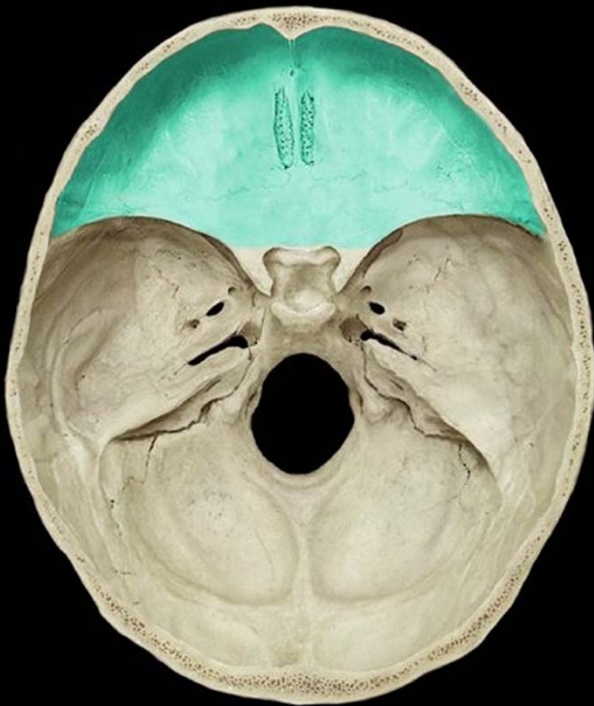

Middle cranial fossa



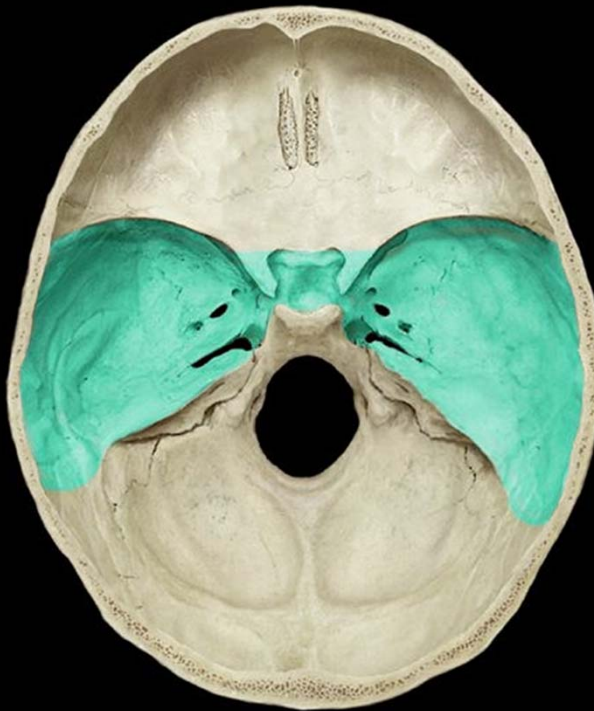

Posterior cranial fossa



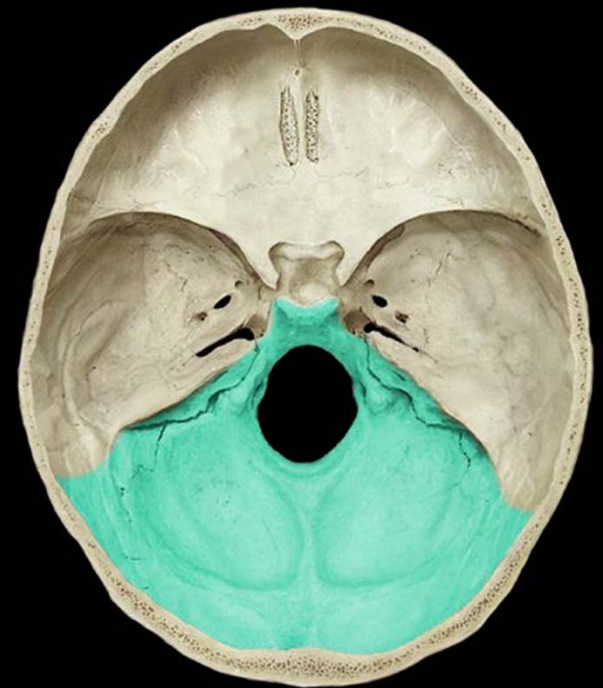

Frontal Bone



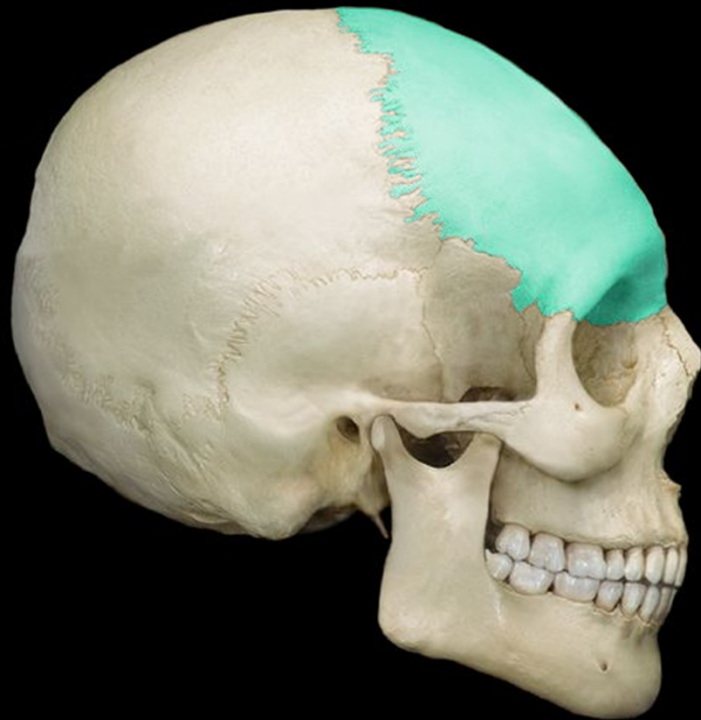

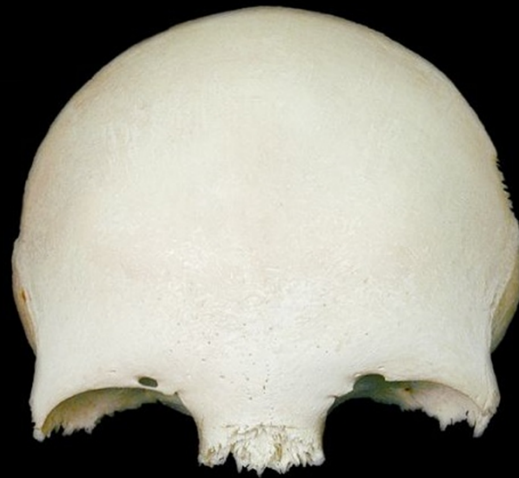

Anterior view



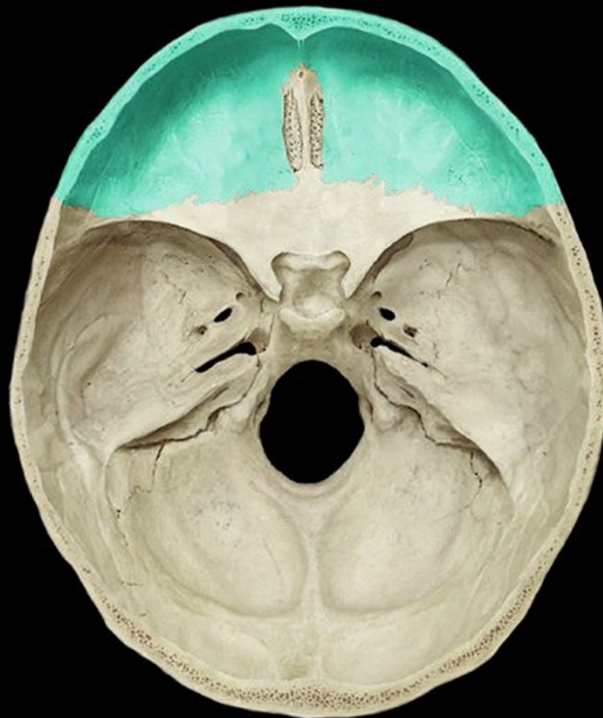

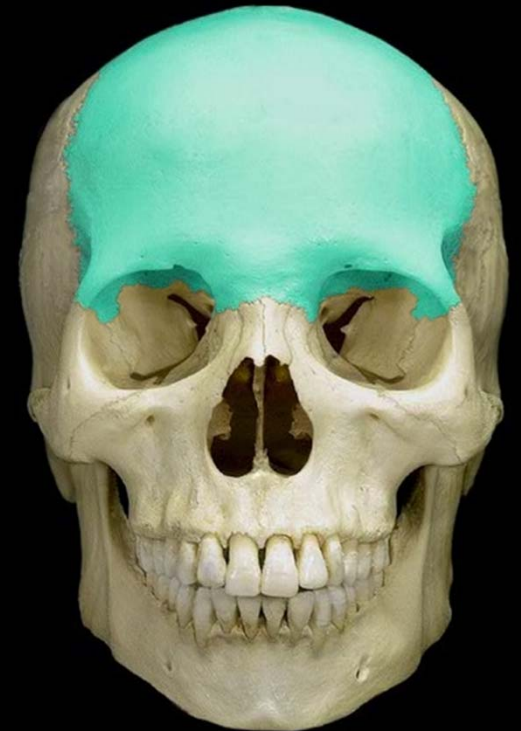

Parietal Bones

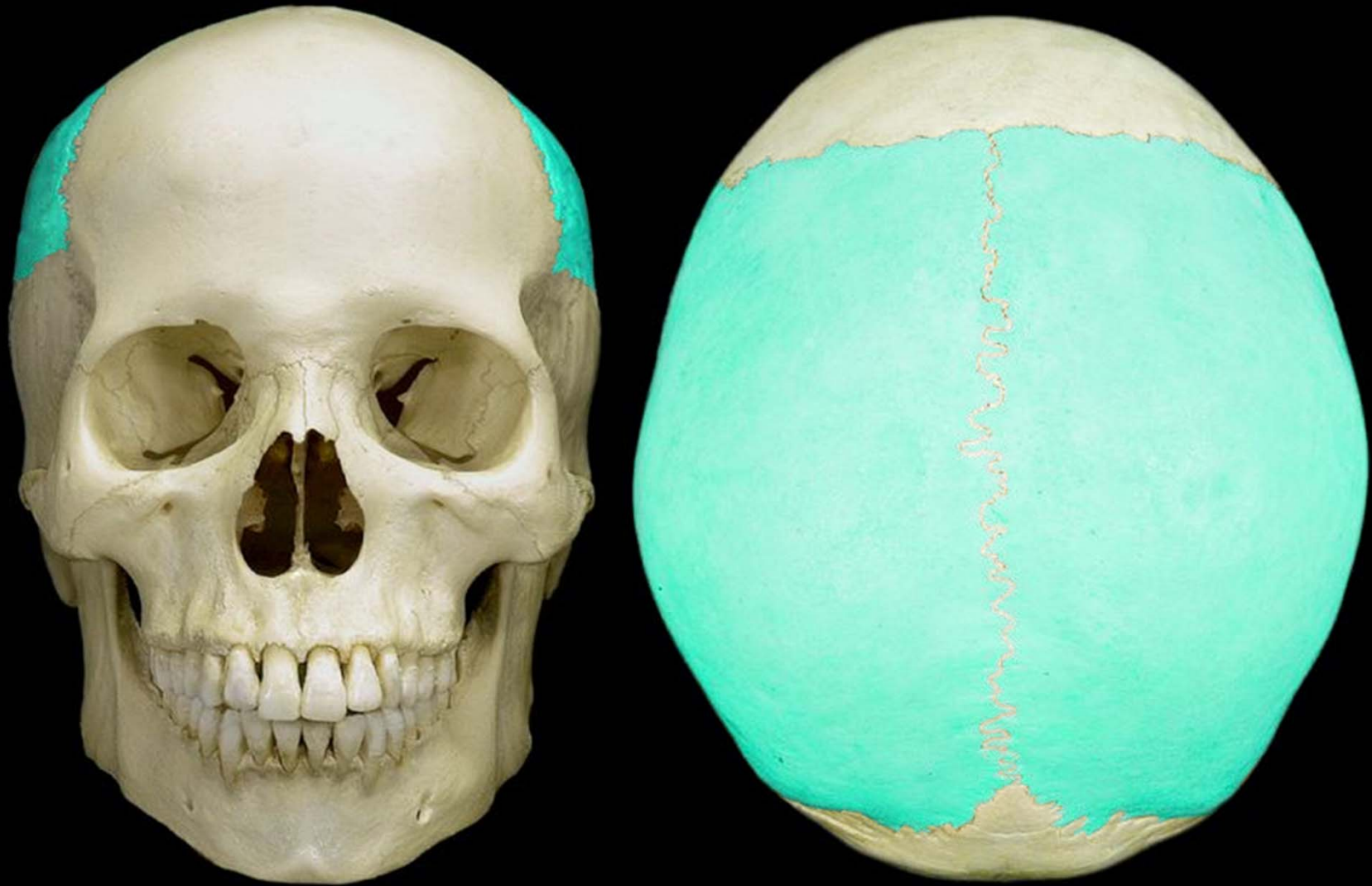

Parietal Bones

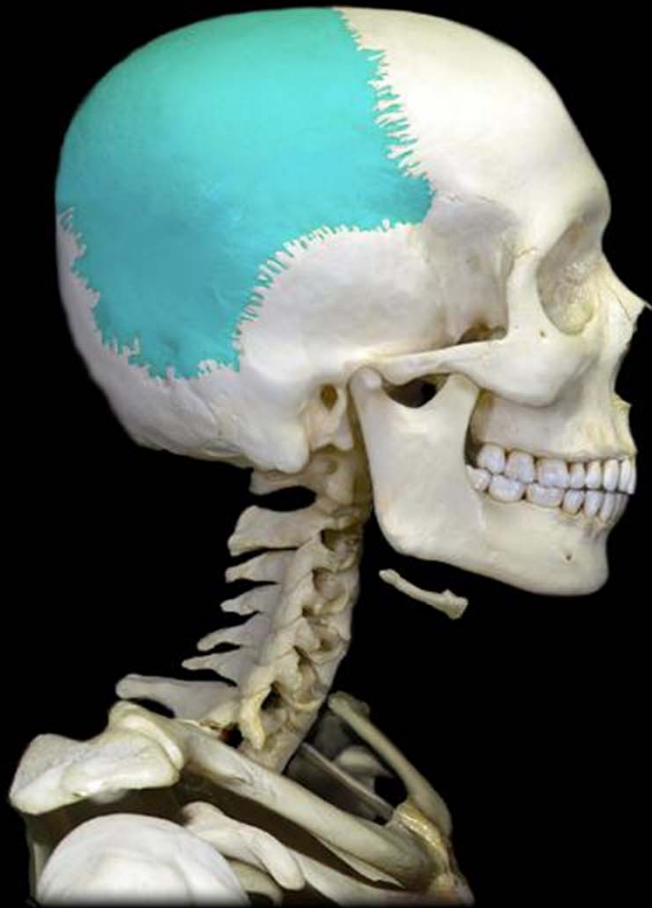

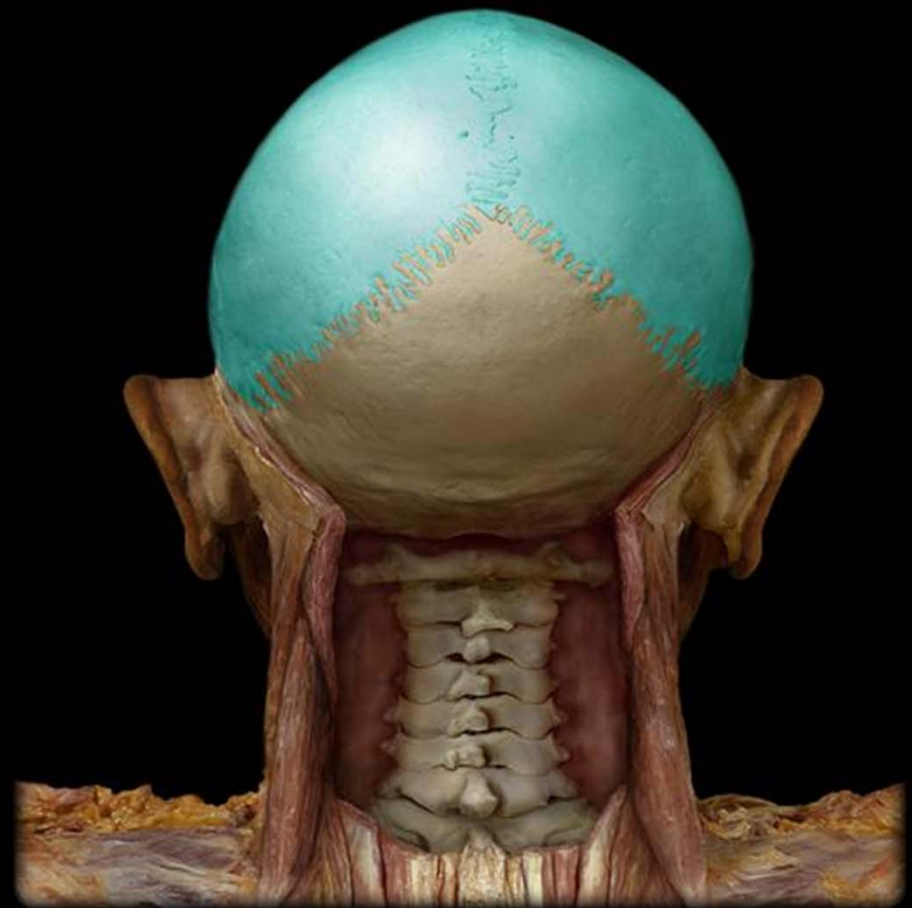

Sutures

Sagittal Suture



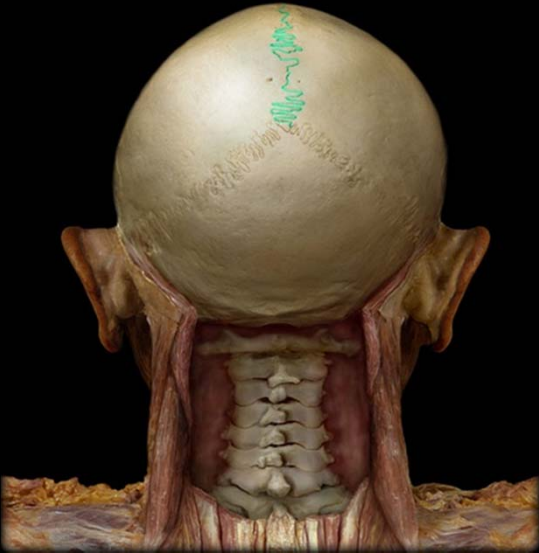

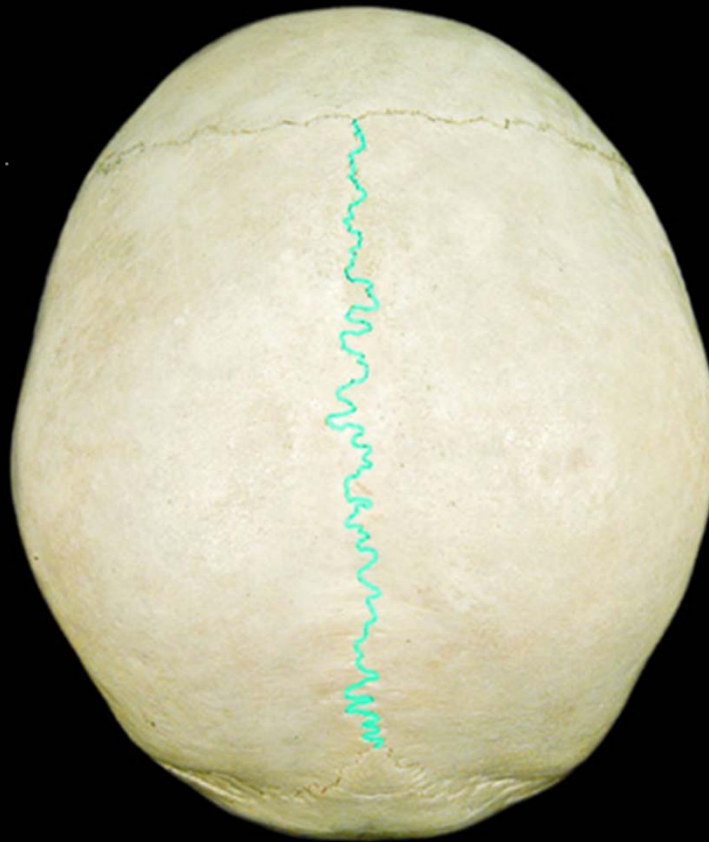

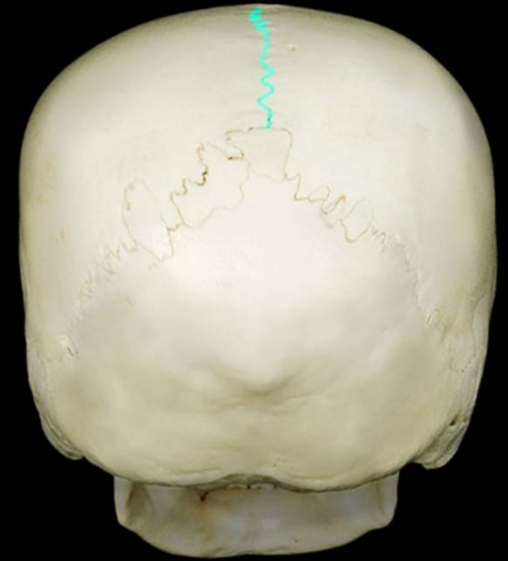

Parietal bones



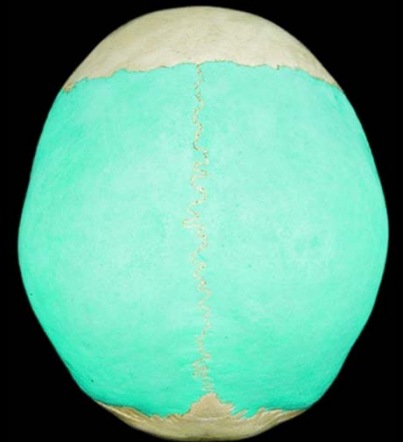

Sutures

Coronal Suture



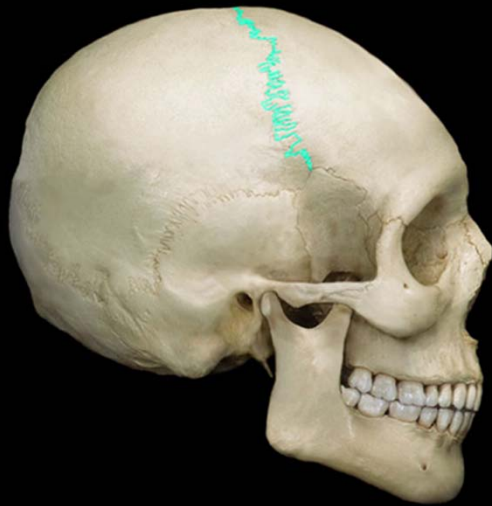

Frontal bone



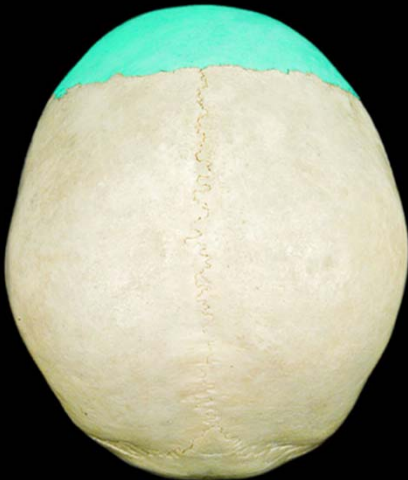

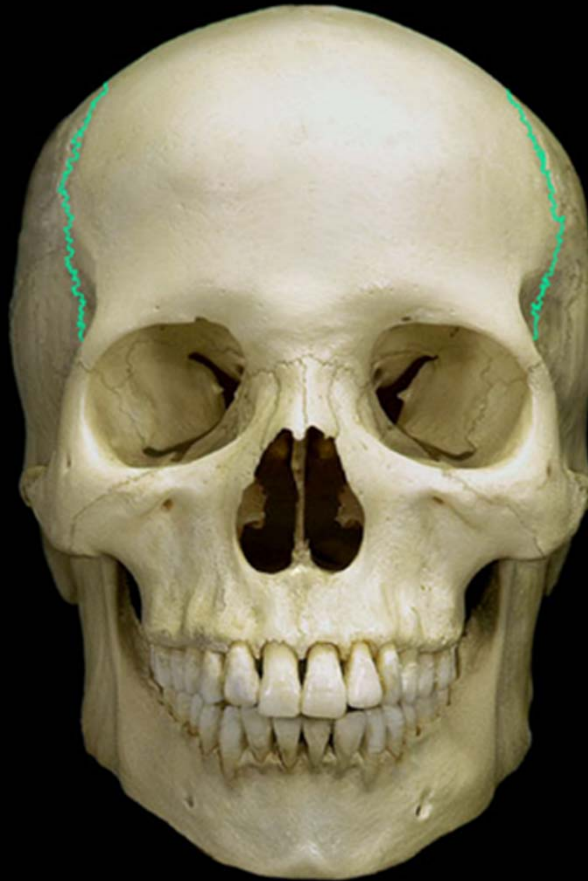

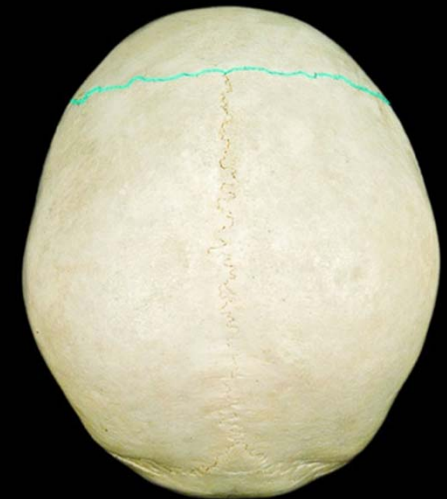

Parietal bones

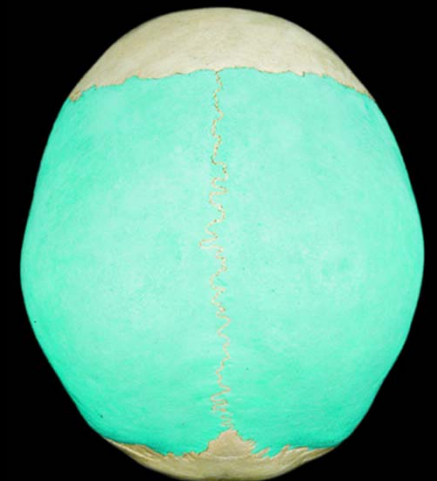

Sutures

Lambdoid Suture



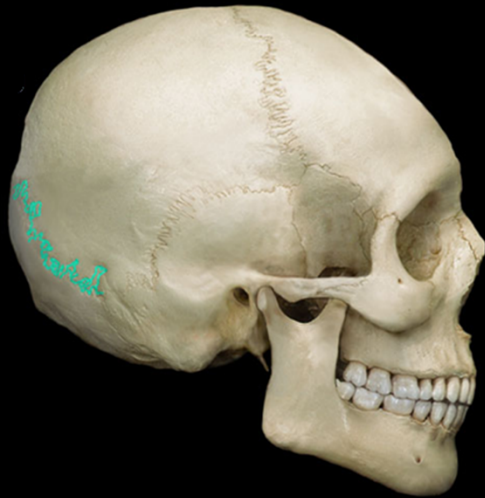

Occipital bone



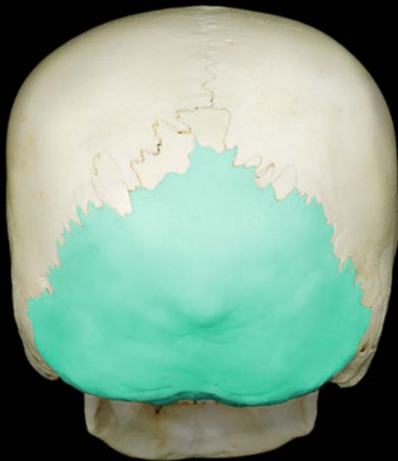

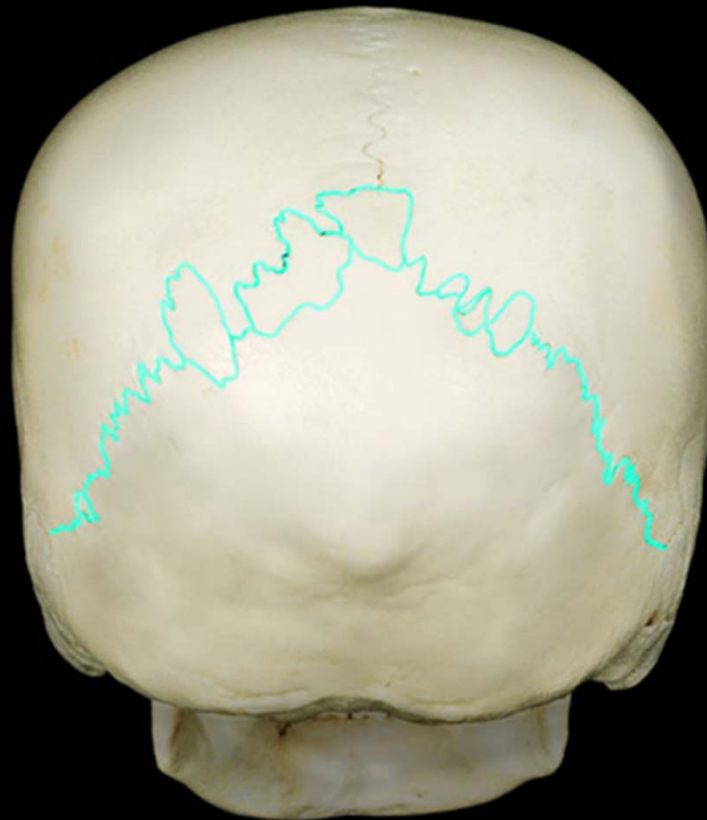

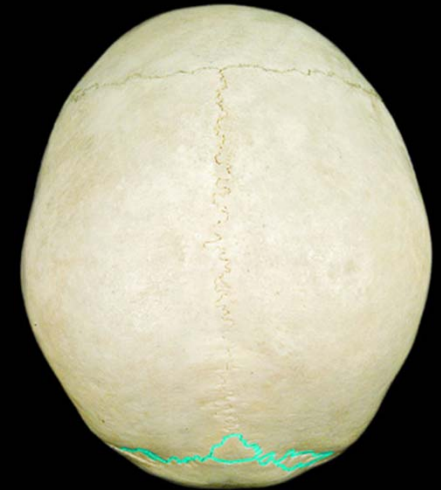

Parietal bones



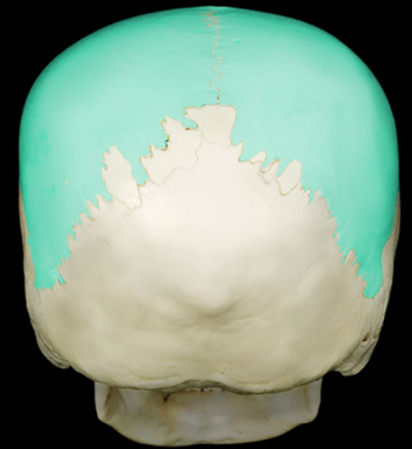

Sutures

Squamous Suture

Parietal bone



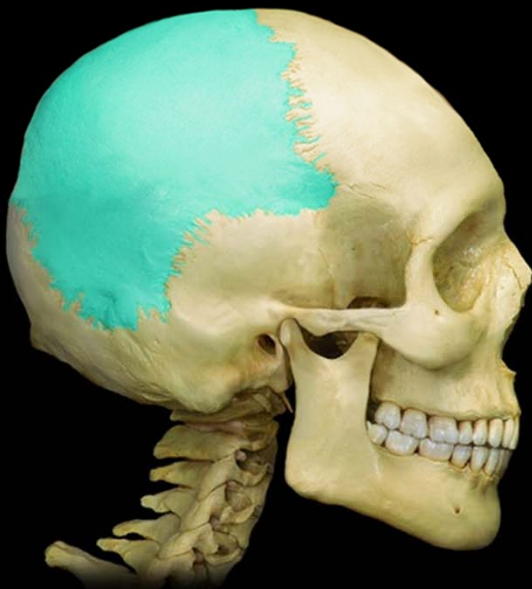

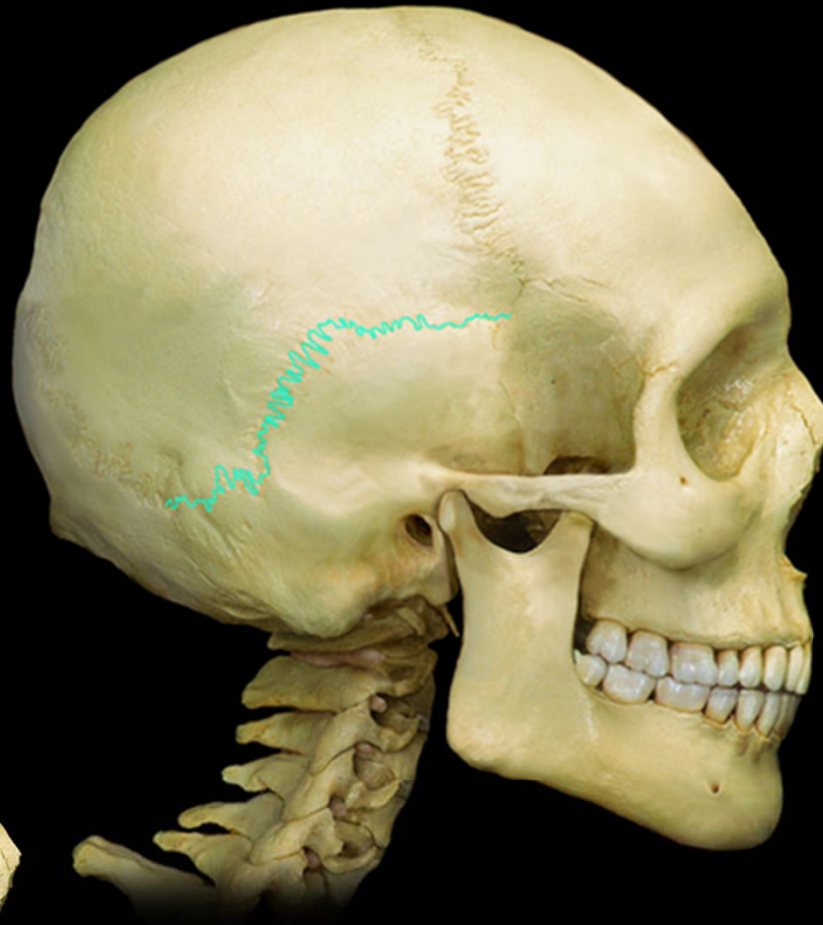

Temporal bone



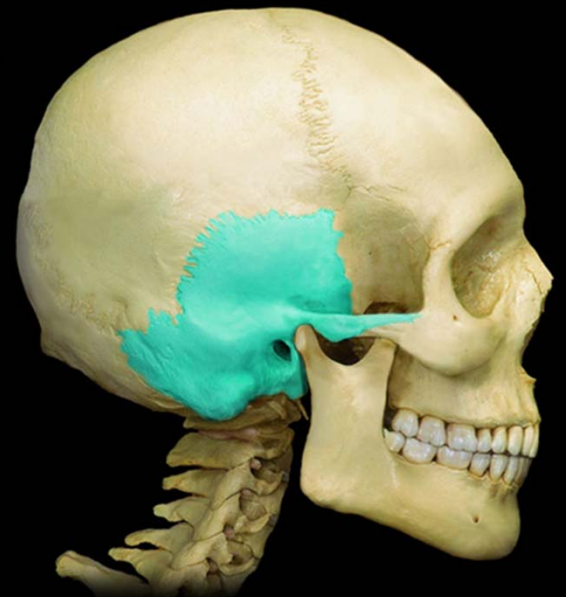

Temporal Bone



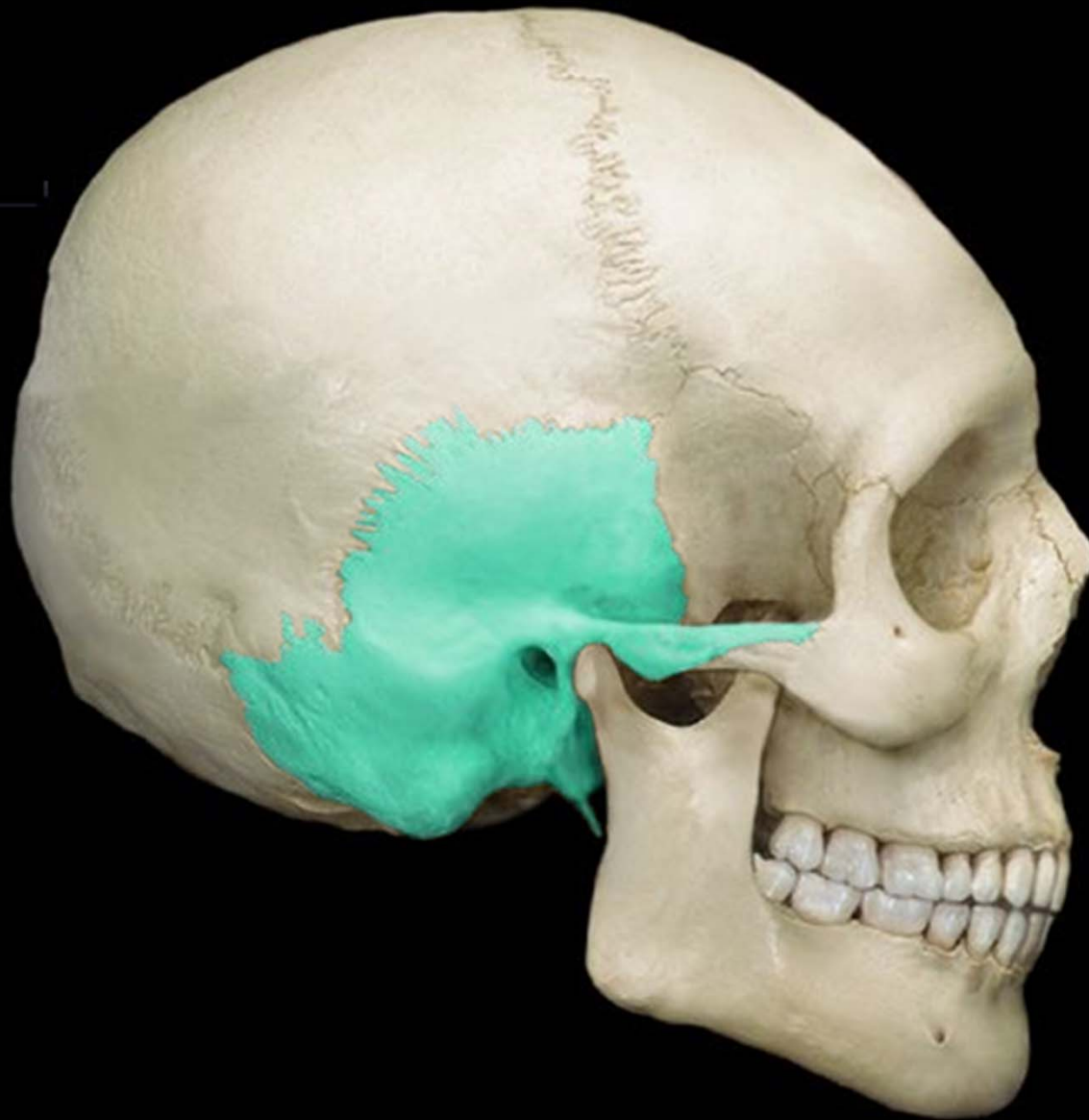

Zygomatic Process



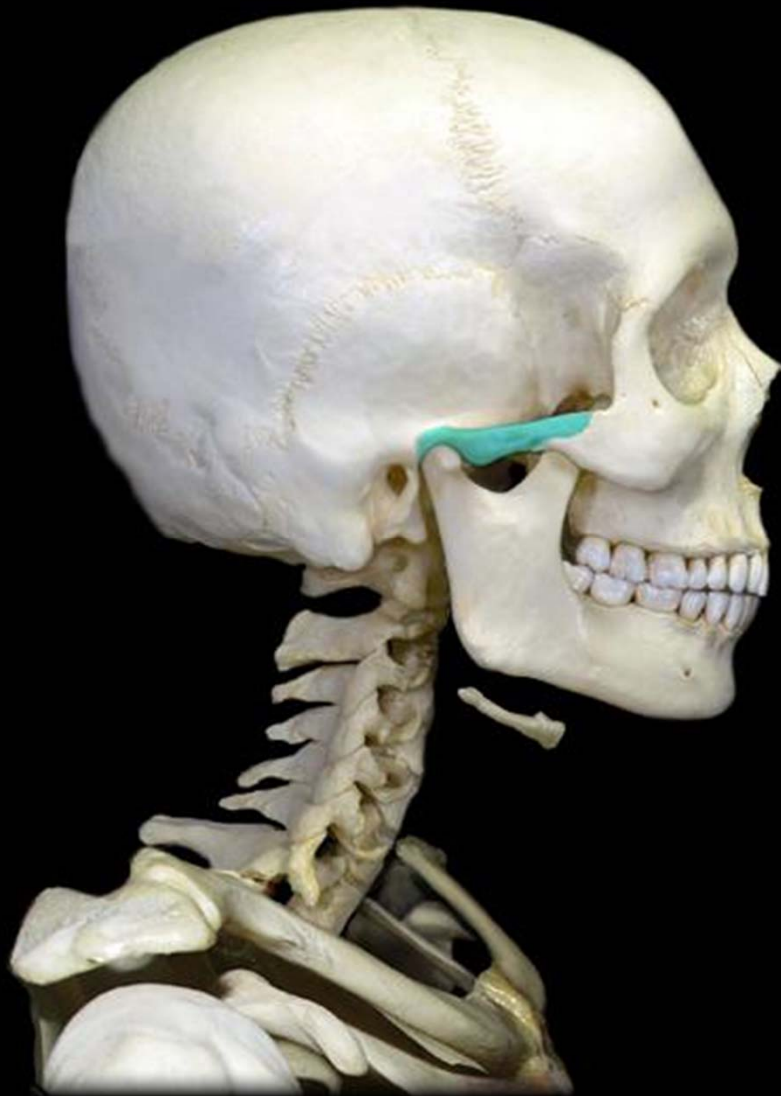

External Acoustic Meatus



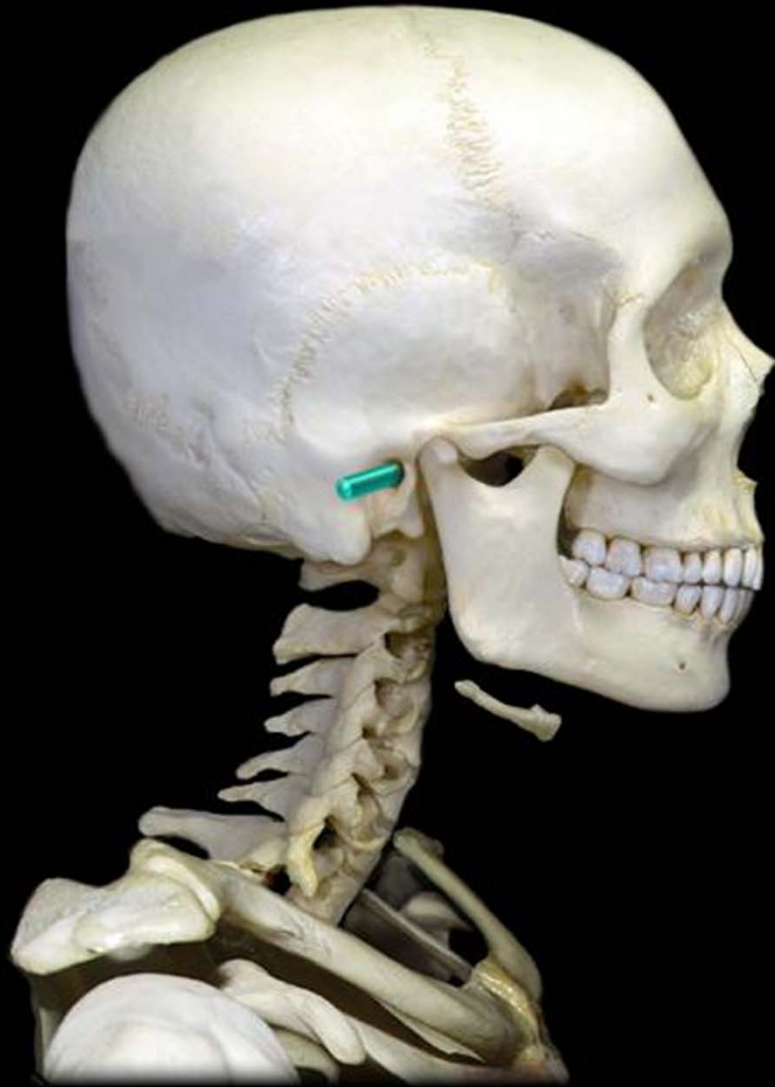

Styloid Process



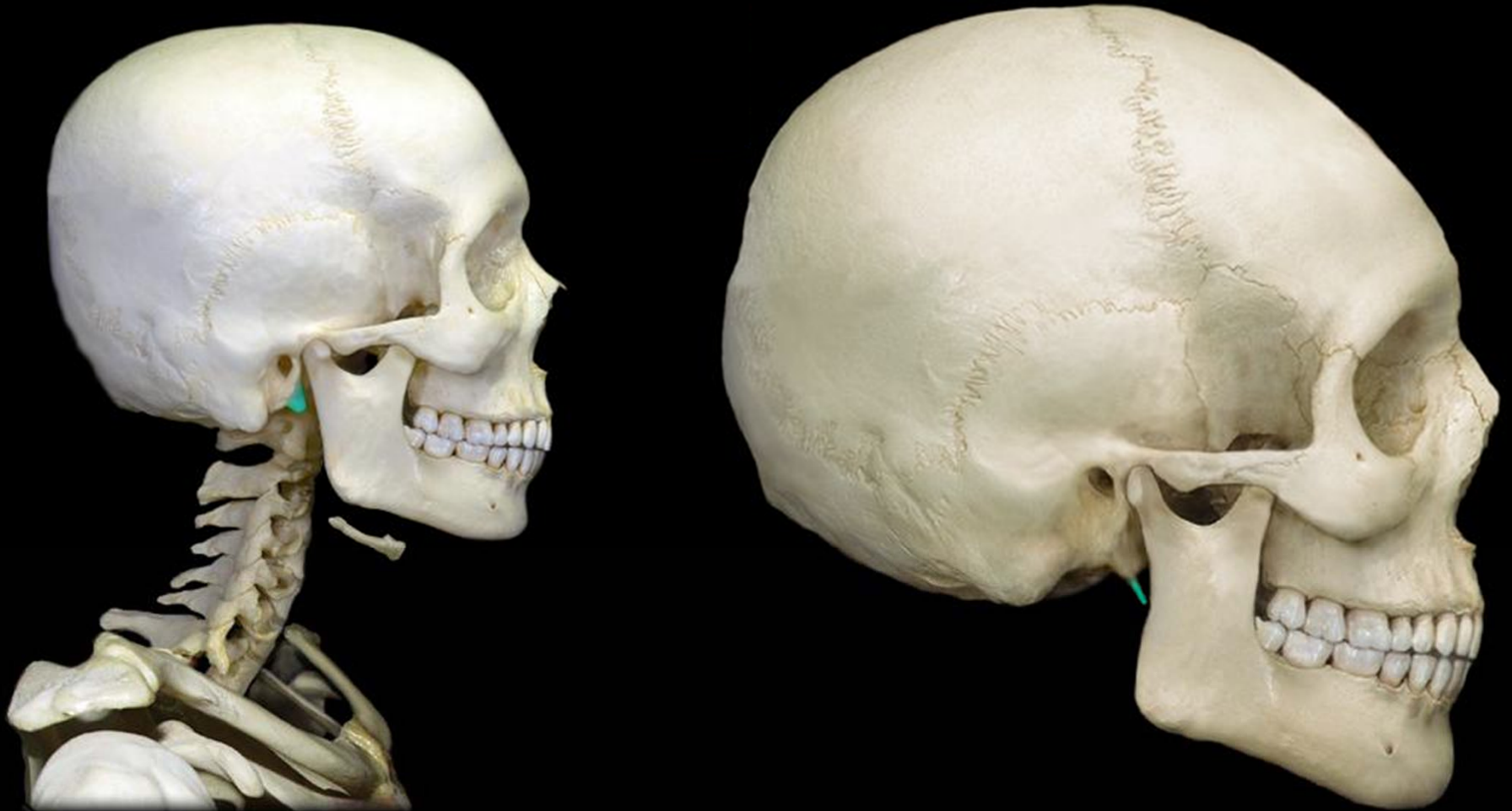

Mastoid Process



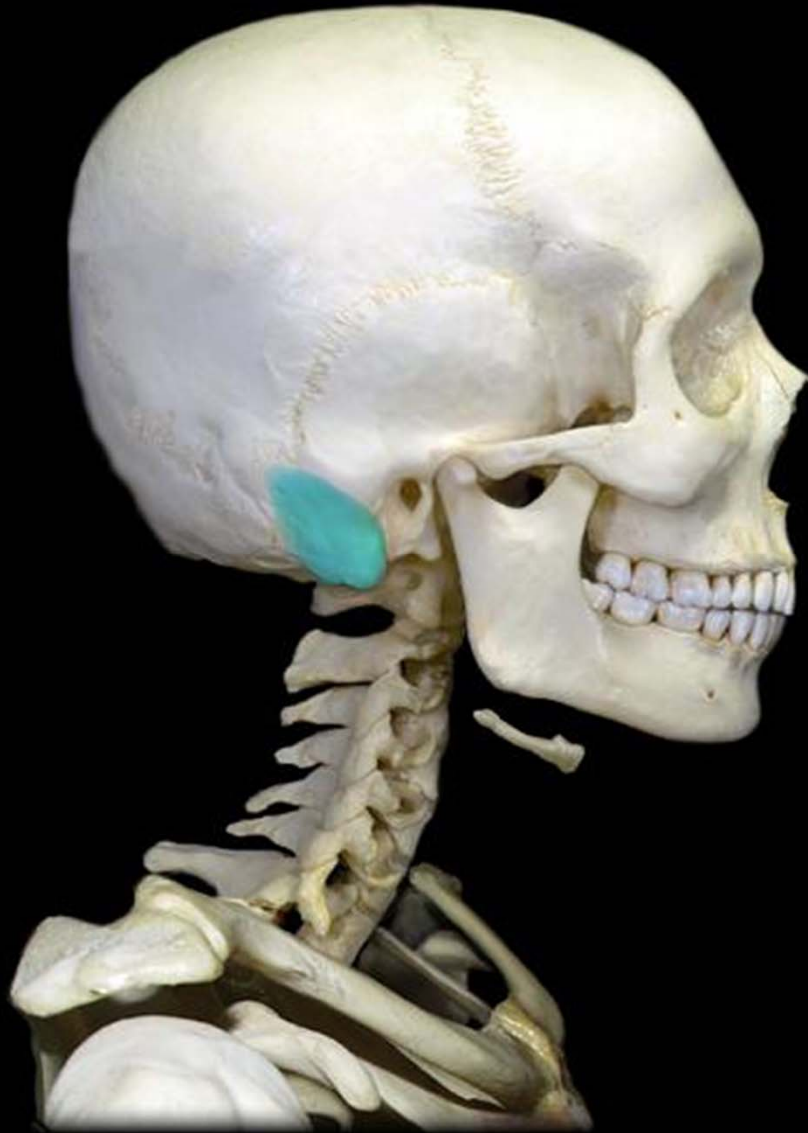

Occipital Bone



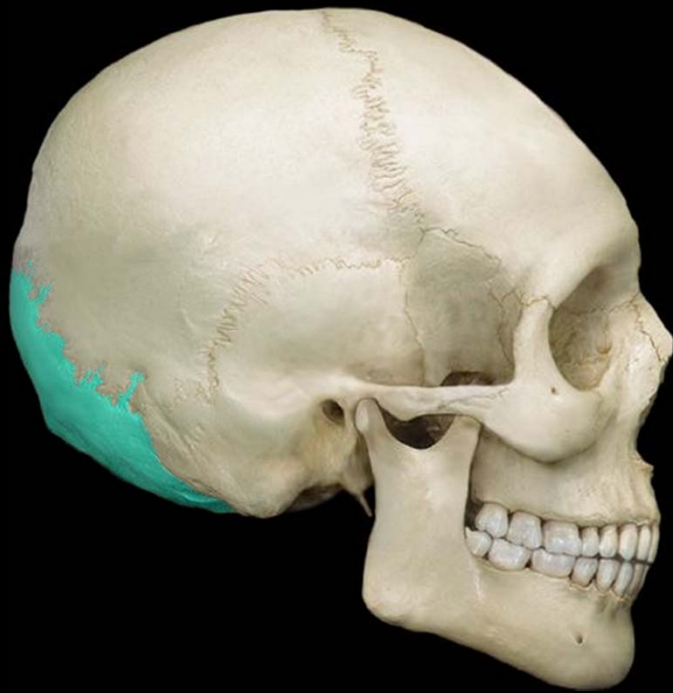

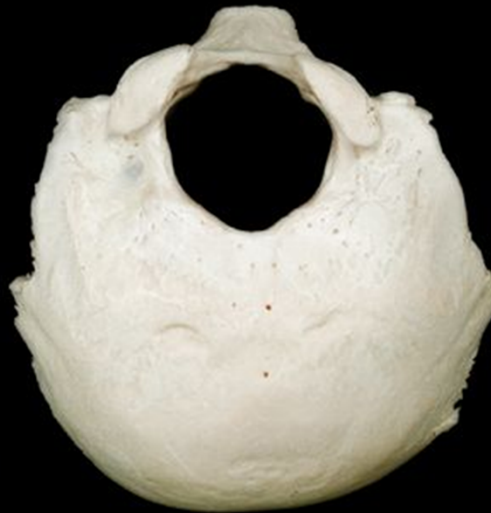

Inferior view



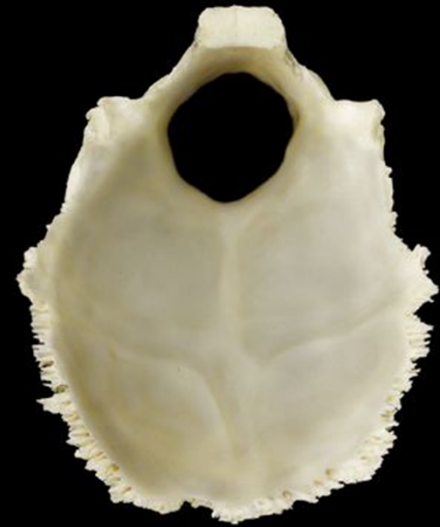

Superior view



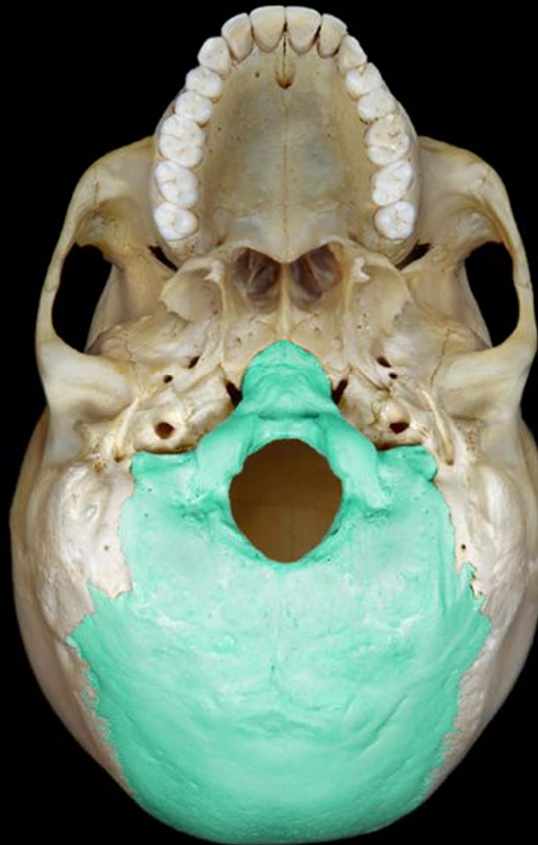

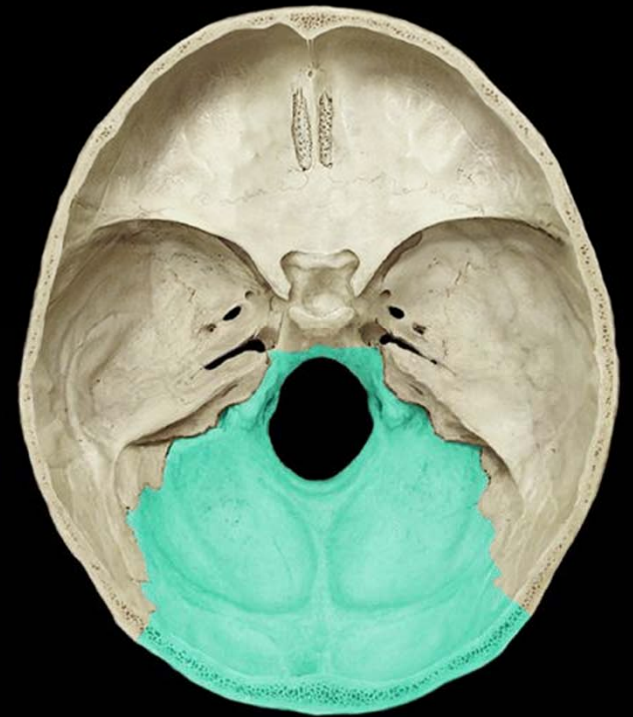

Sphenoid Bone



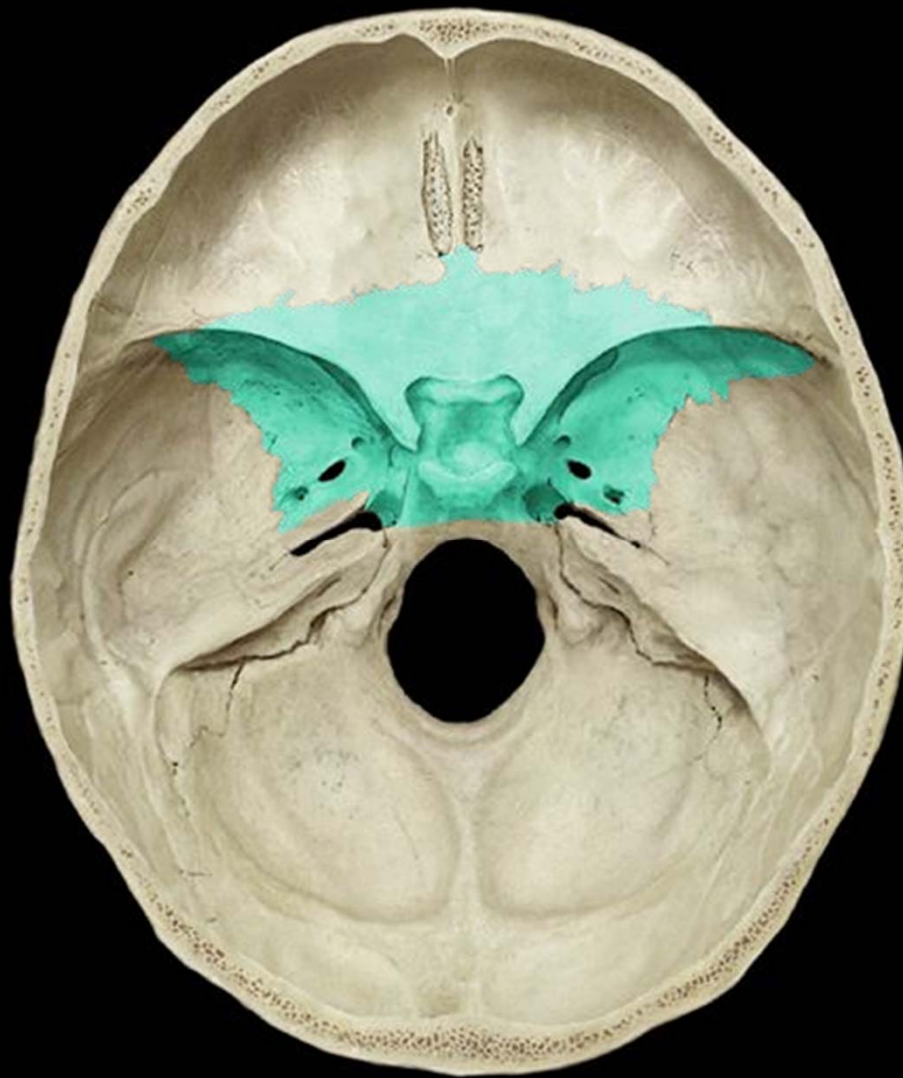

Sphenoid Bone



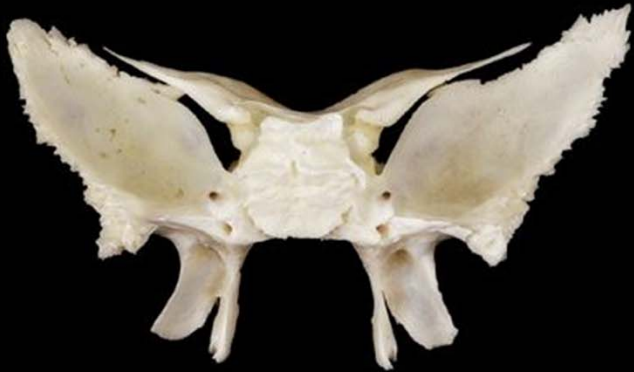

Posterior view



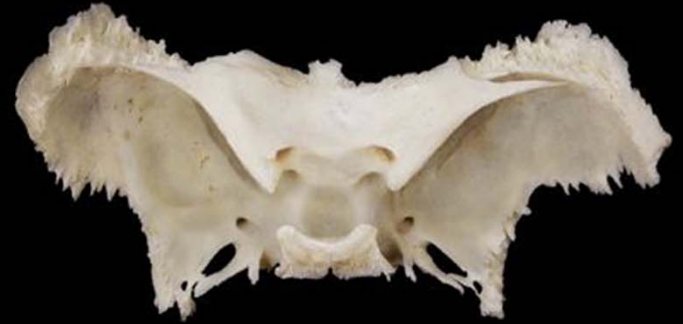

Superior view



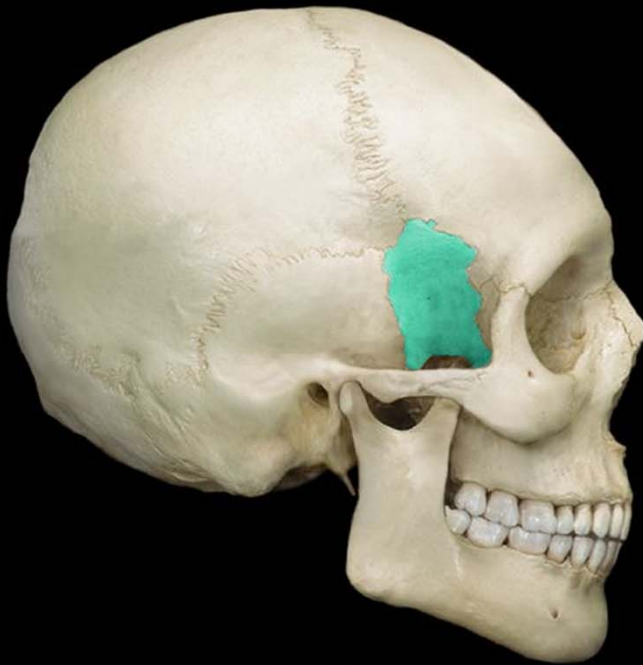

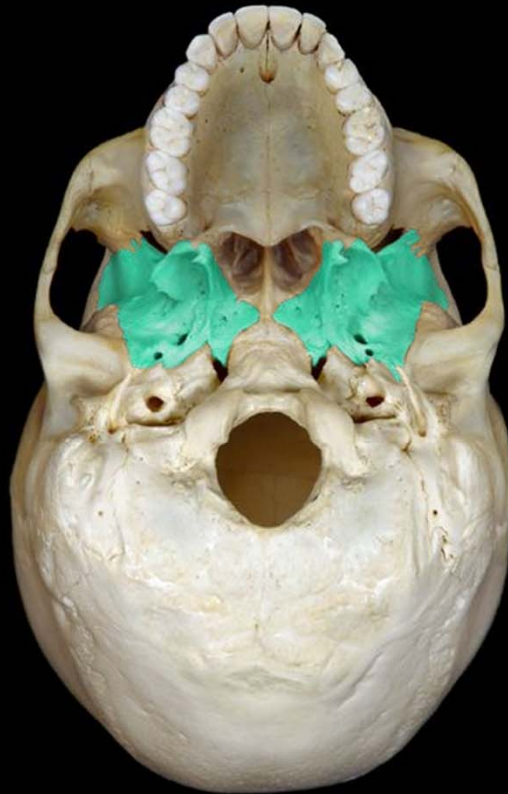

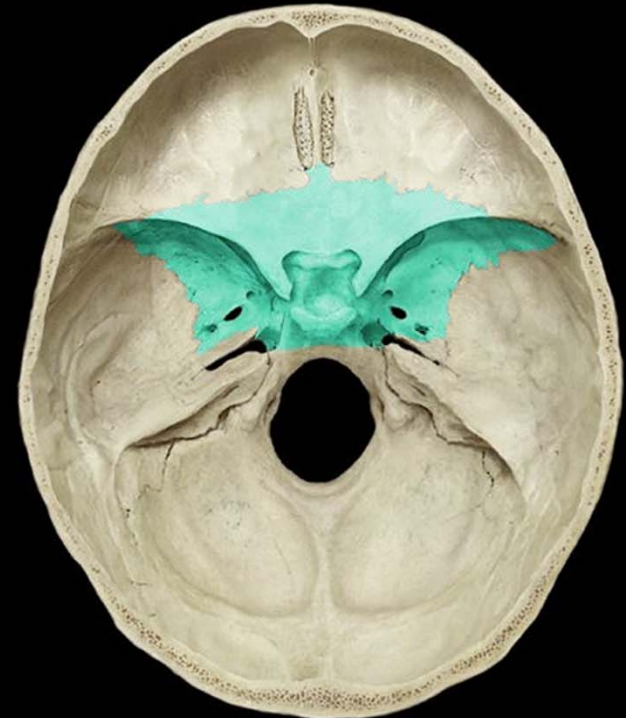

Sella Turcica of Sphenoid

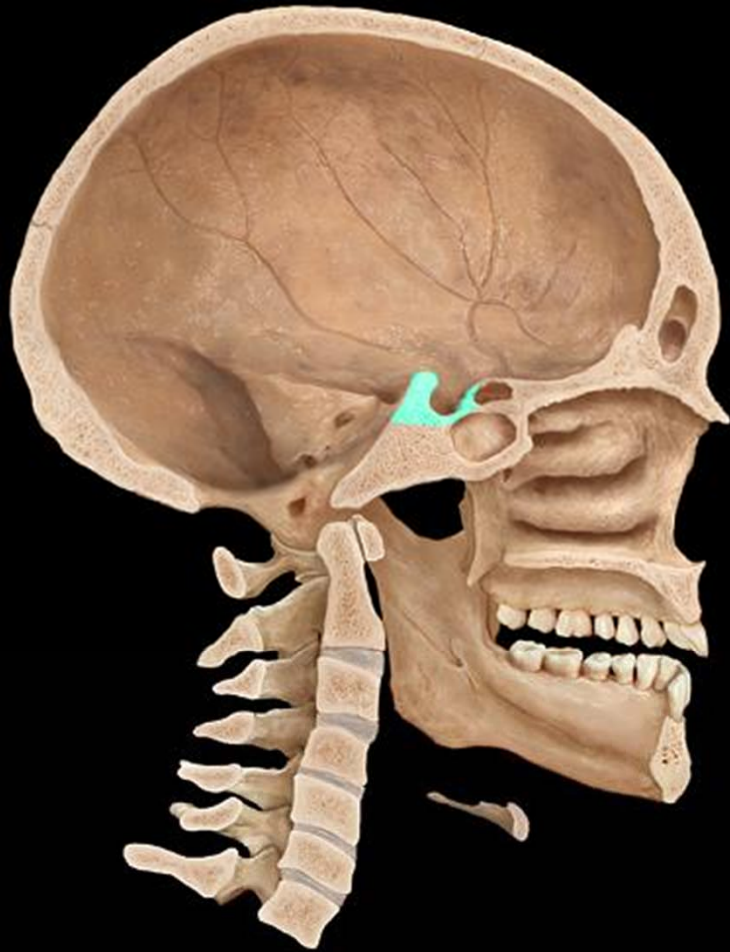

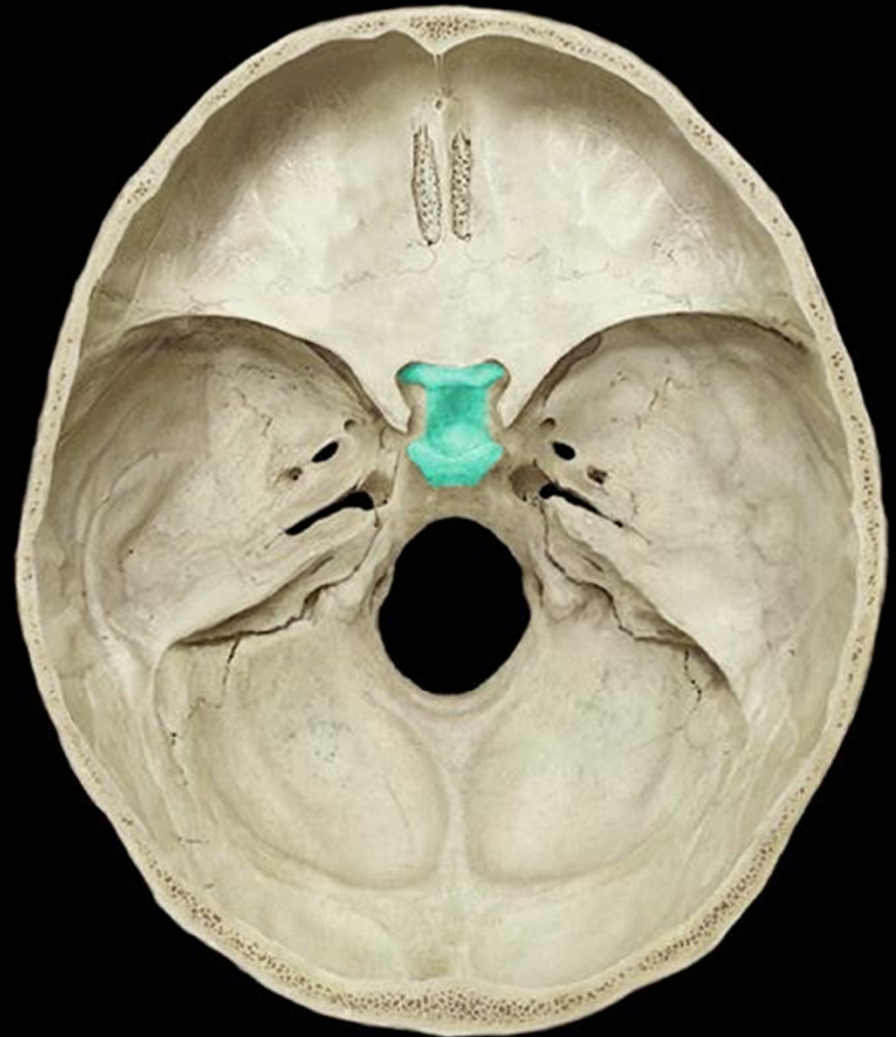

Sphenoid Wings

Greater Wing



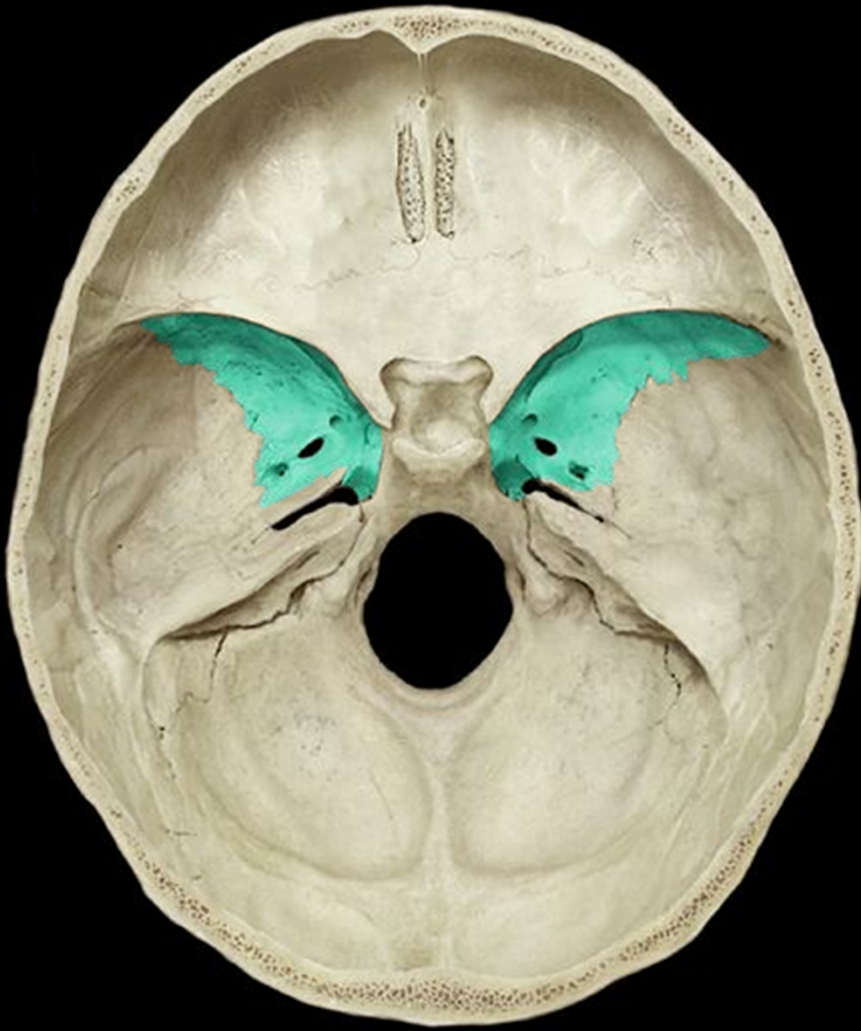

Lesser Wing



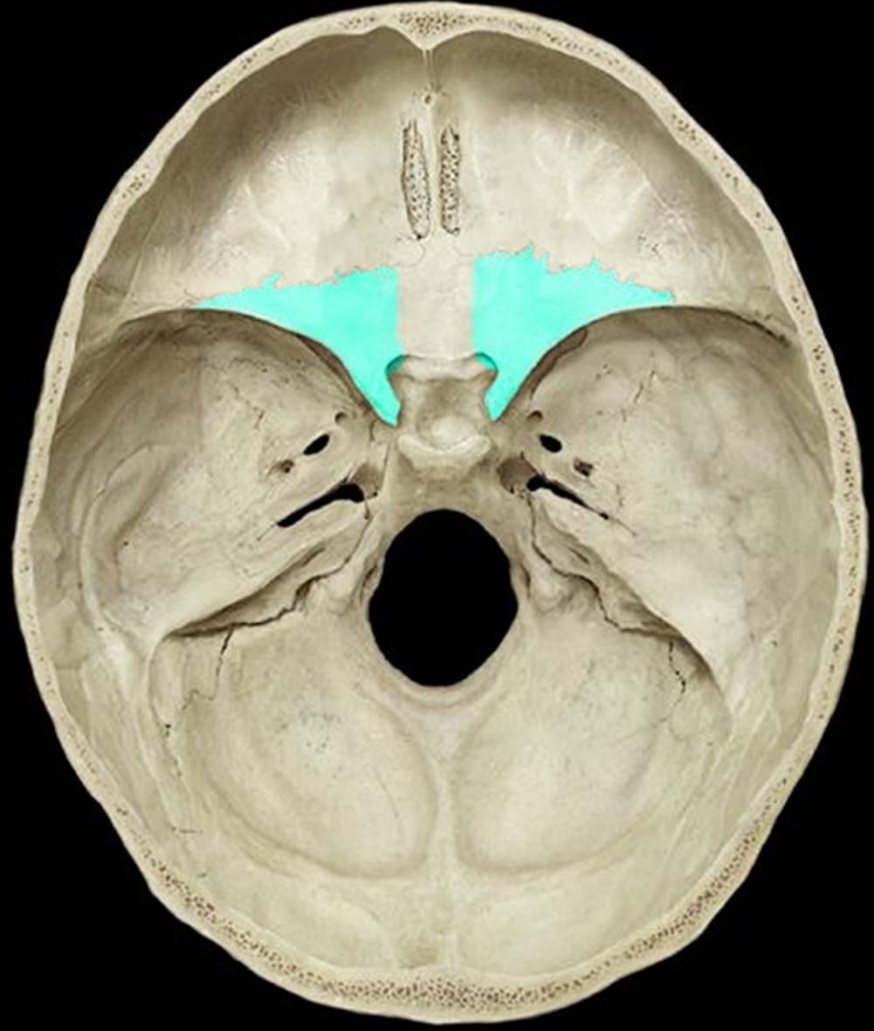

Sphenoid Bone



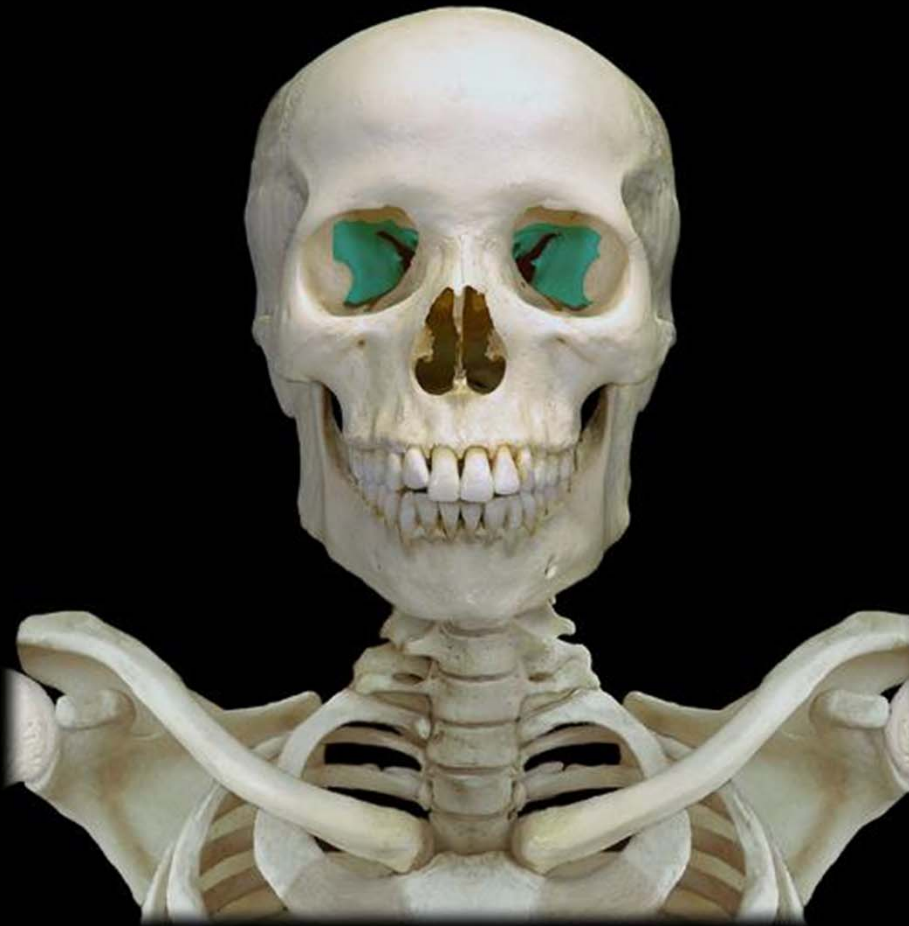

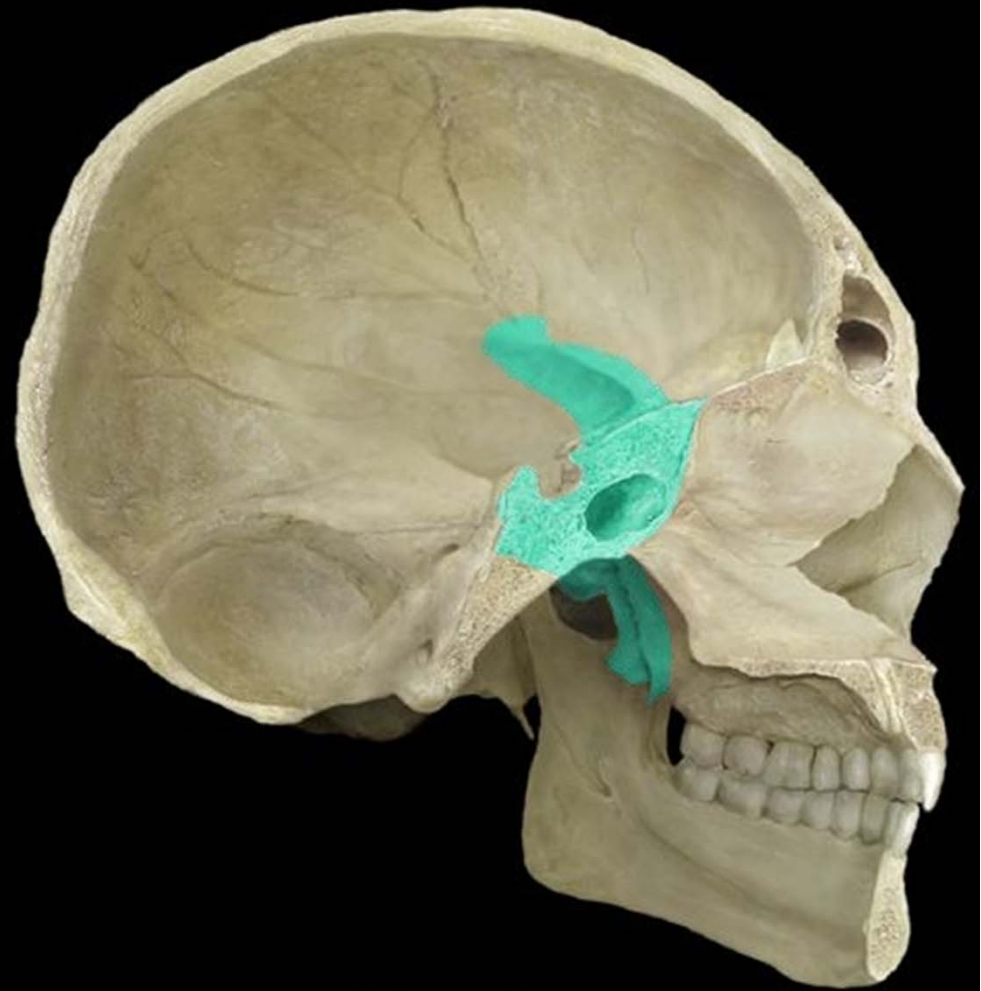

Sphenoid Sinus



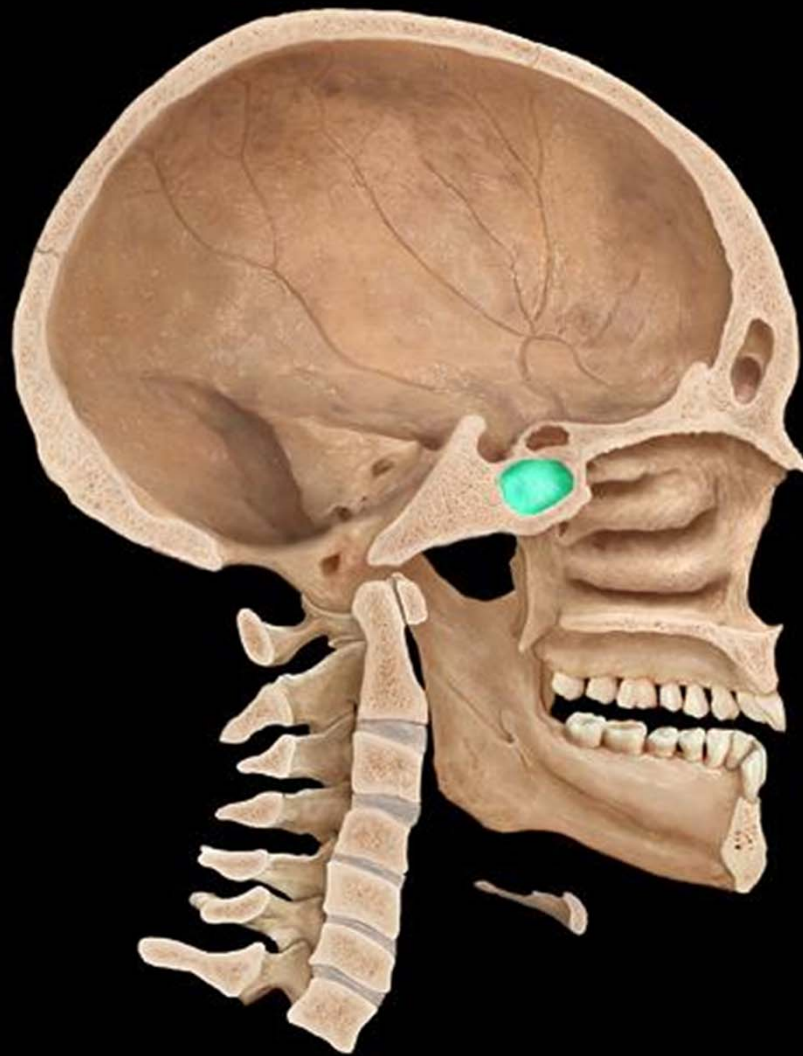

Ethmoid Bone



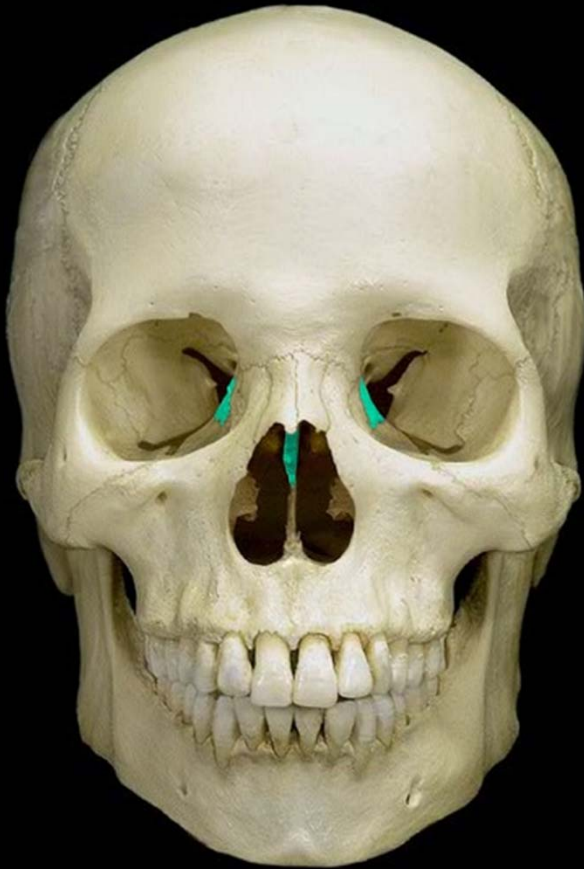

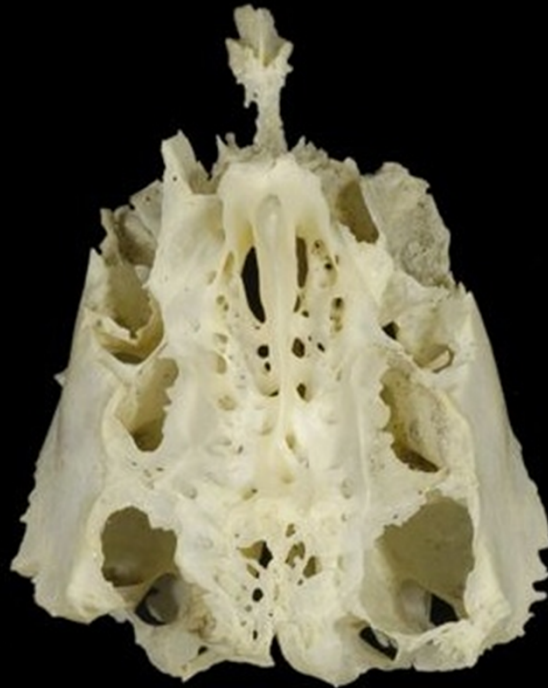

Superior view

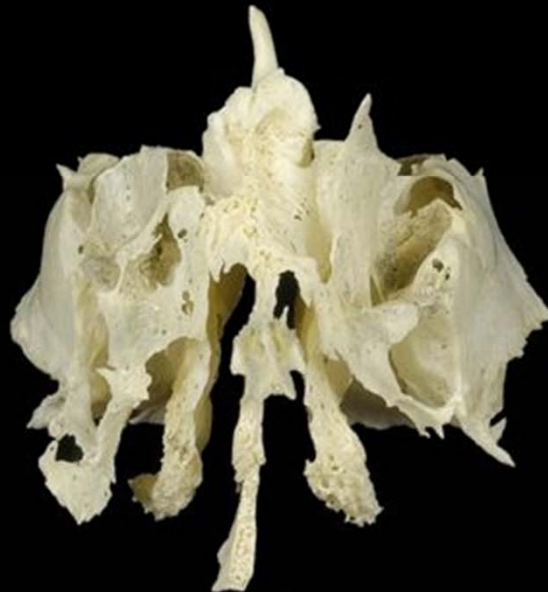

Posterior view



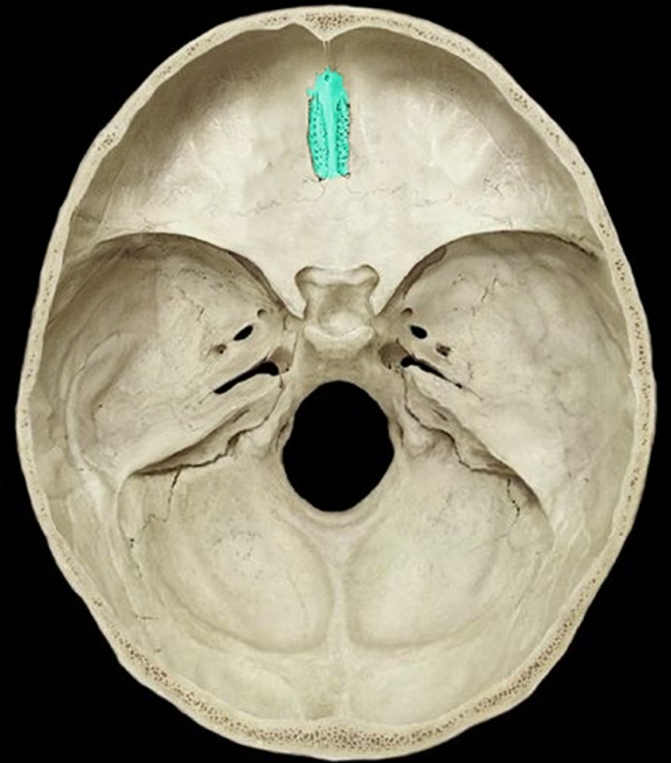

Ethmoid Bone

Crista
galli



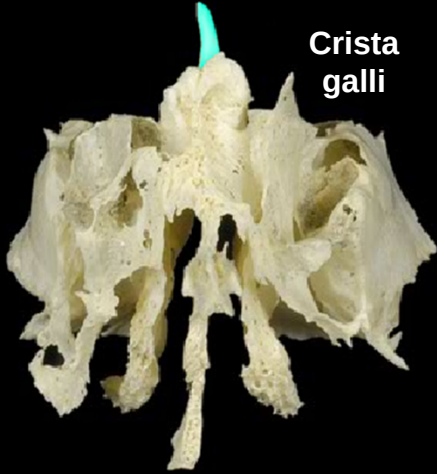

Ethmoid air
cells



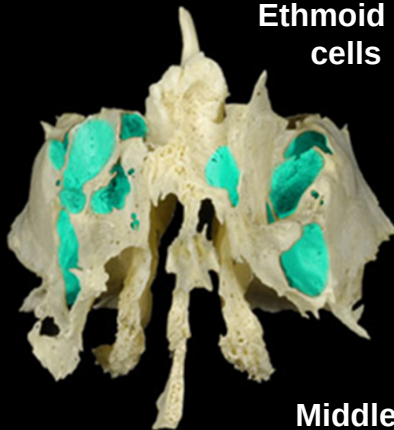

Middle
nasal
concha



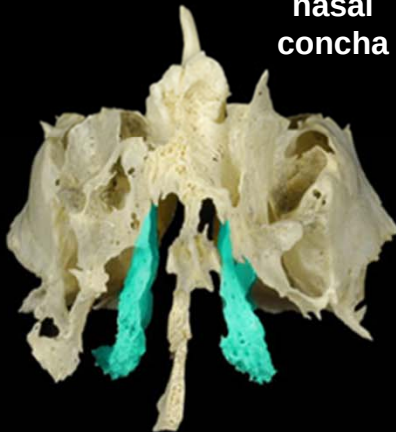

Posterior view



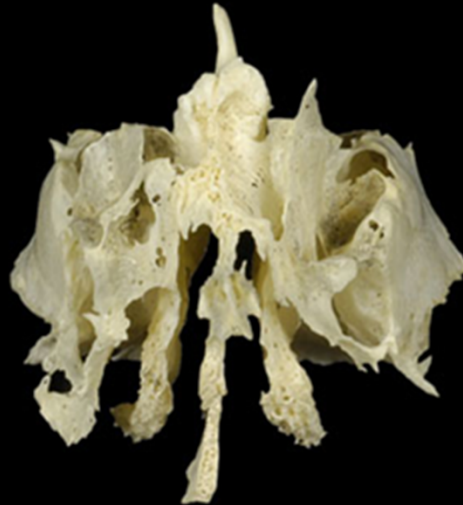

Superior view



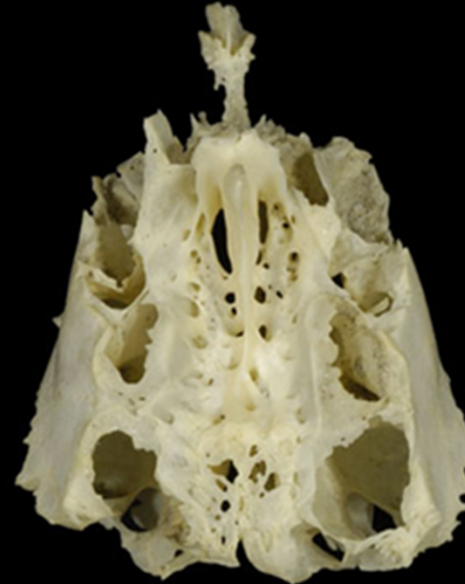

Ethmoid air
cells



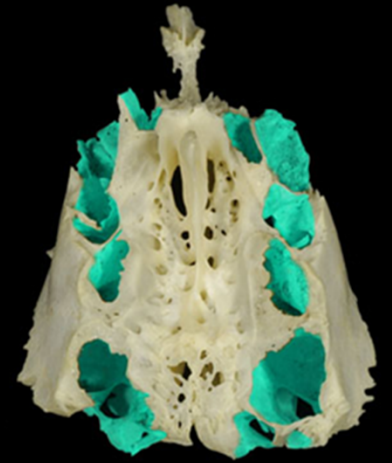

Perpendicular
plate



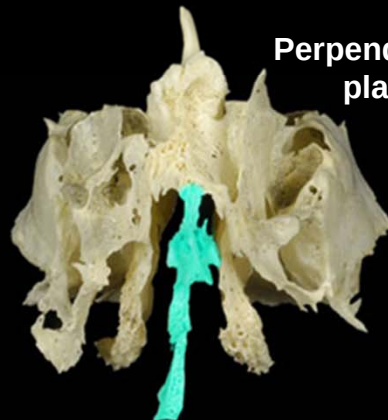

Orbital
plate



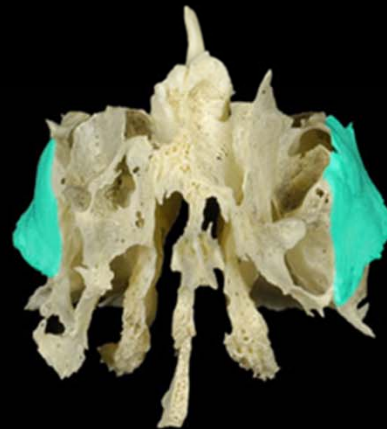

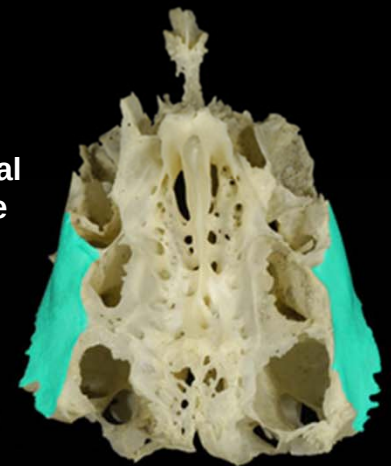

Ethmoid Air Cells



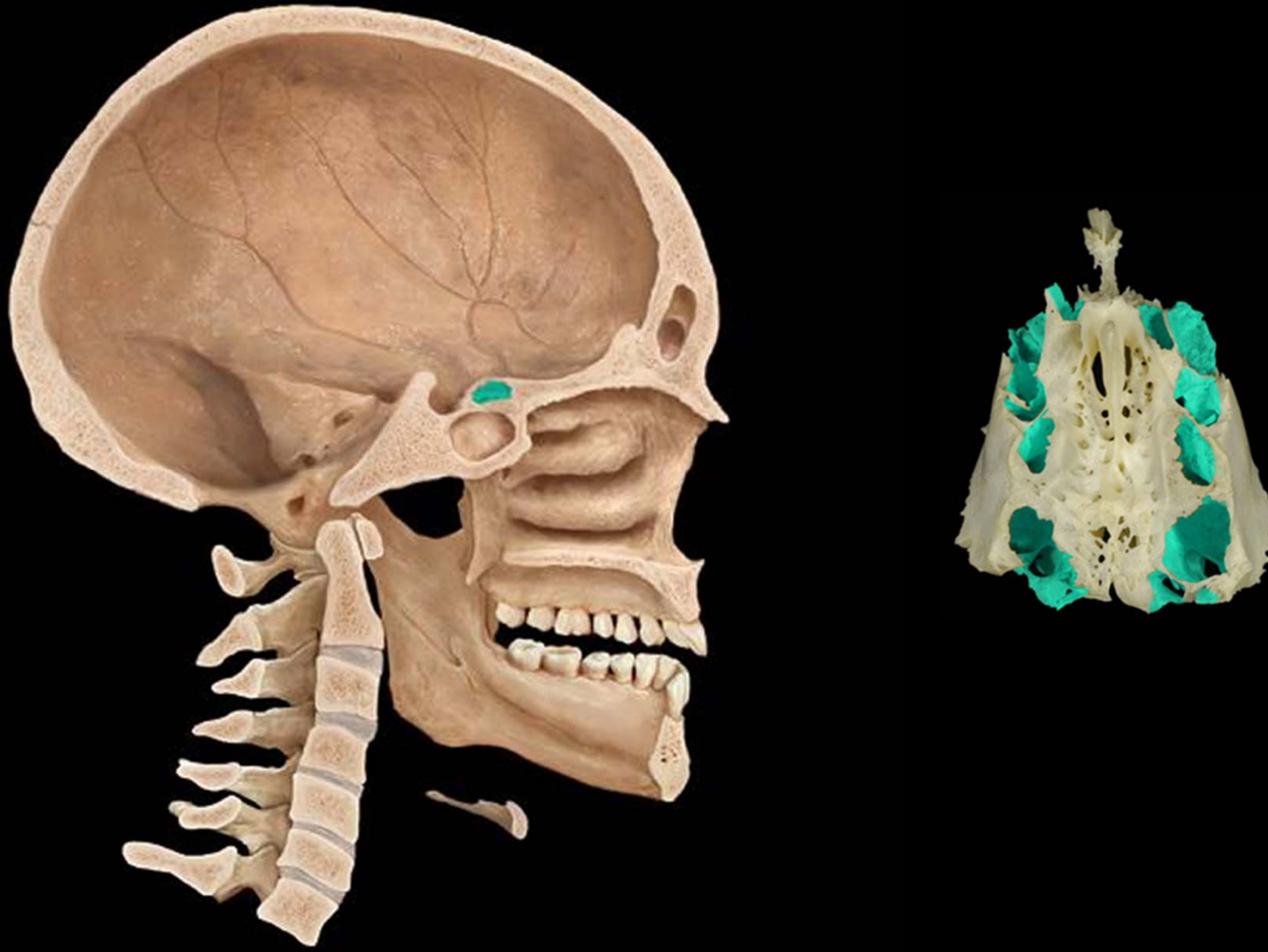

Ethmoid Bone

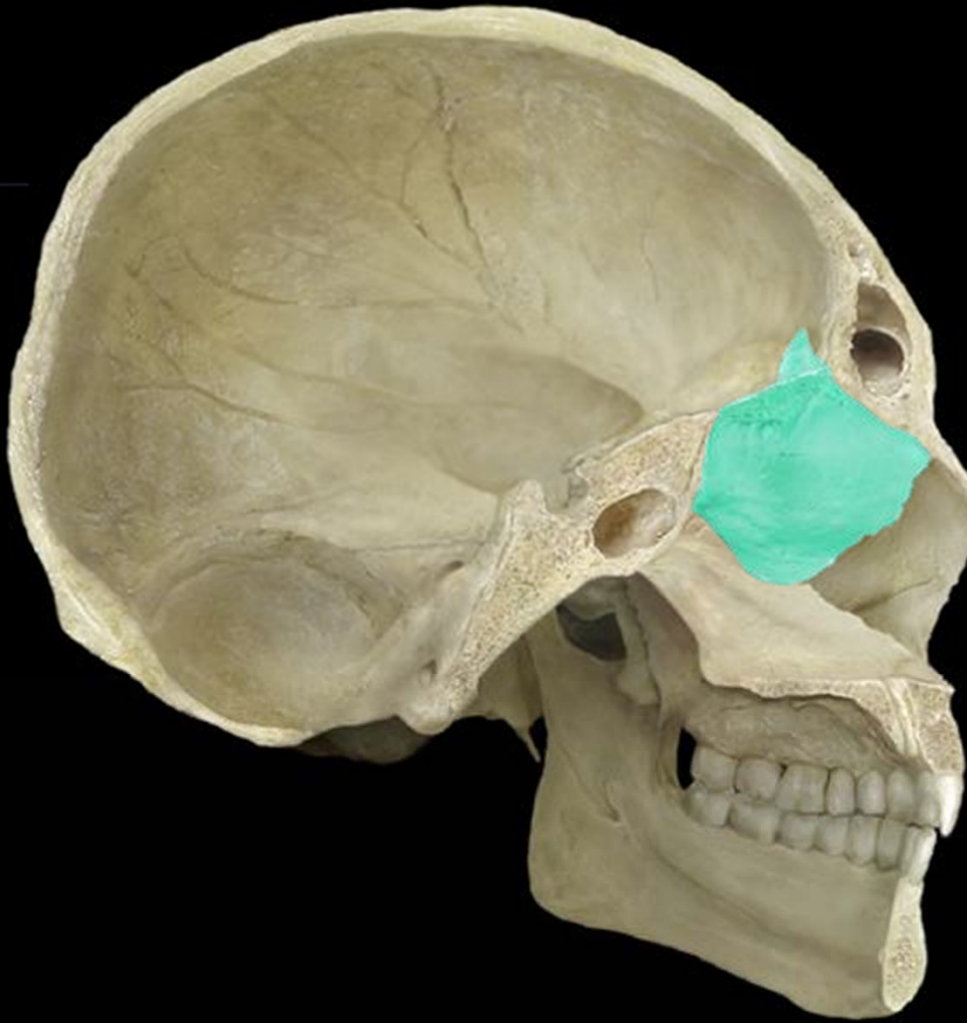

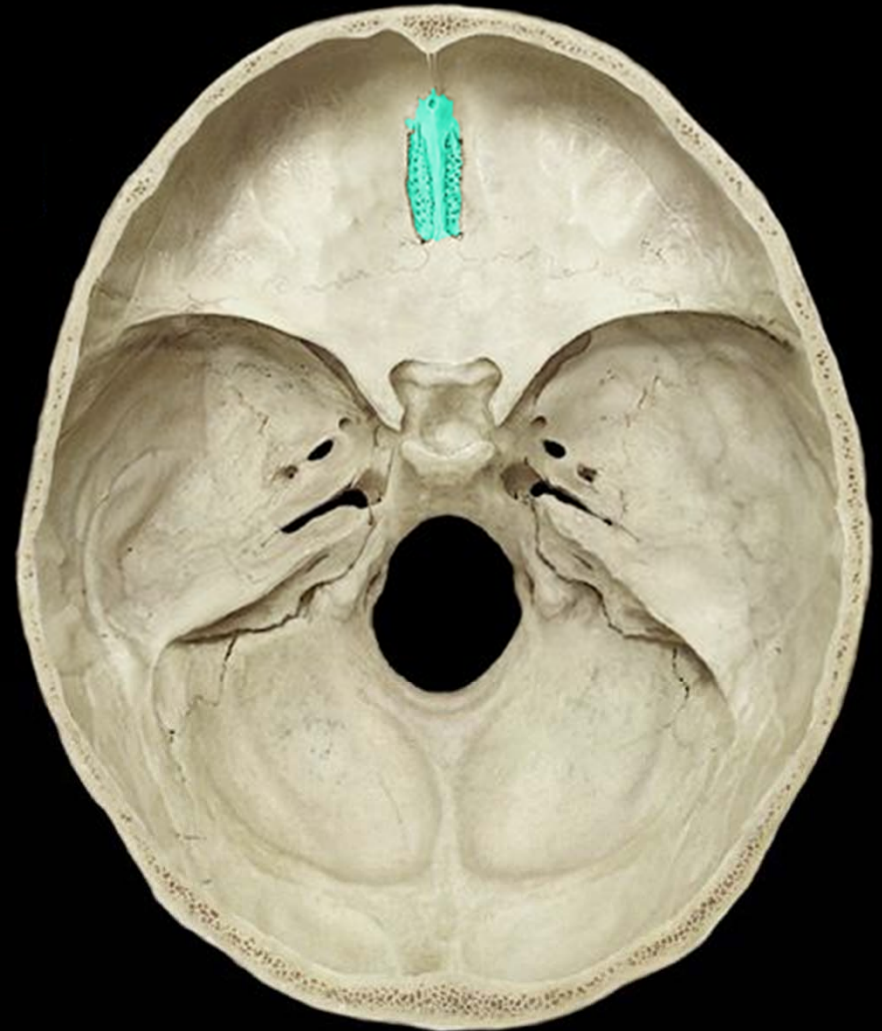

Crista galli

Perpendicular plate

Cribriform plate

Crista Galli of Ethmoid



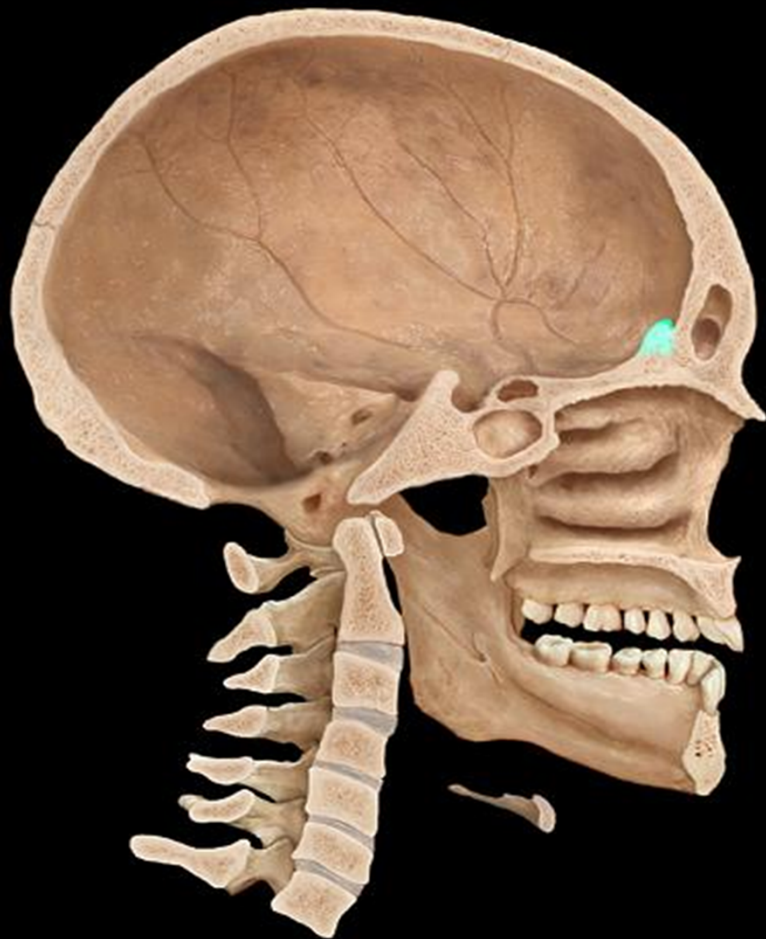

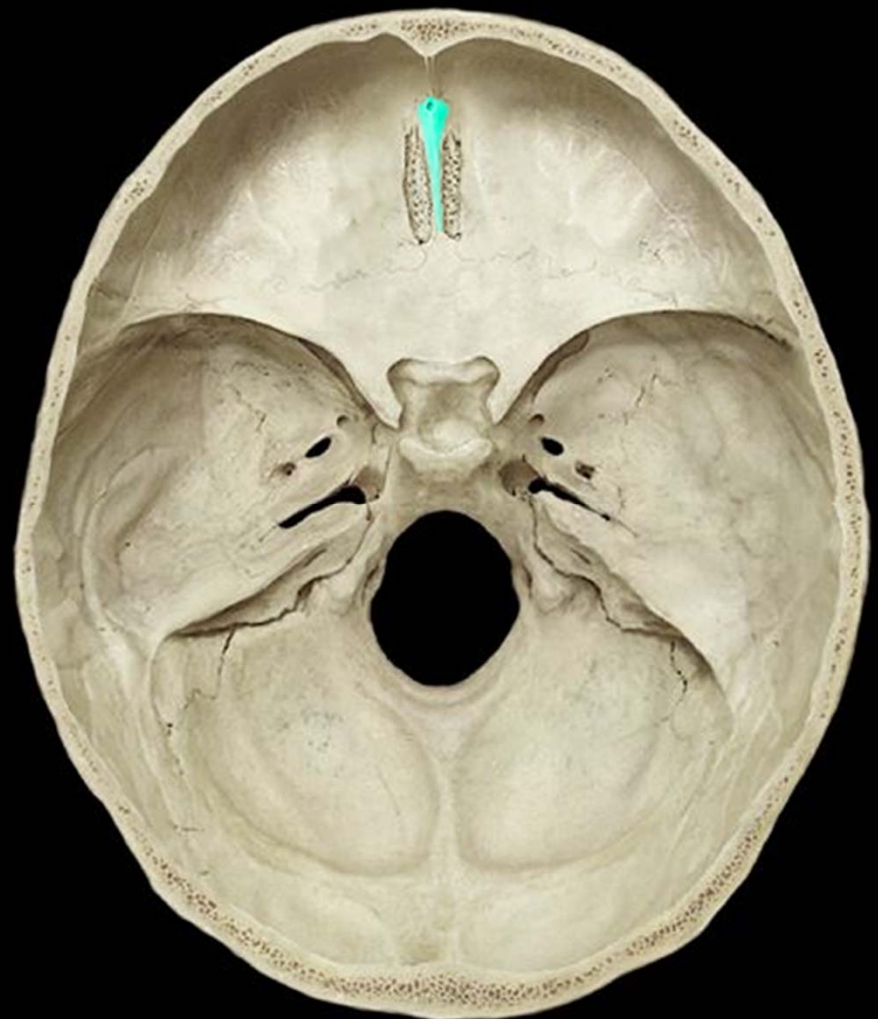

Maxillae (2)



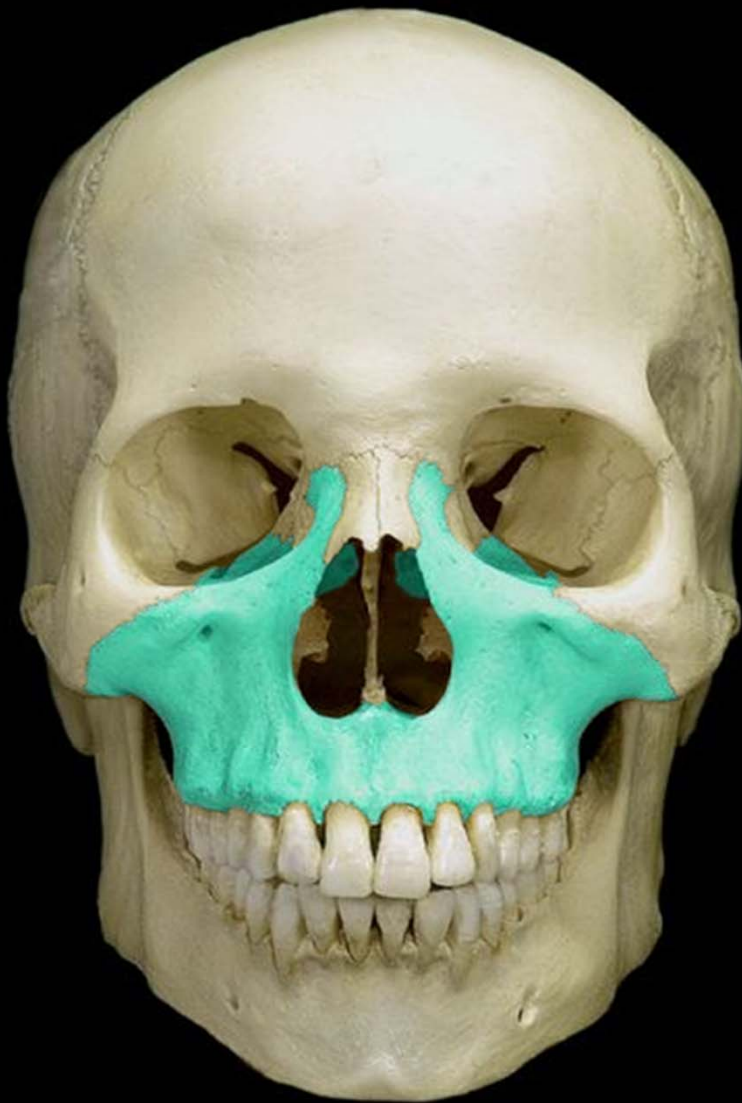

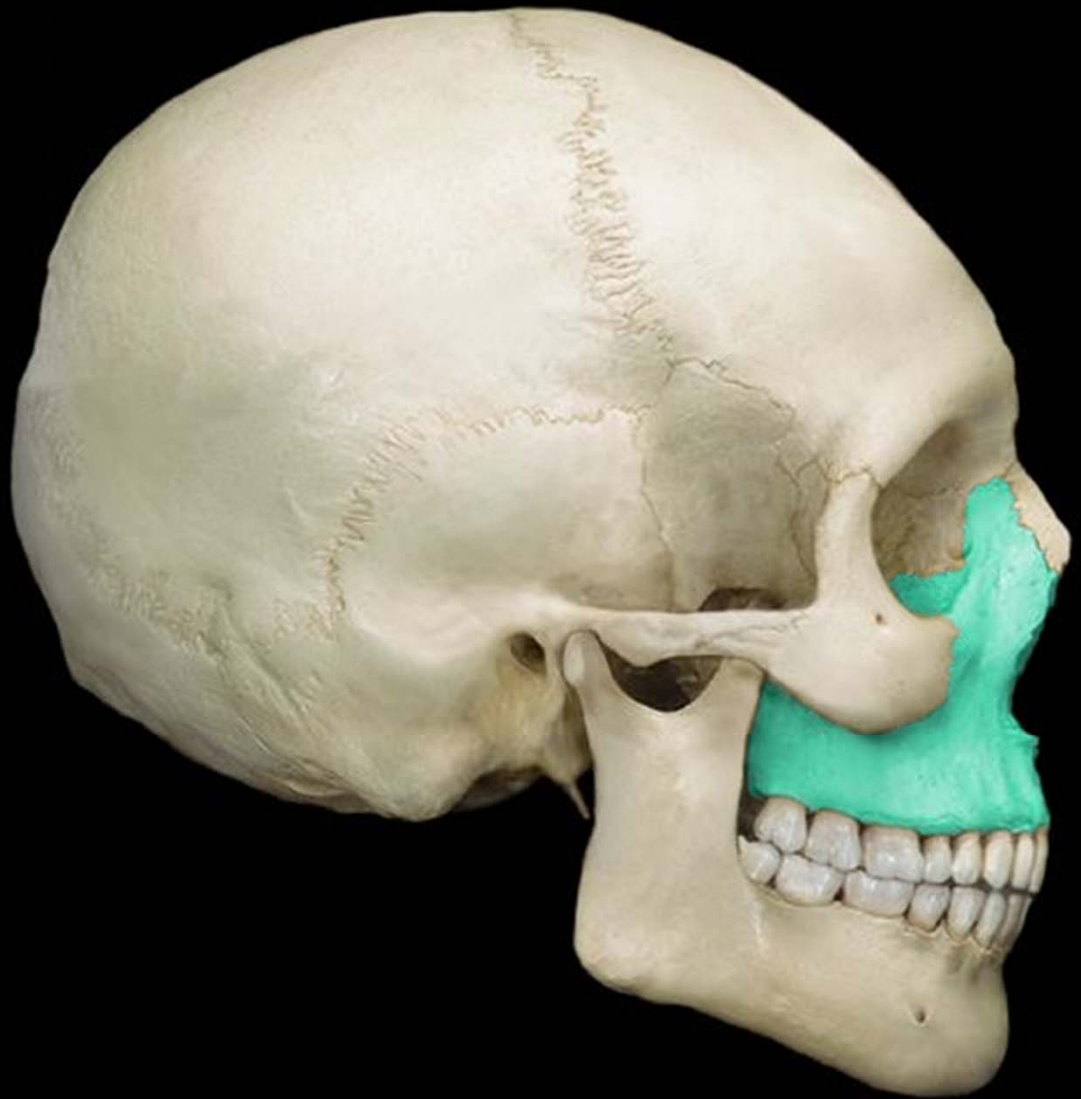

Maxillae (2)



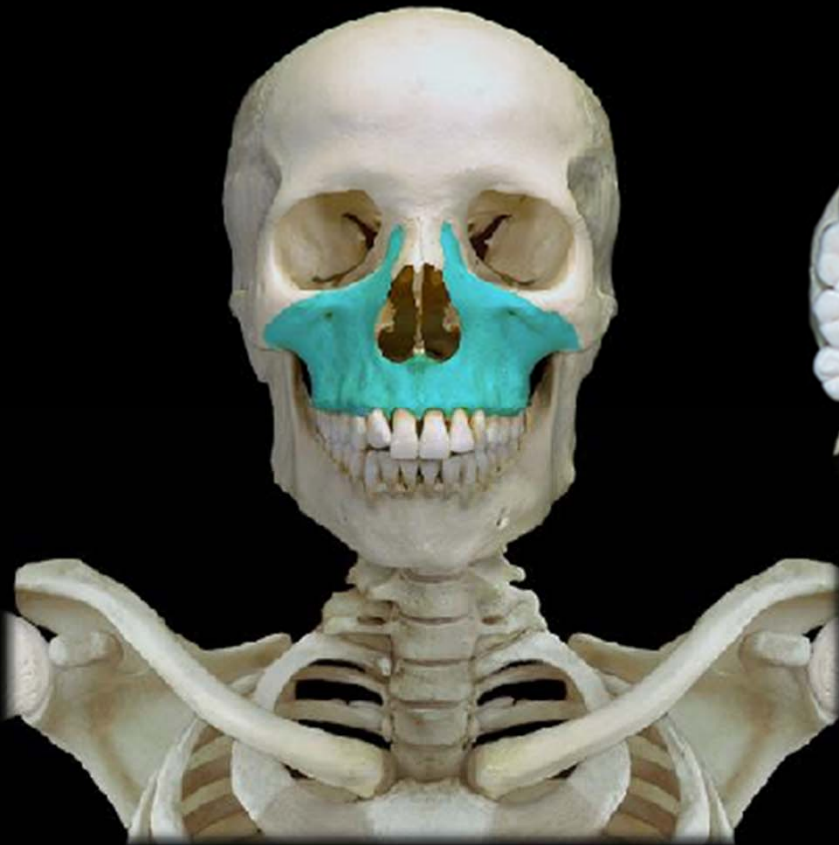

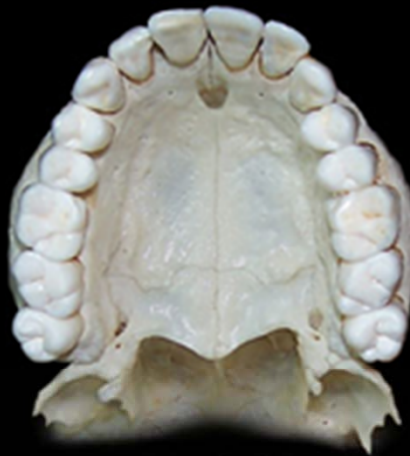

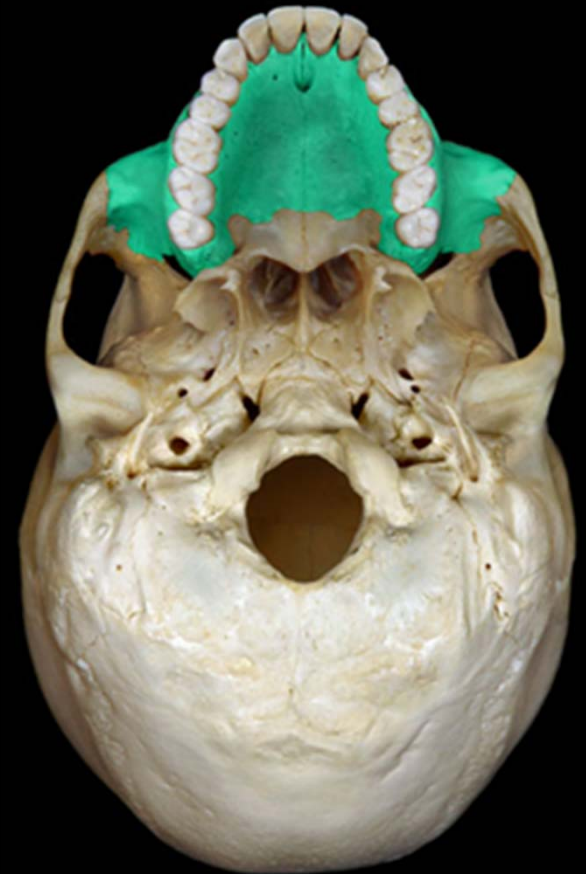

Palatine Bones (2)



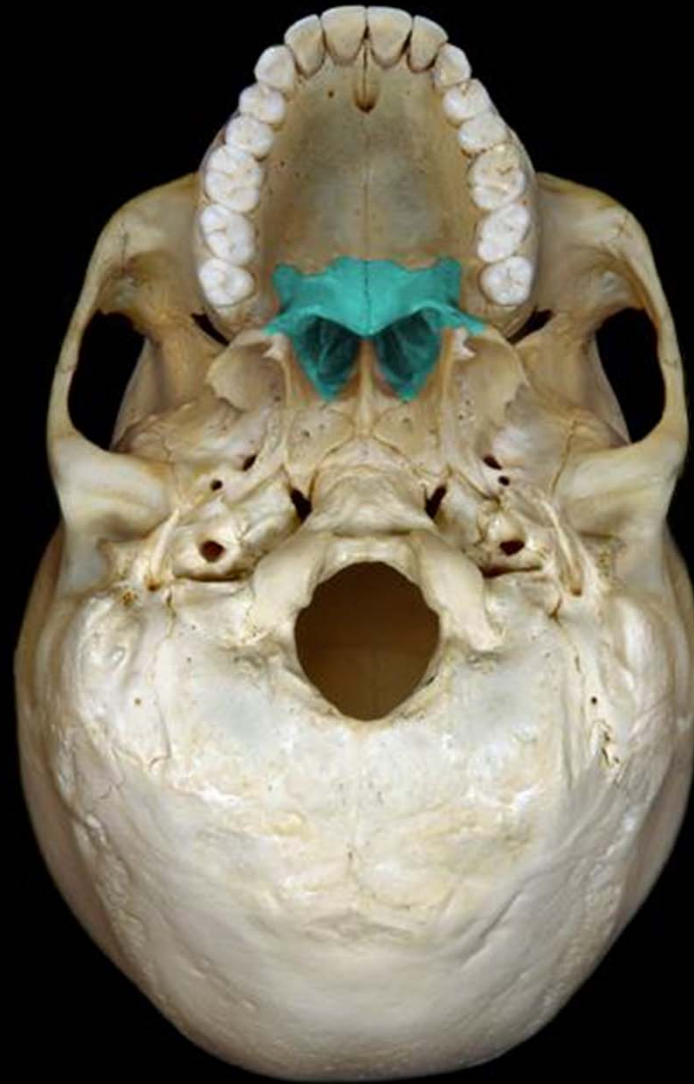

Zygomatic Bones



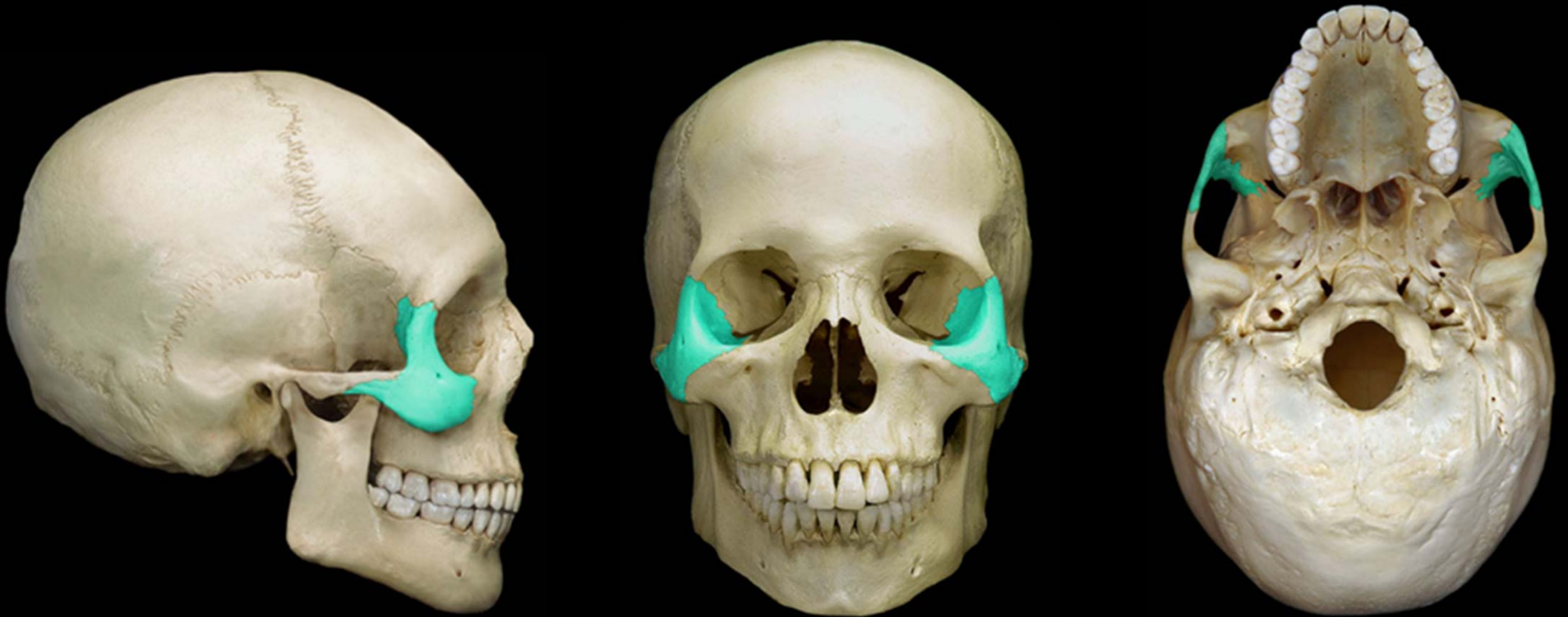

Lacrimal Bones (2)



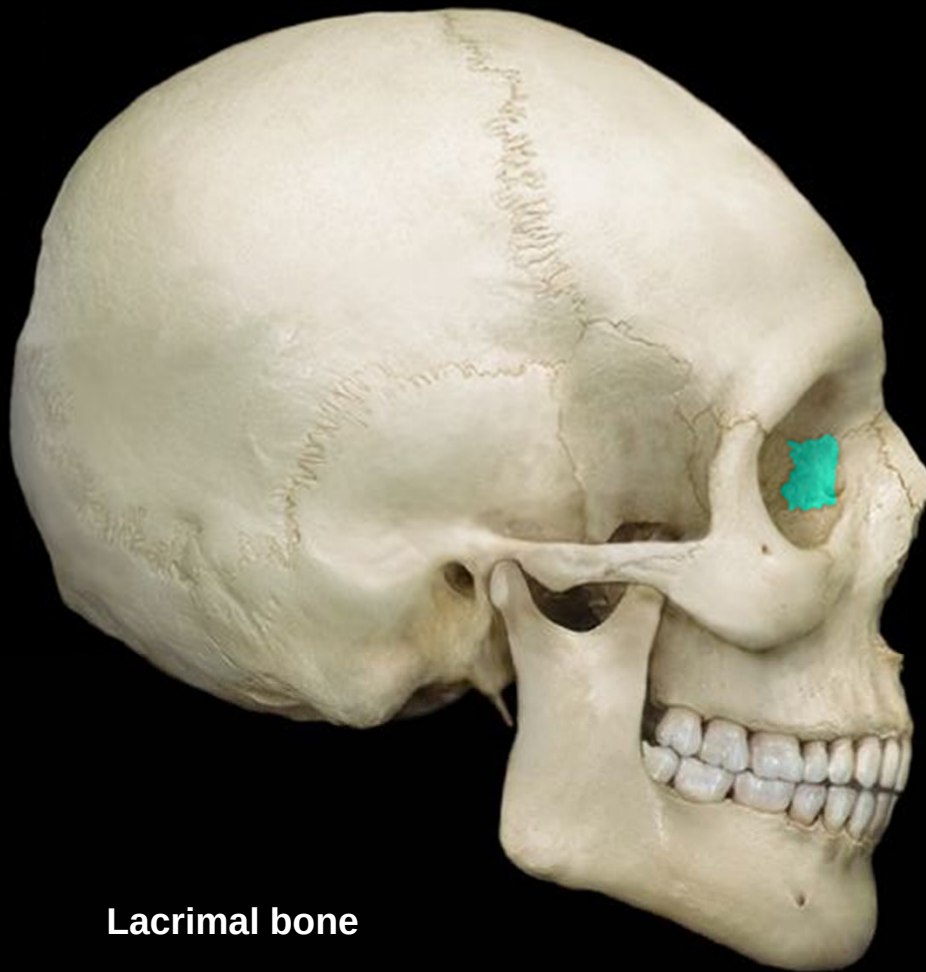

Lacrimal bone



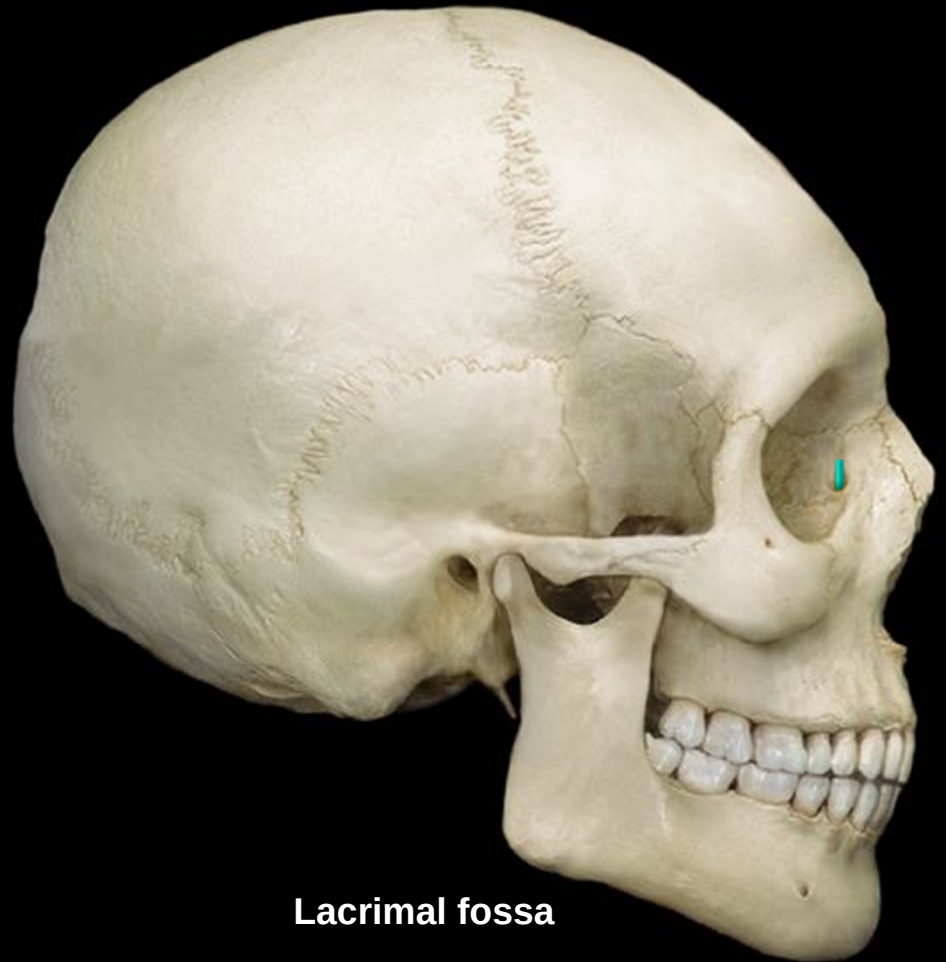

Lacrimal fossa

Nasal Bones (2)

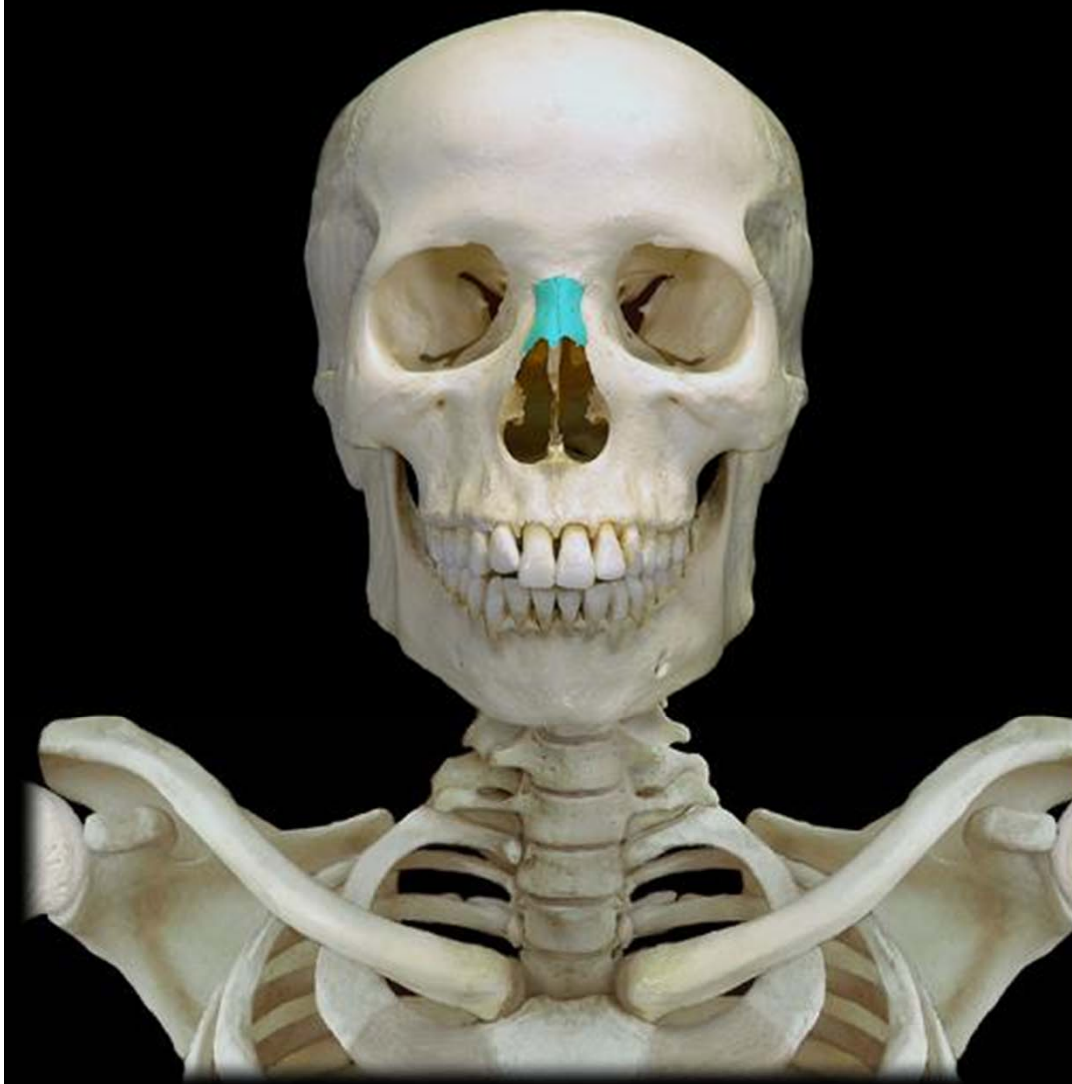

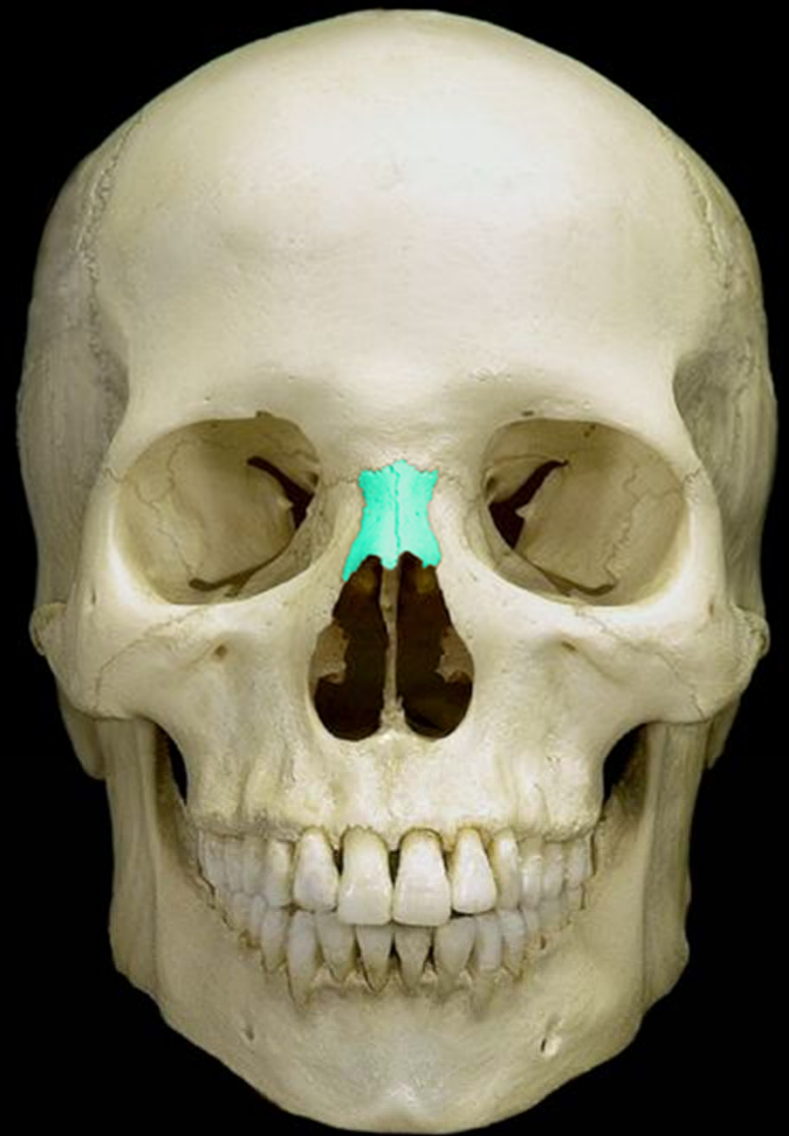

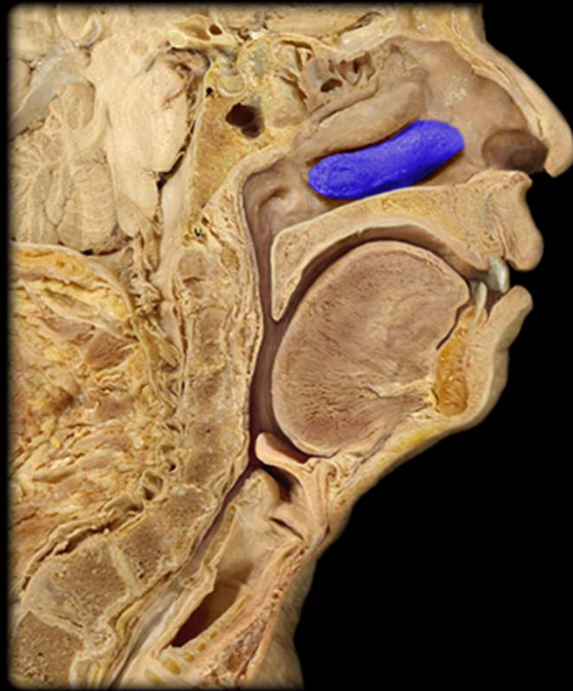

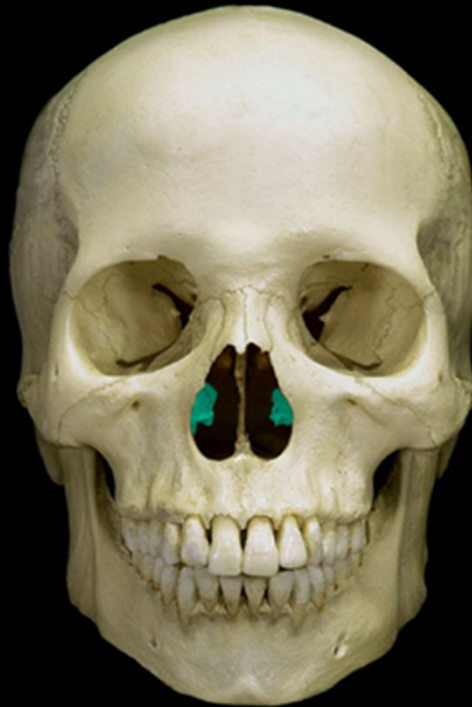

Inferior Nasal
Concha



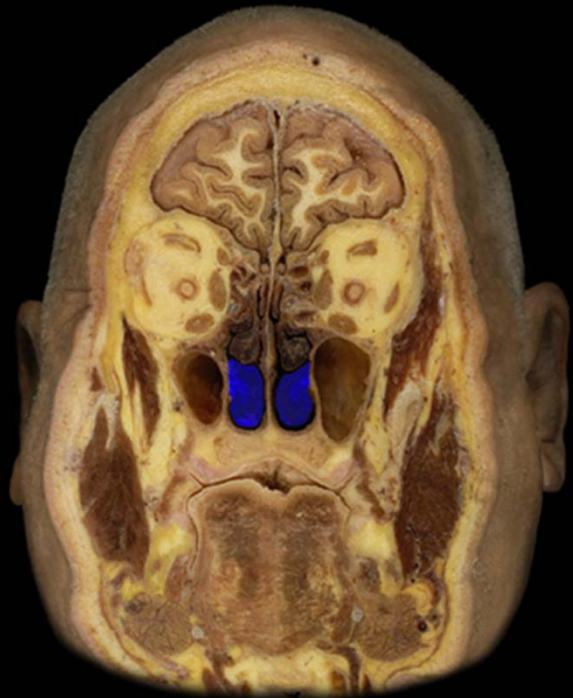

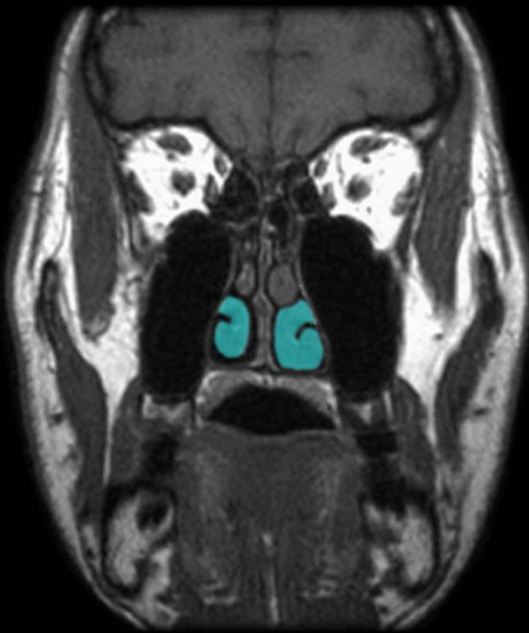

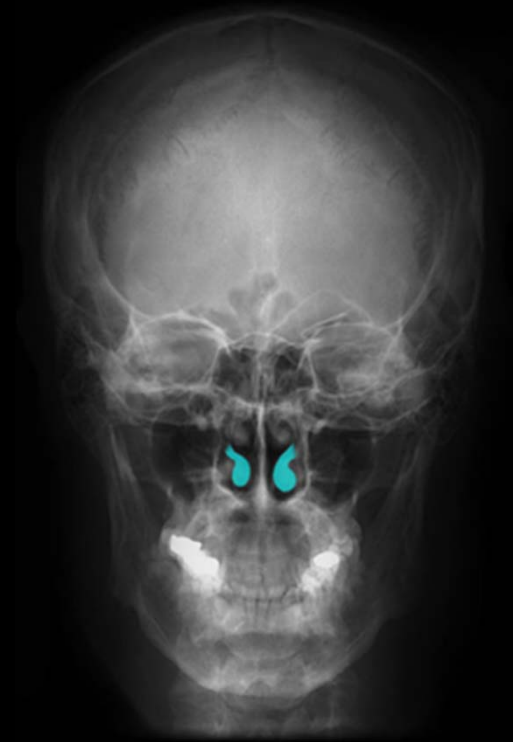

Vomer



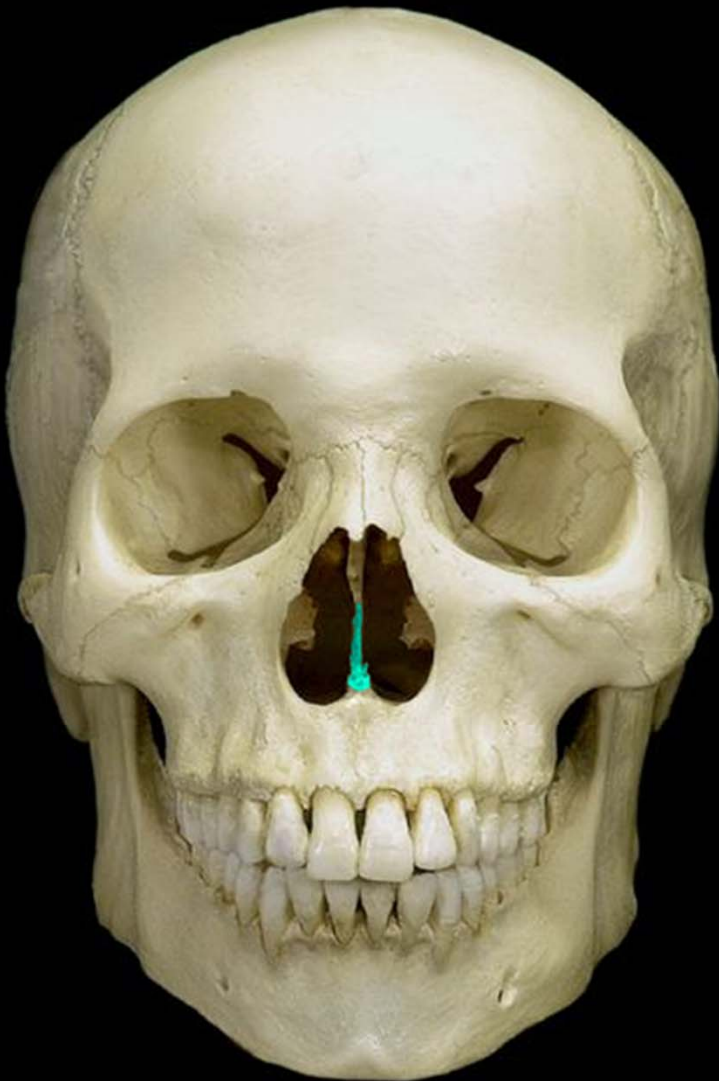

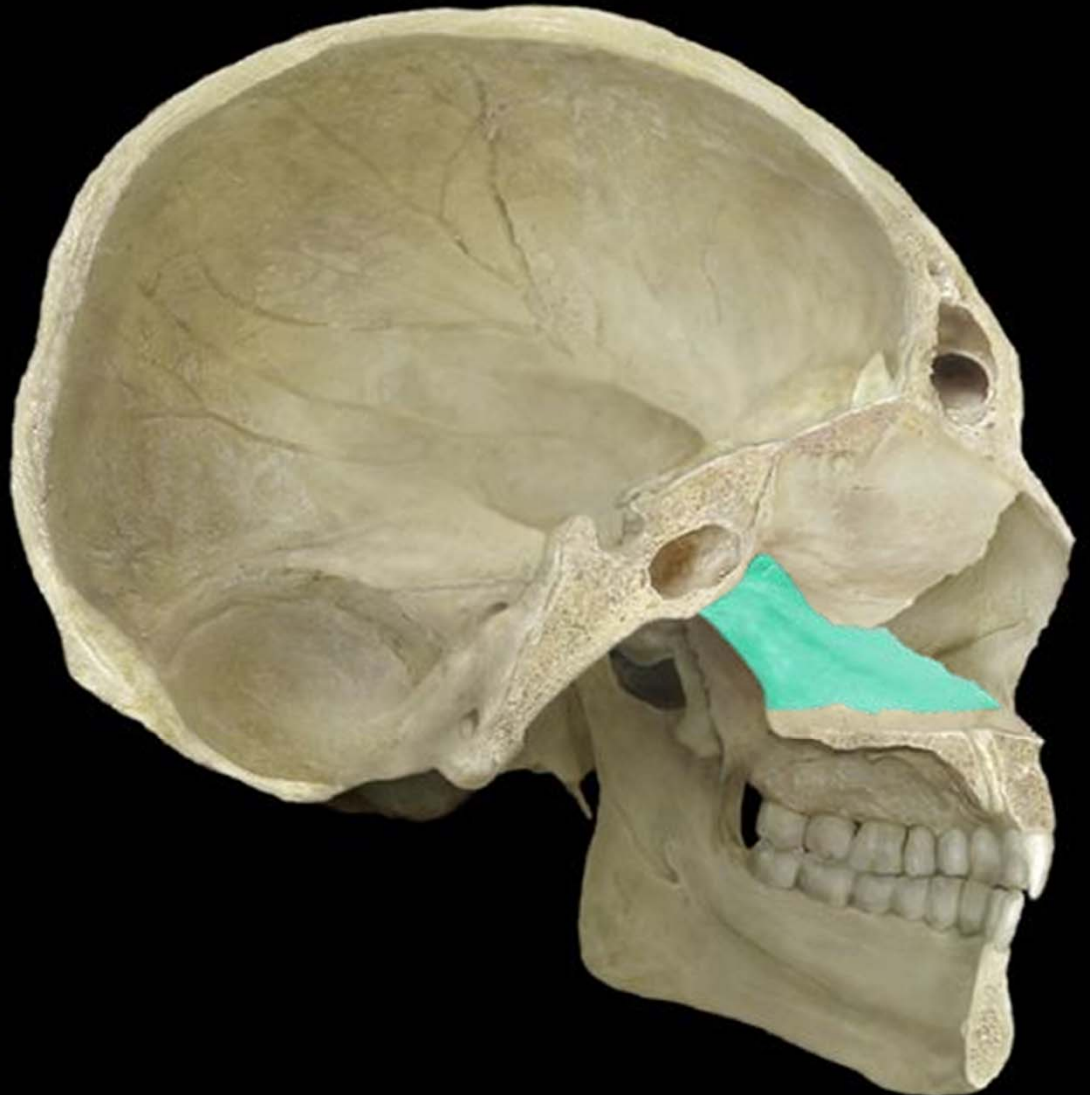

Mandible



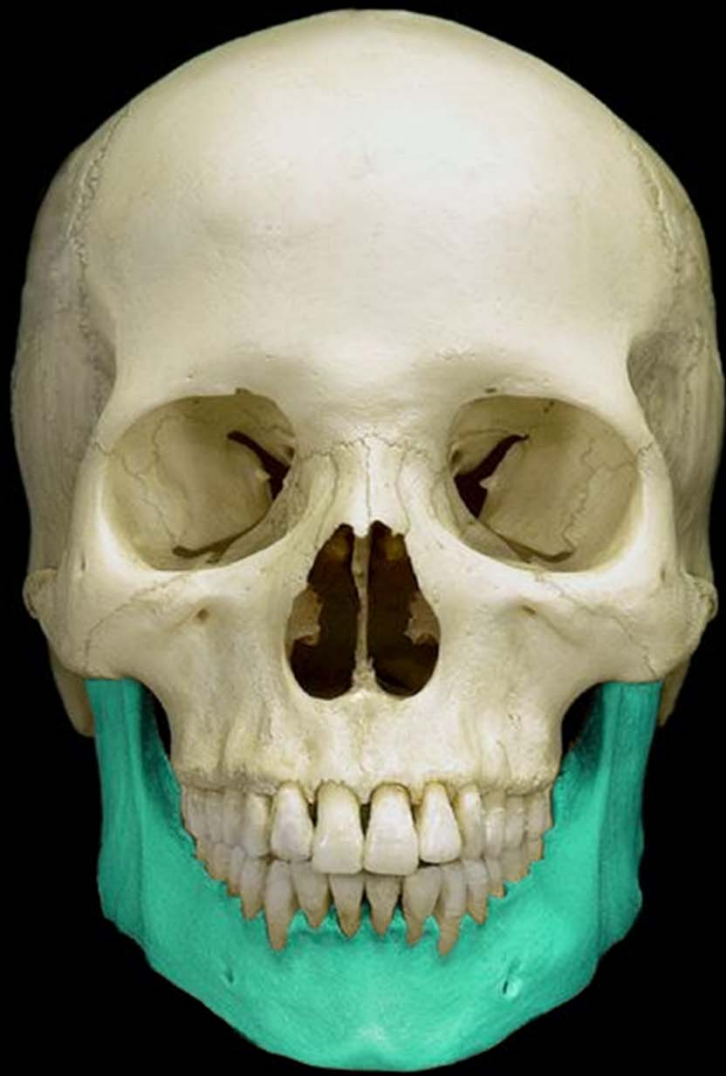

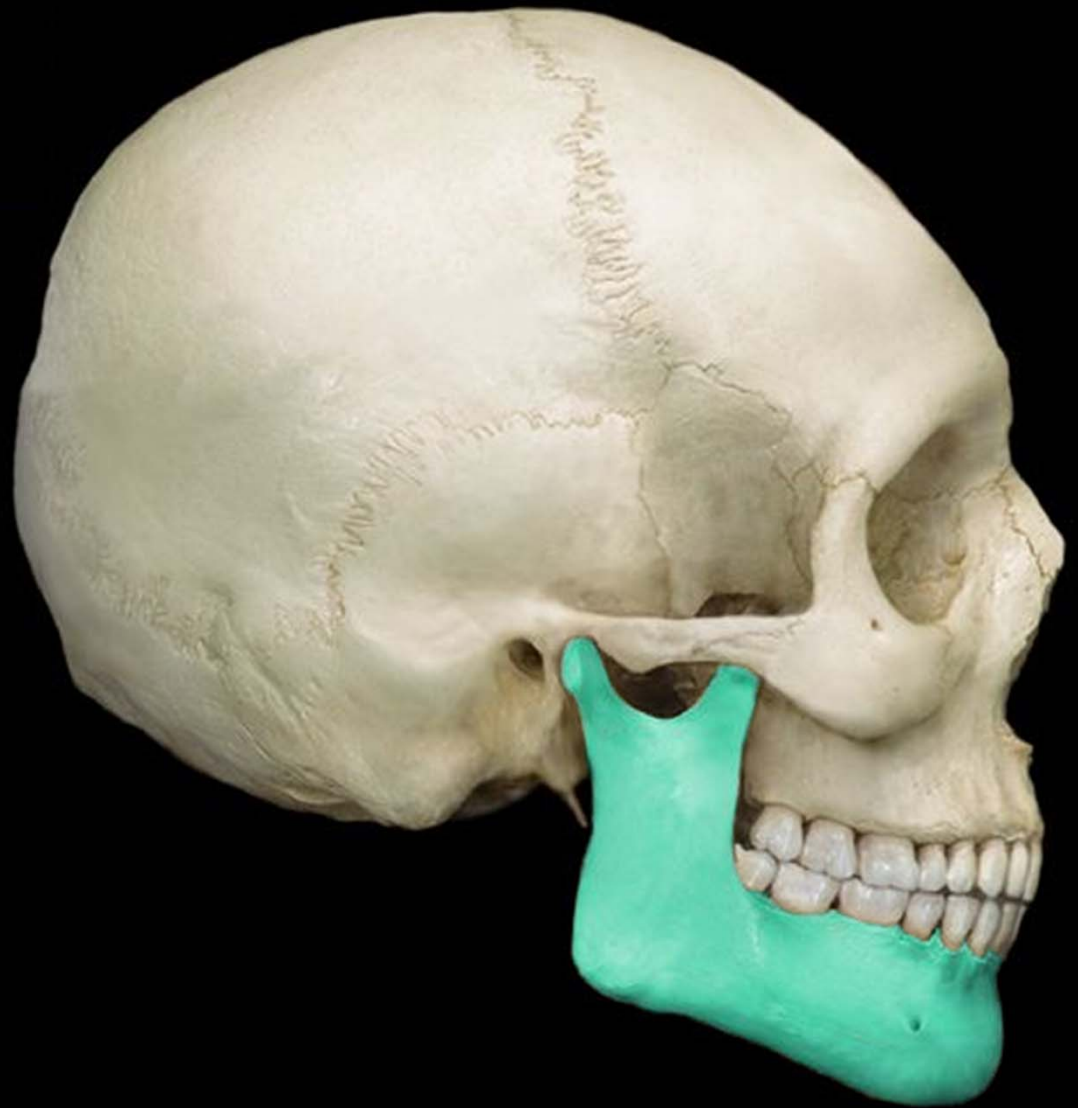

Mandible



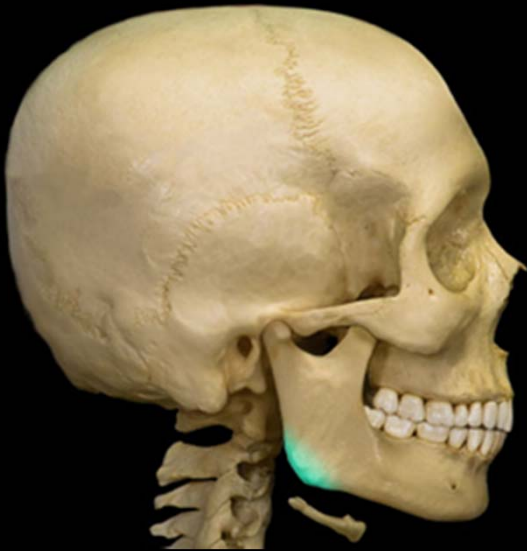

Angle



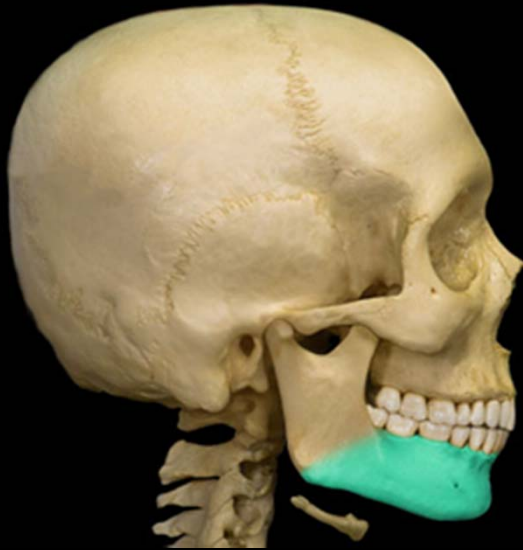

Body



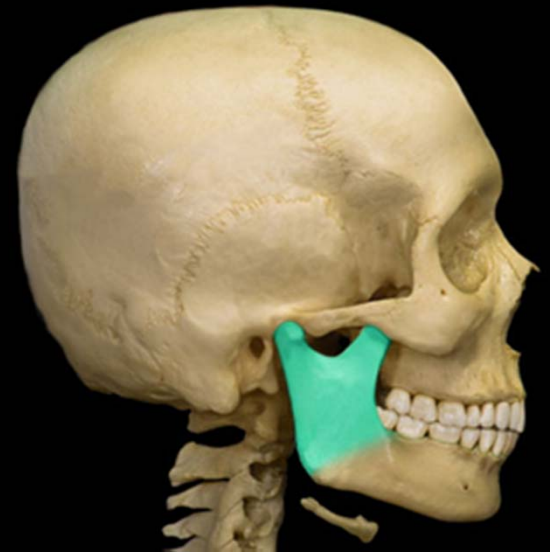

Ramus



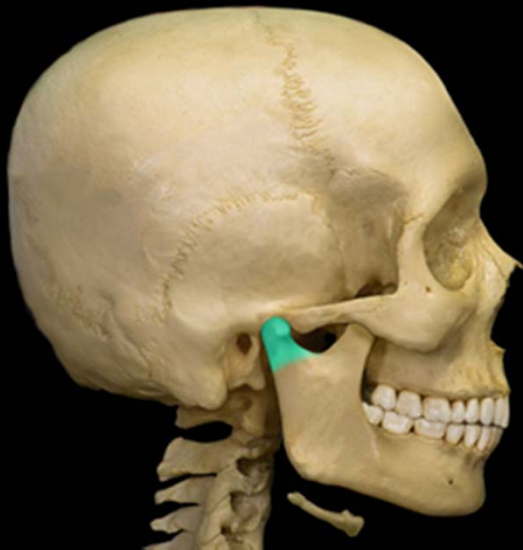

Condylar process



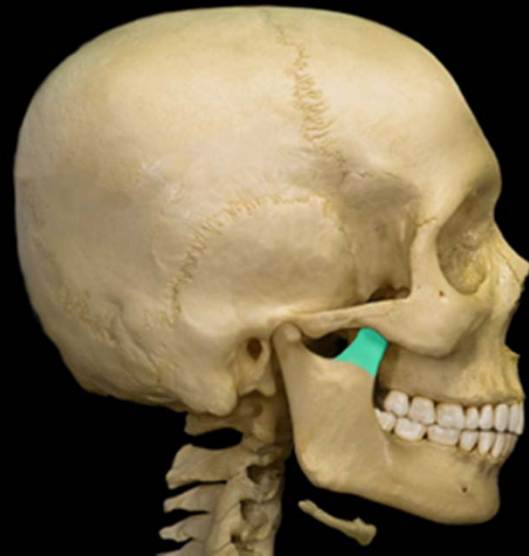

Coronoid process

Hyoid Bone



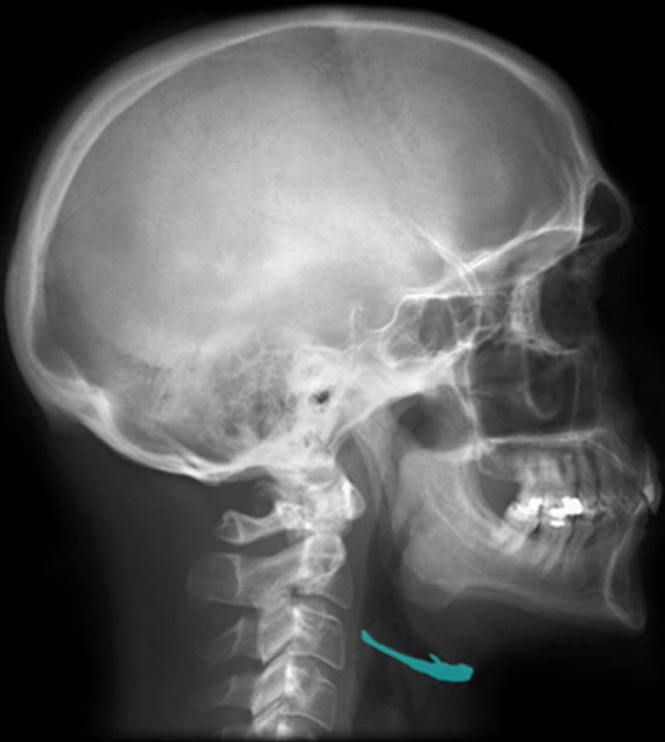

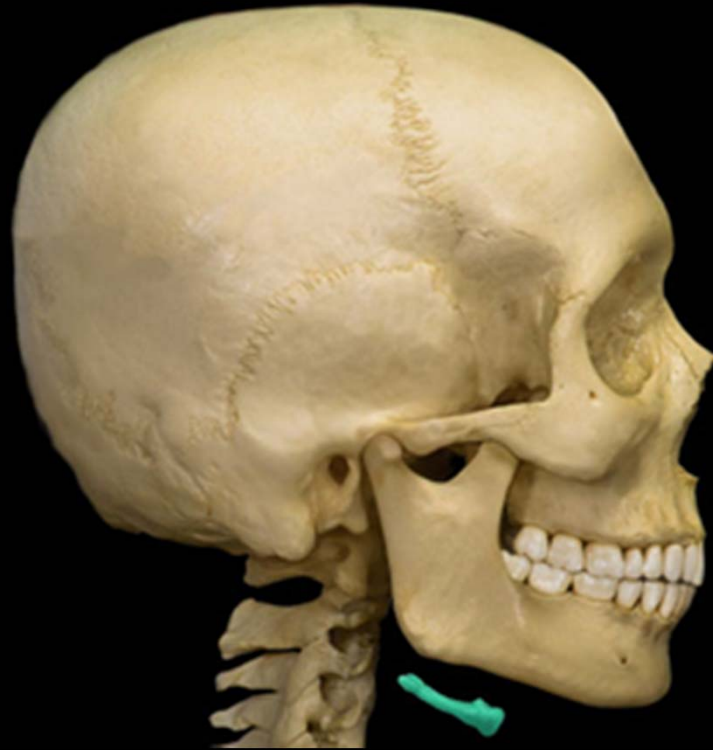

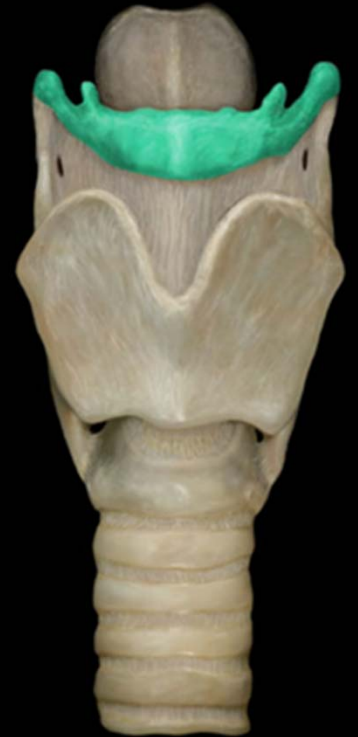

Vertebral Column 26/33



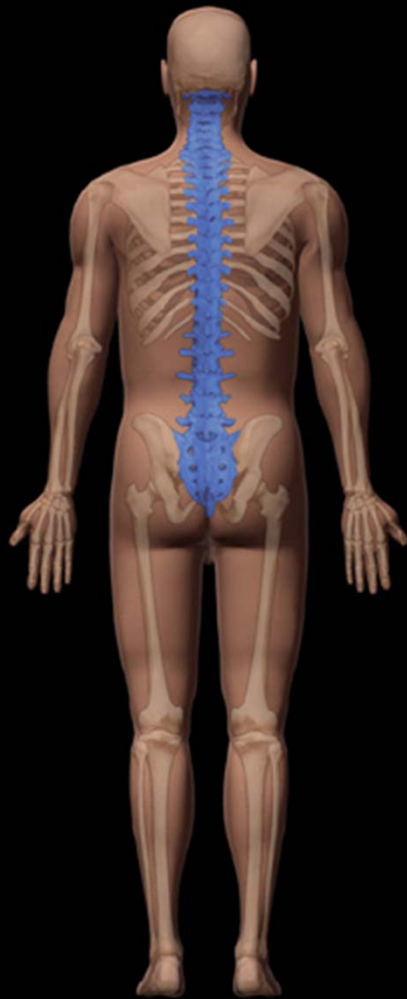

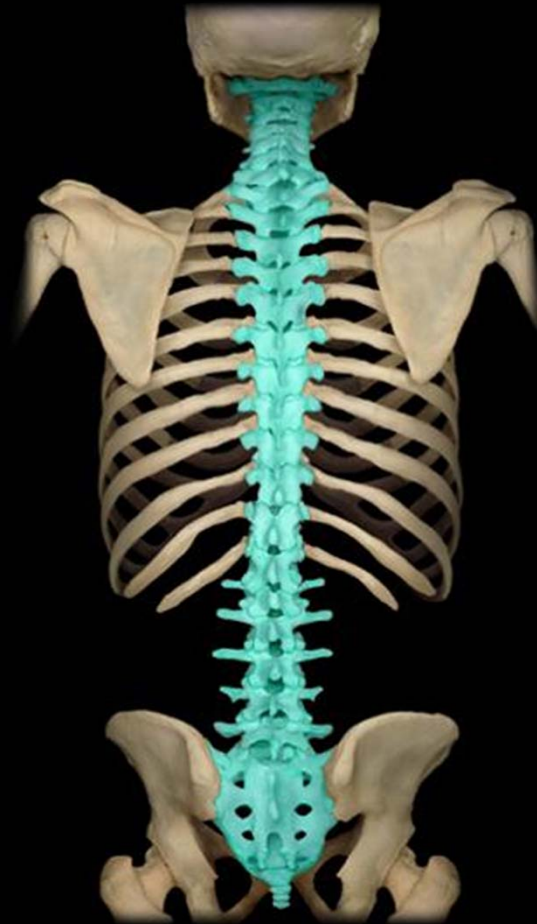

Typical Vertebra





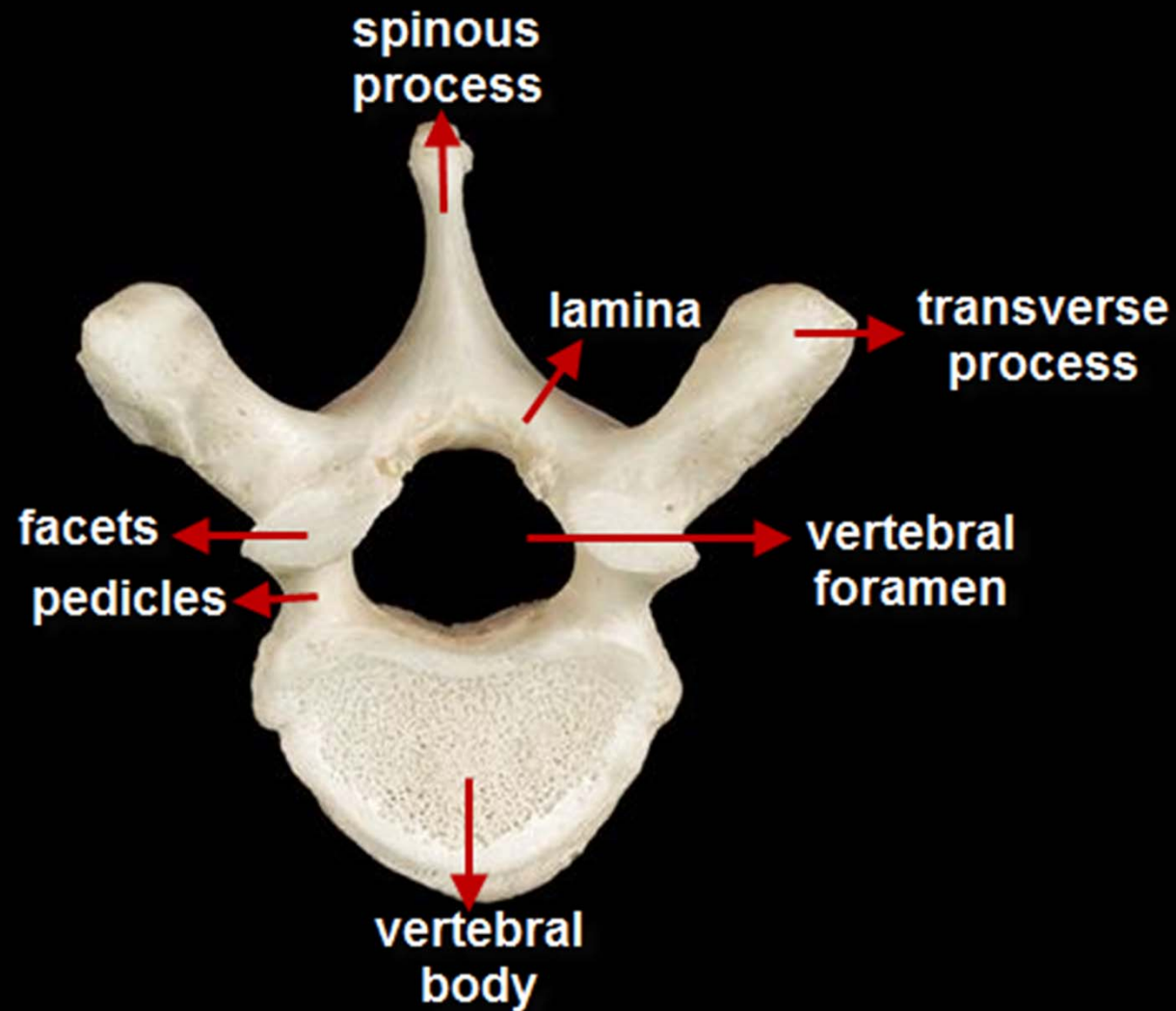

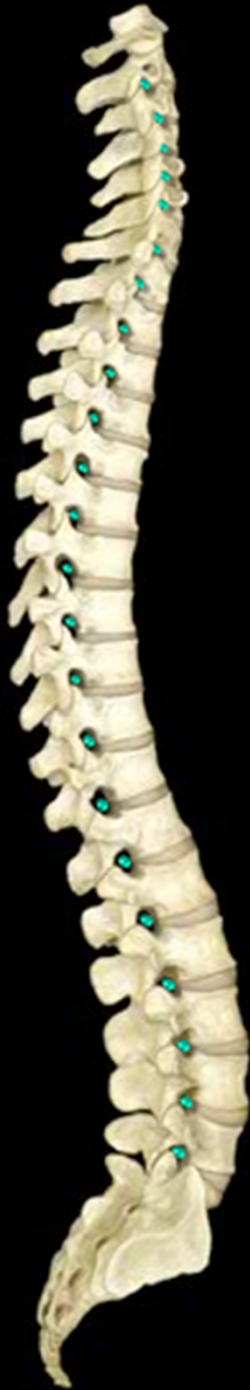

Intervertebral Foramina

Intervertebral Discs



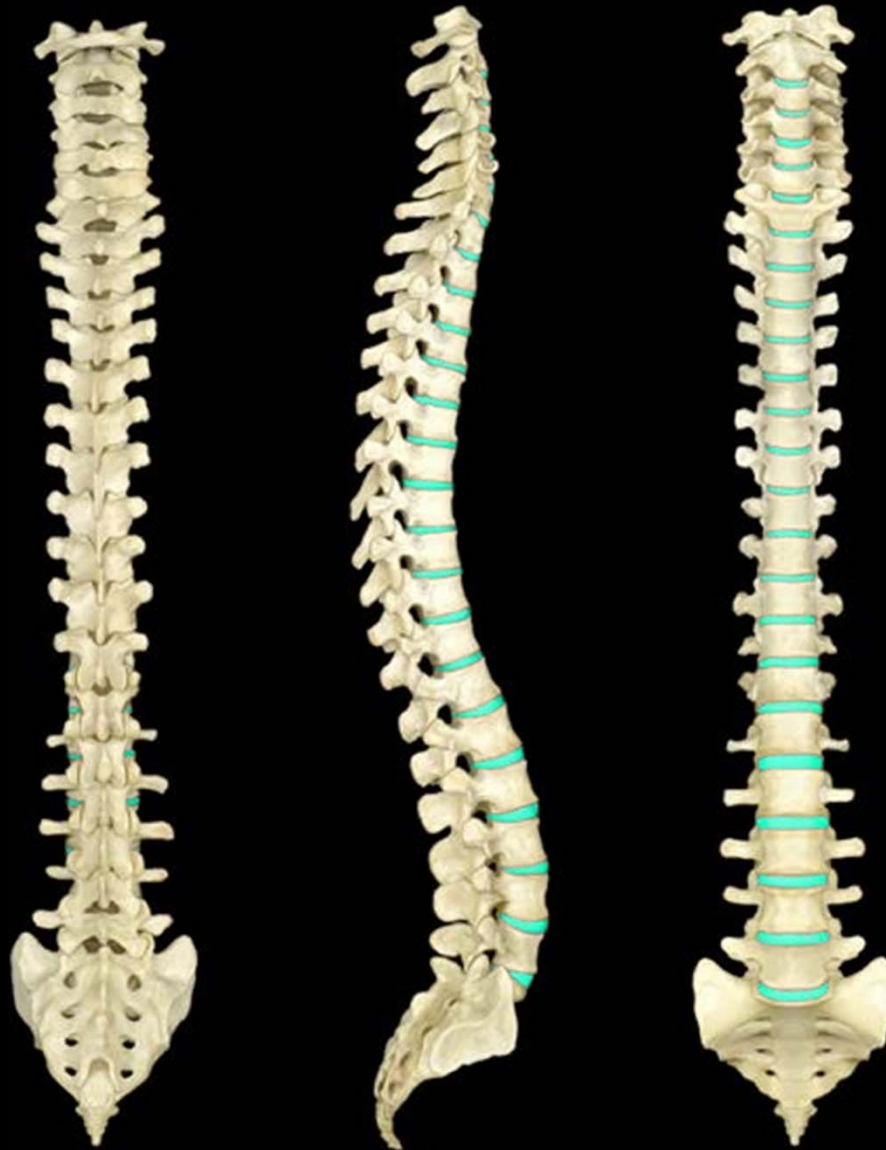

Atlas



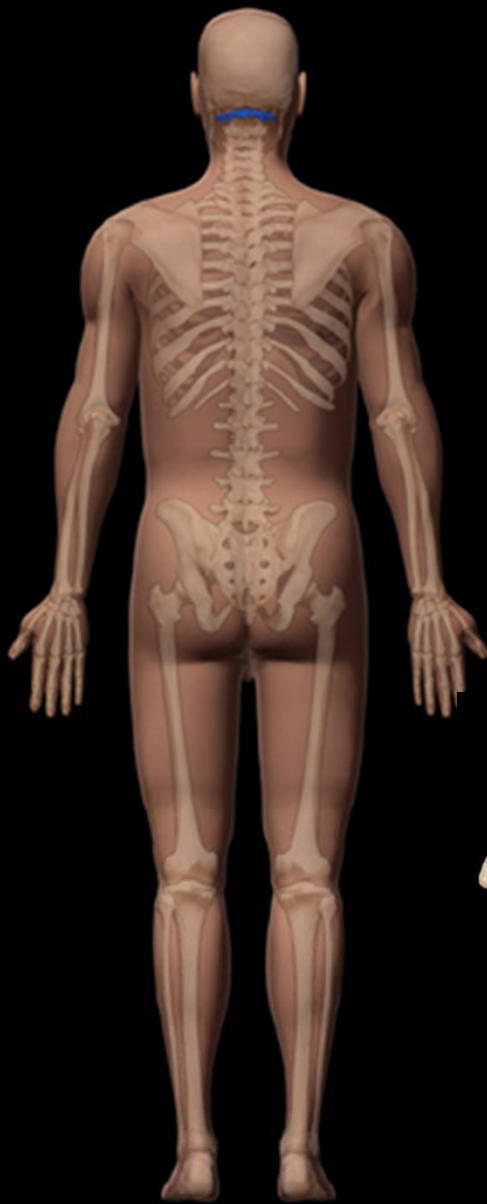

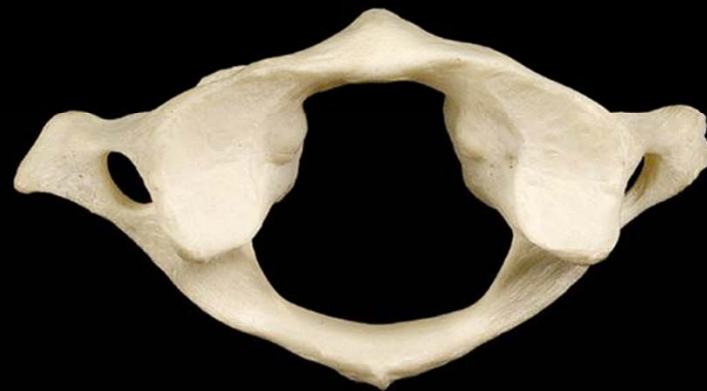

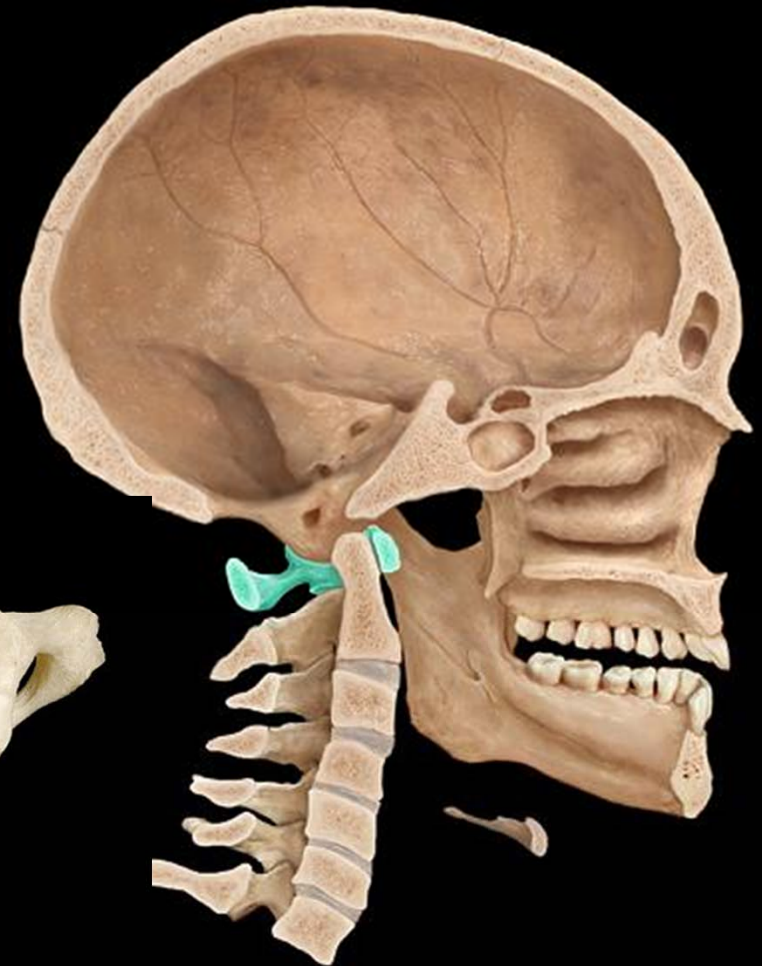

Axis



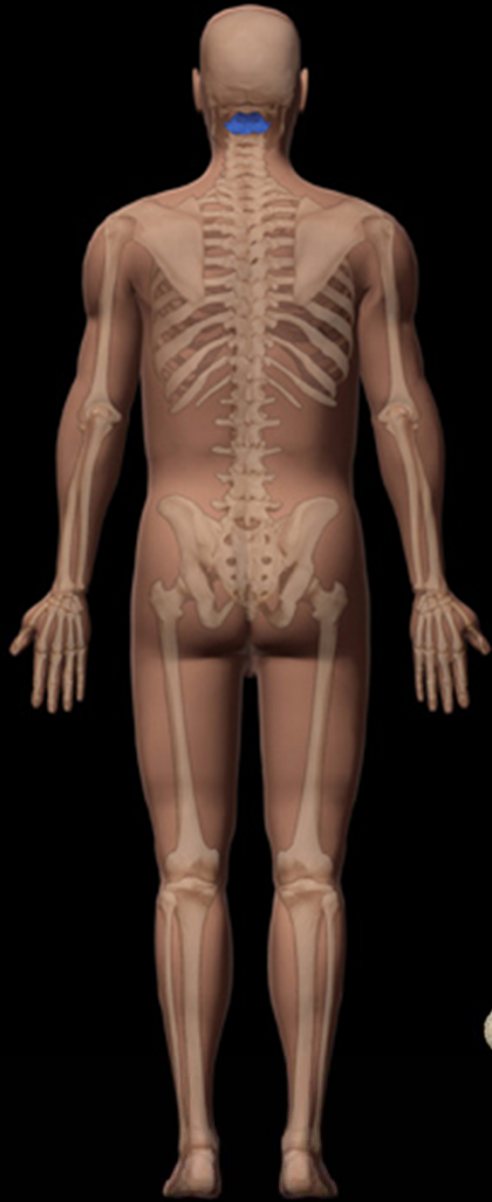

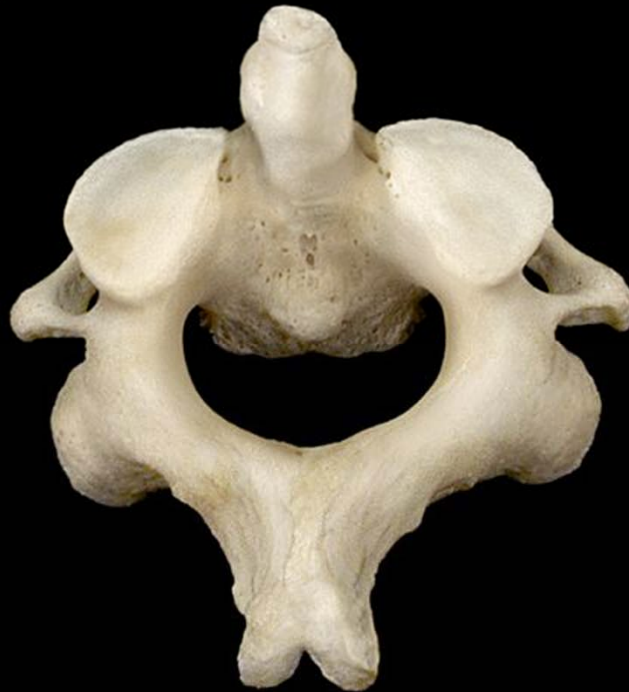

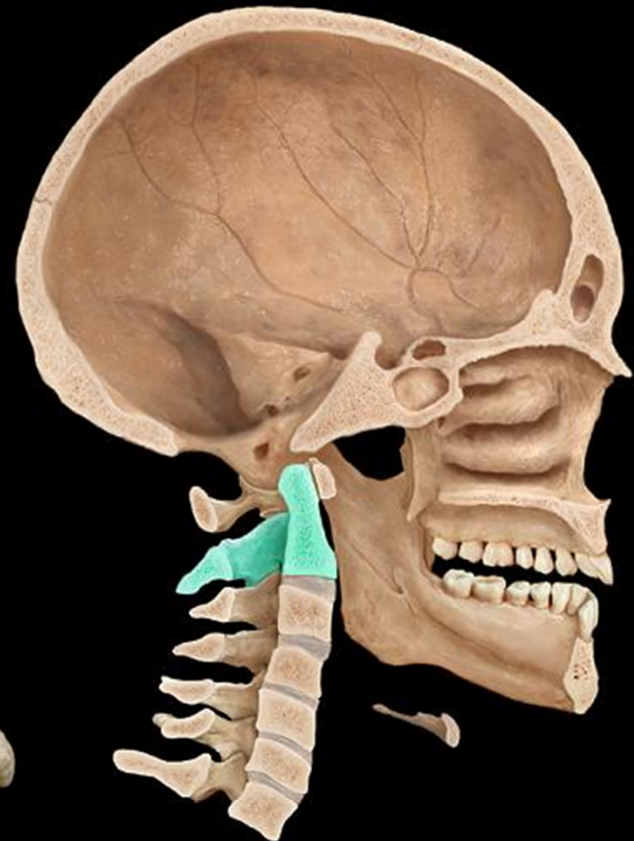

5 Fused Sacral Vertebrae



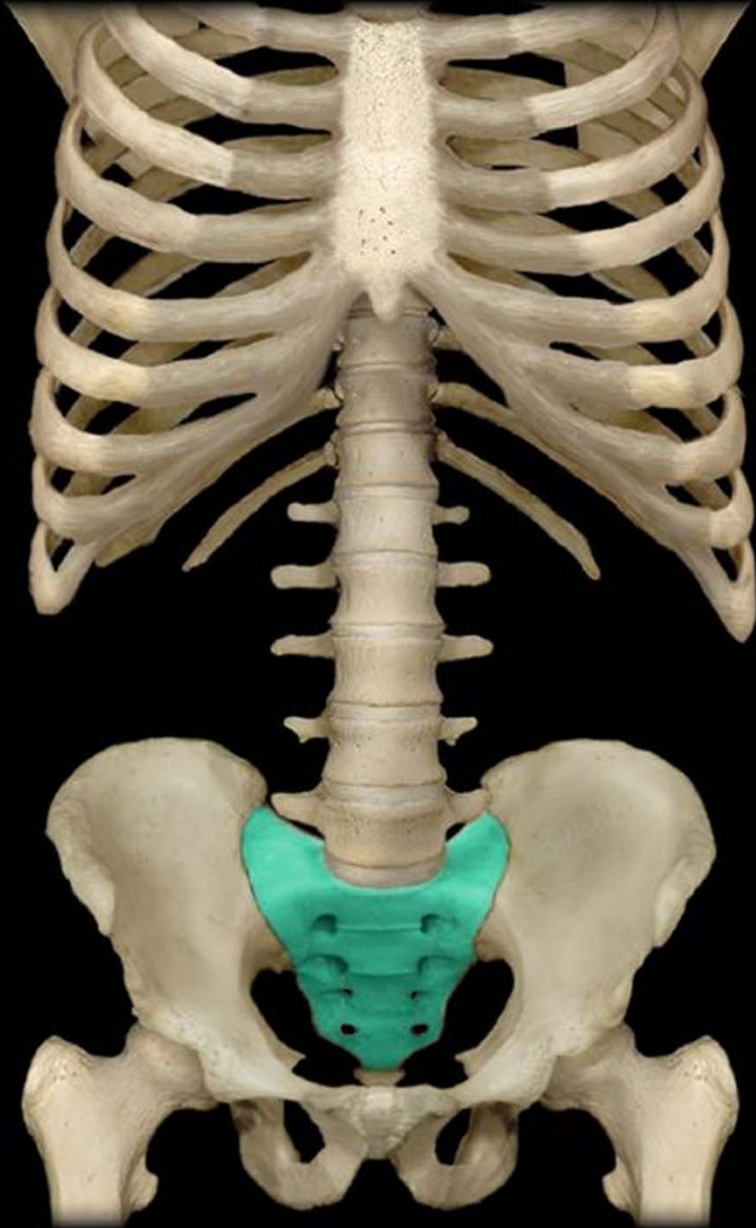

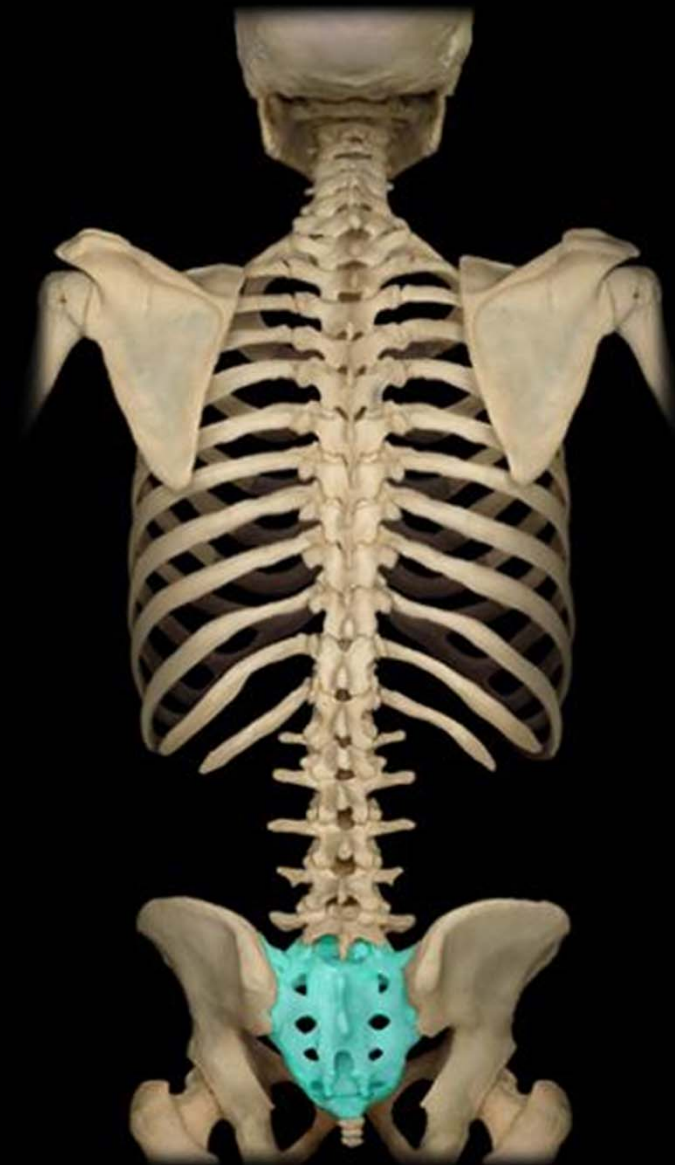

Coccyx



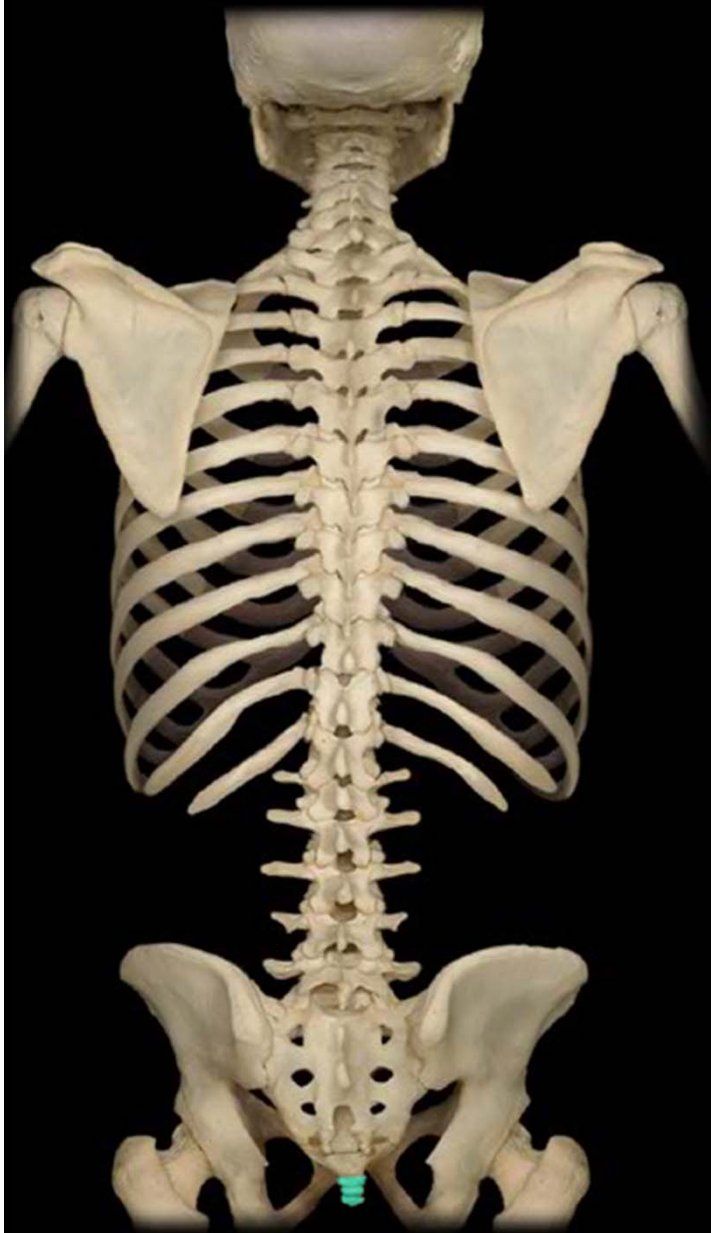

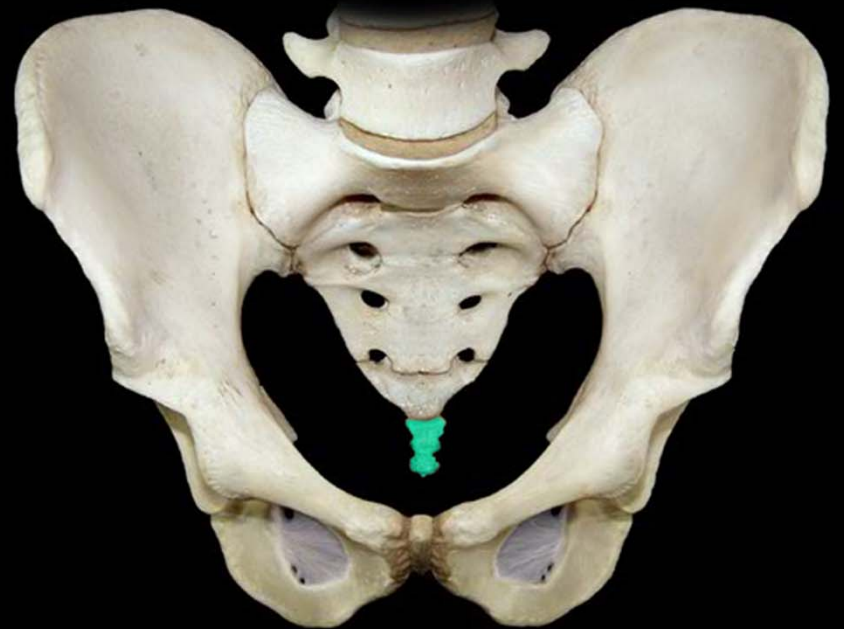

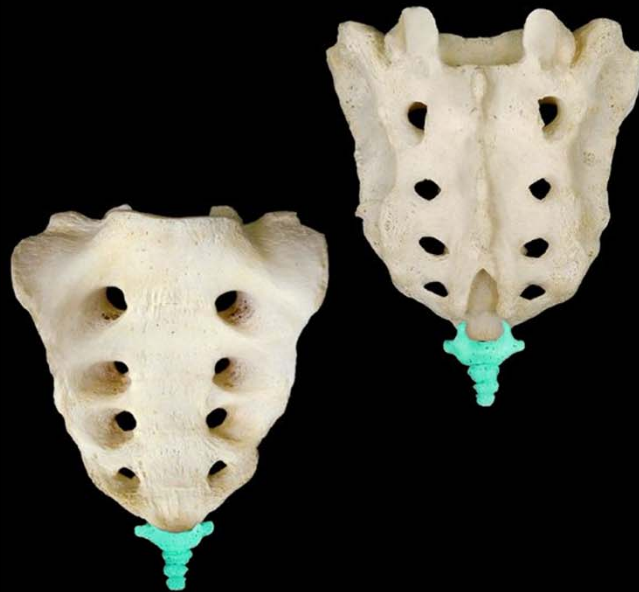

Sternum



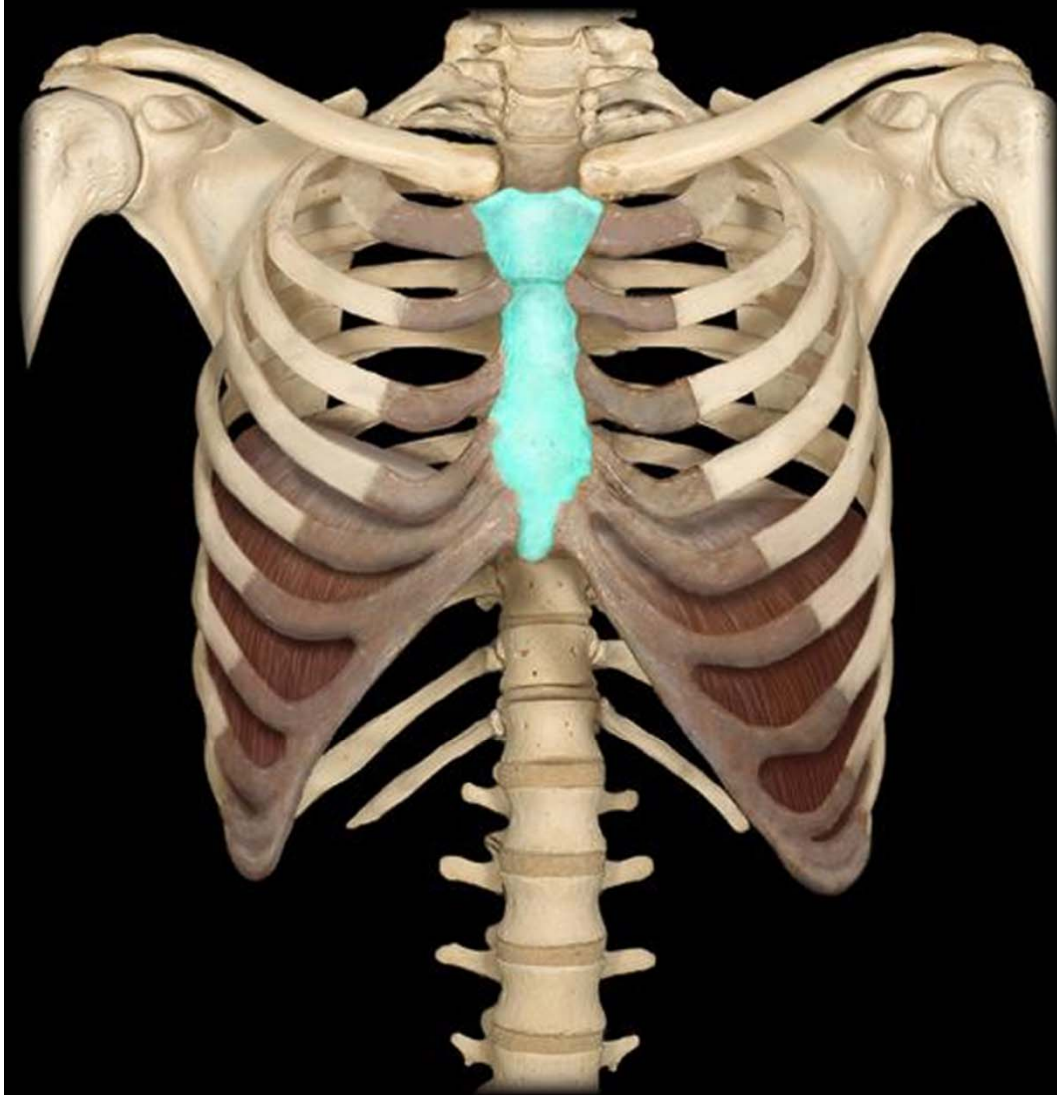

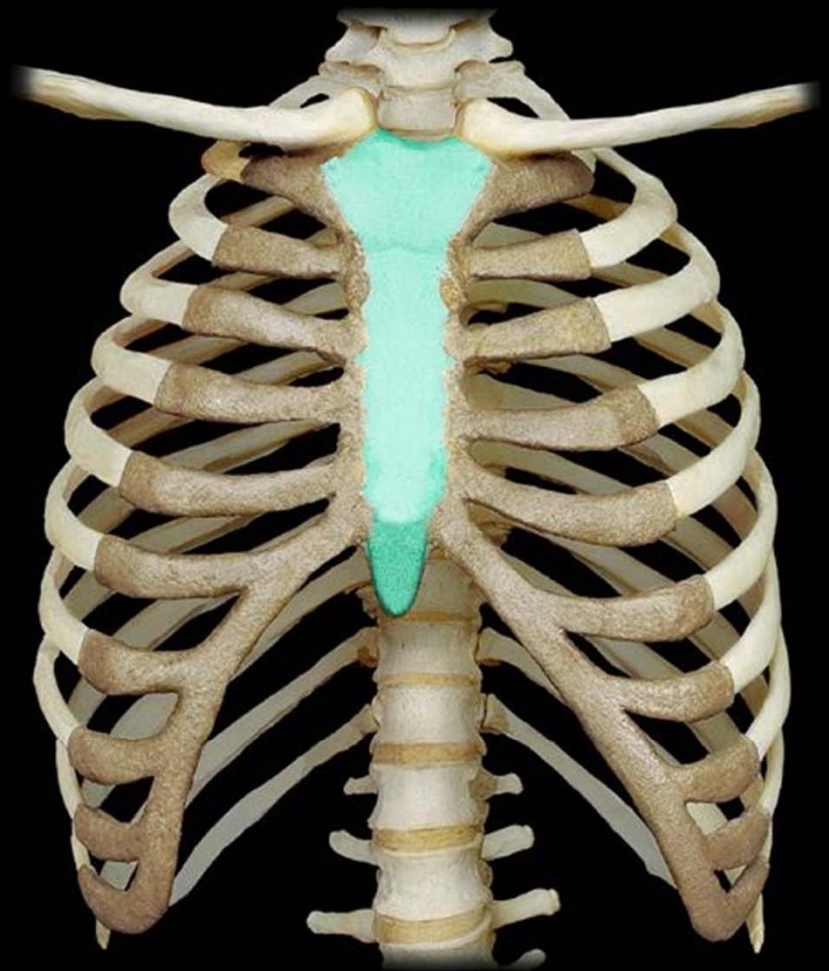

Manubrium of Sternum



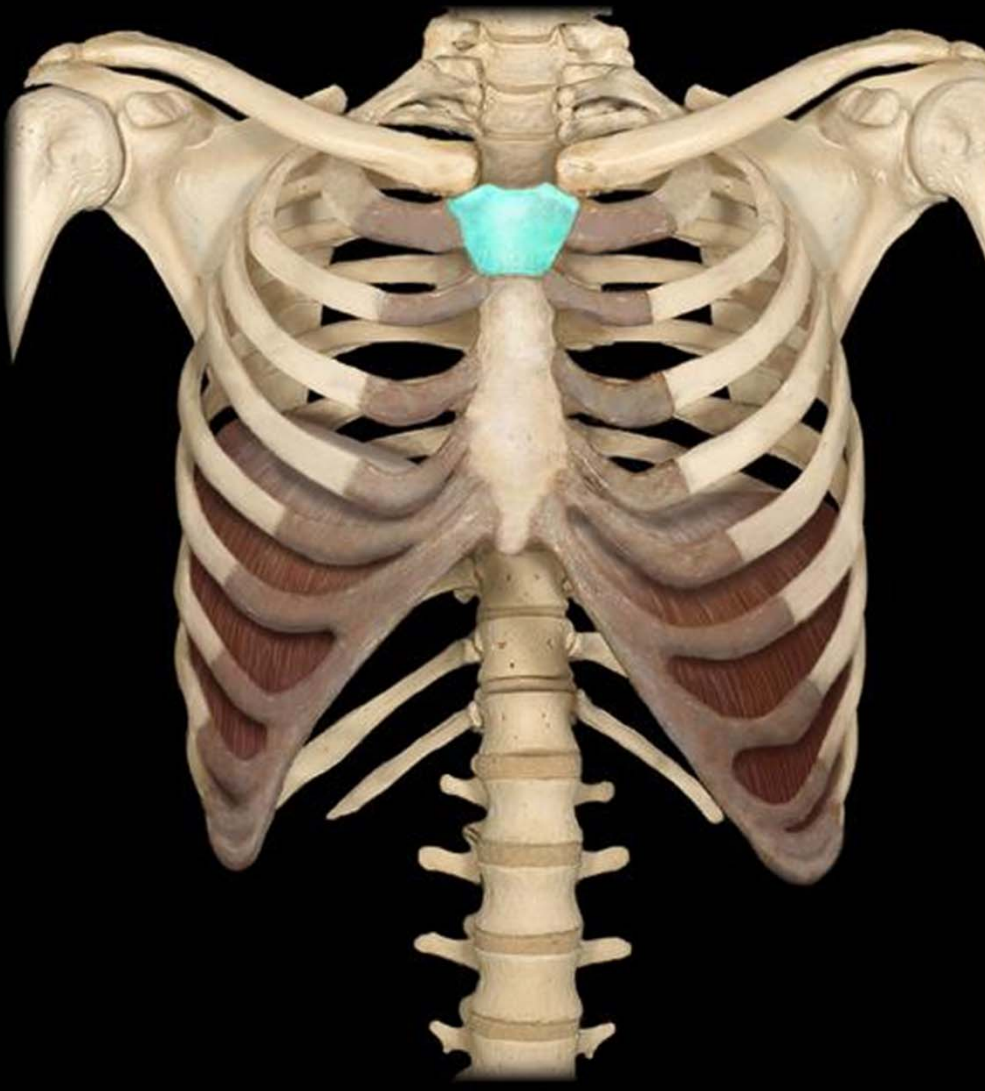

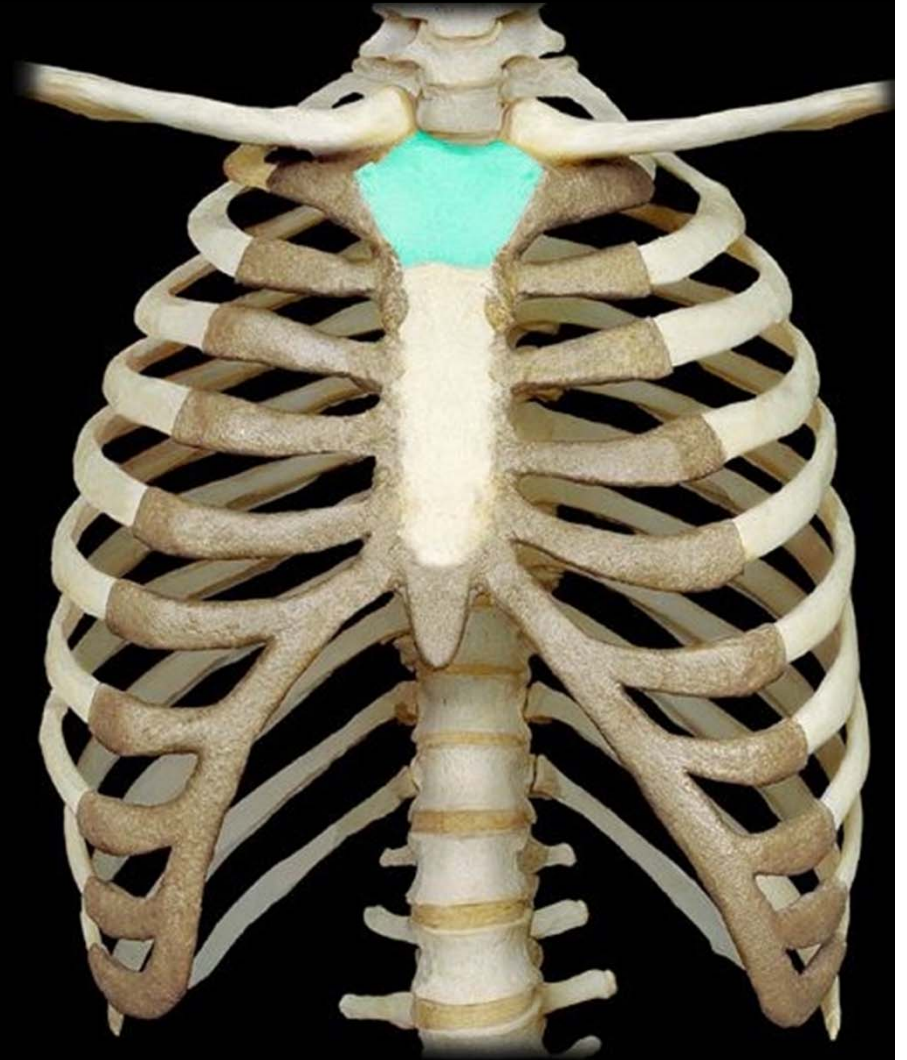

Body of the Sternum



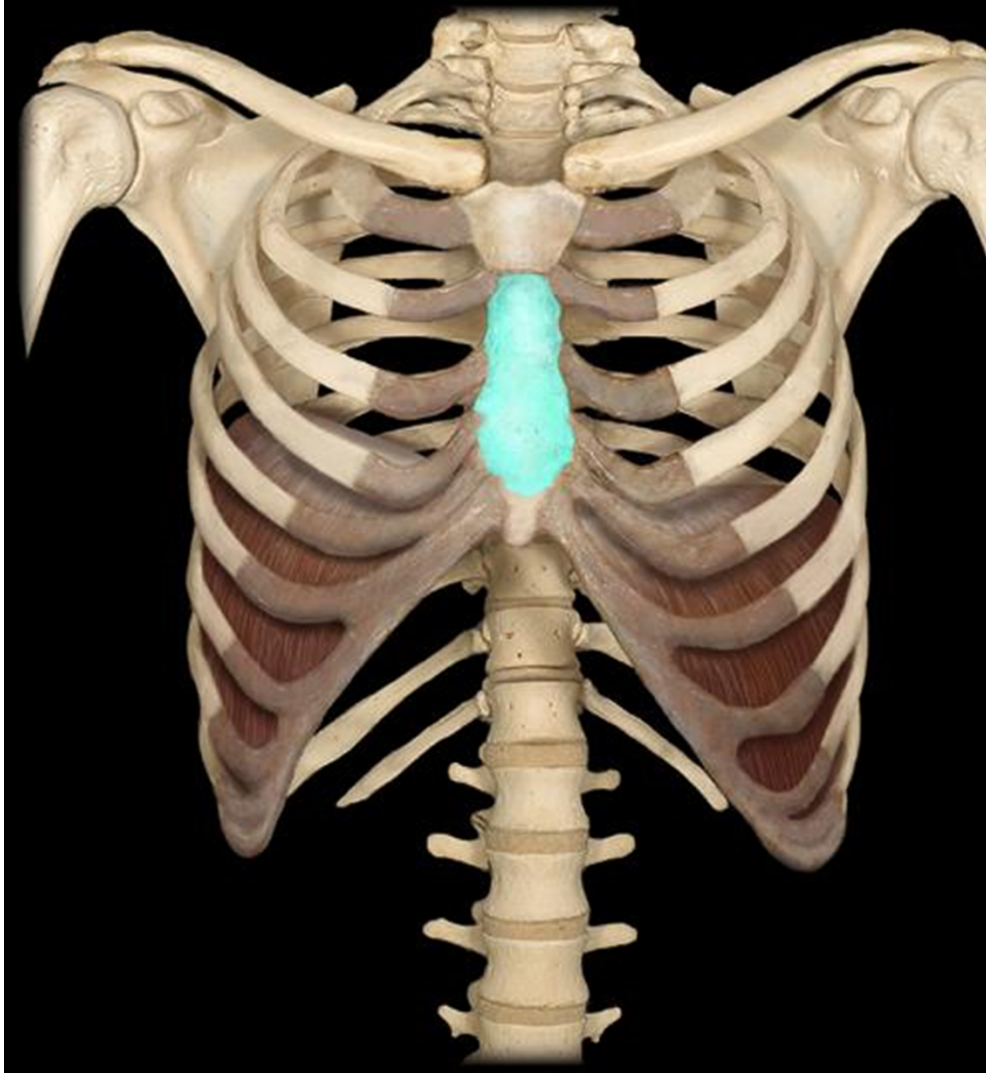

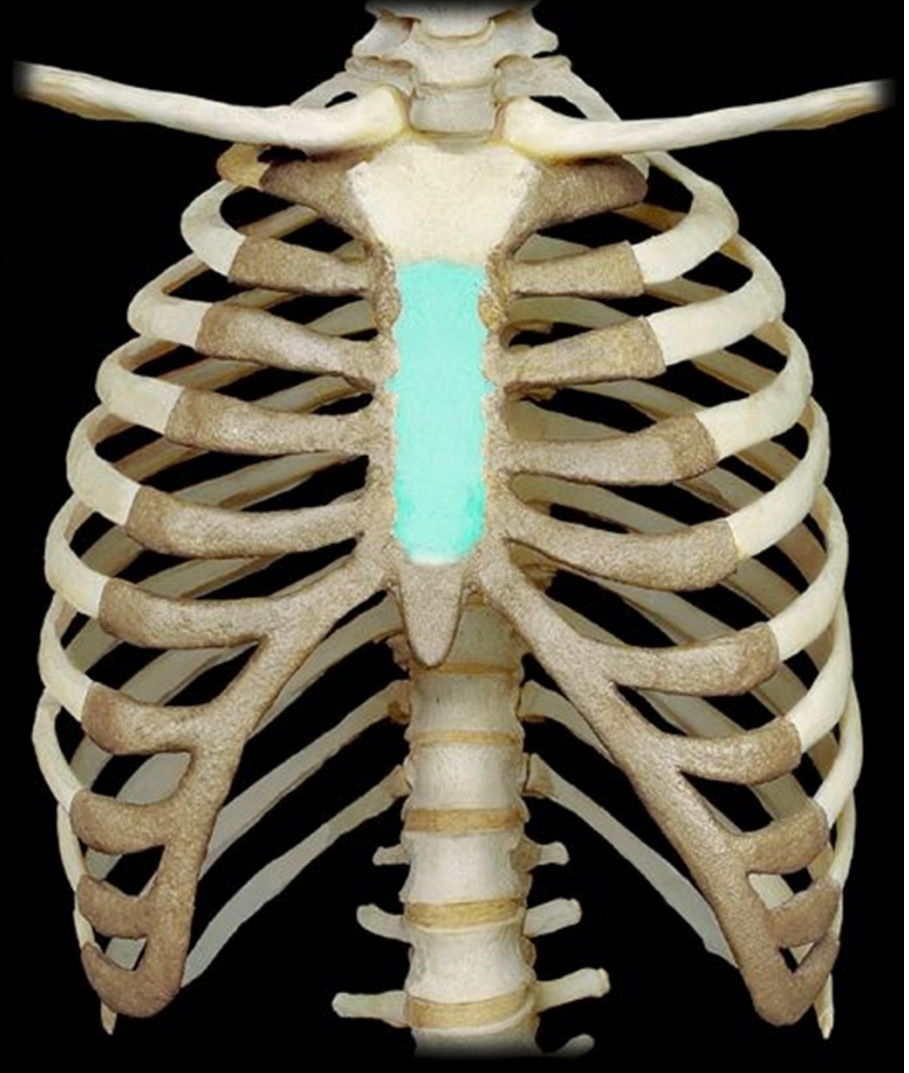

Xiphoid Process



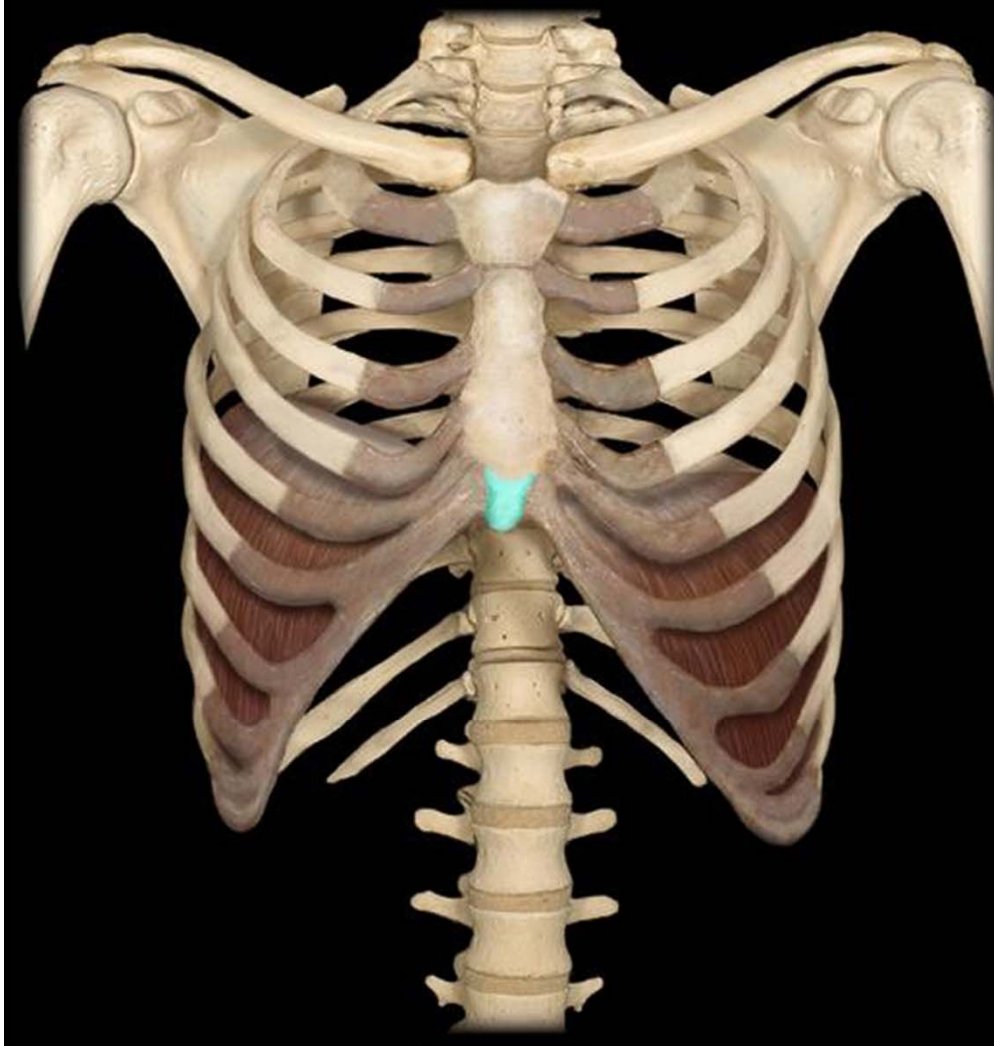

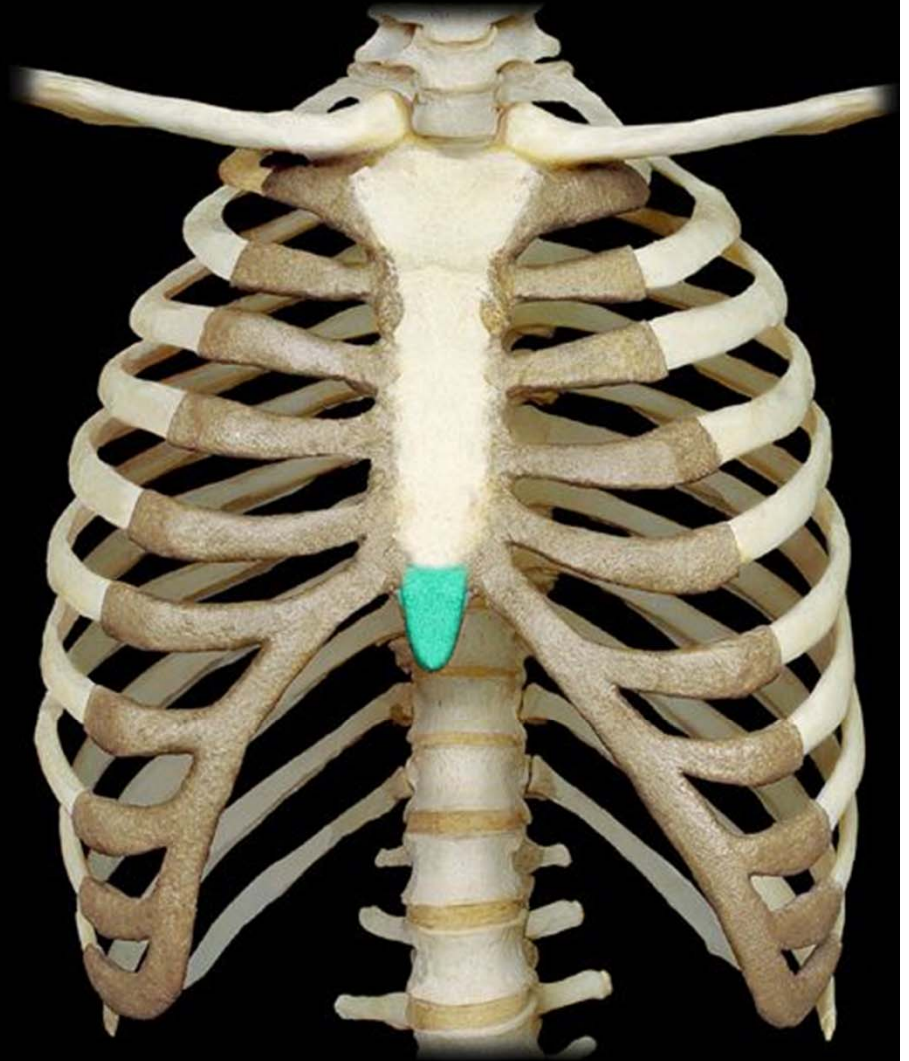

Jugular notch



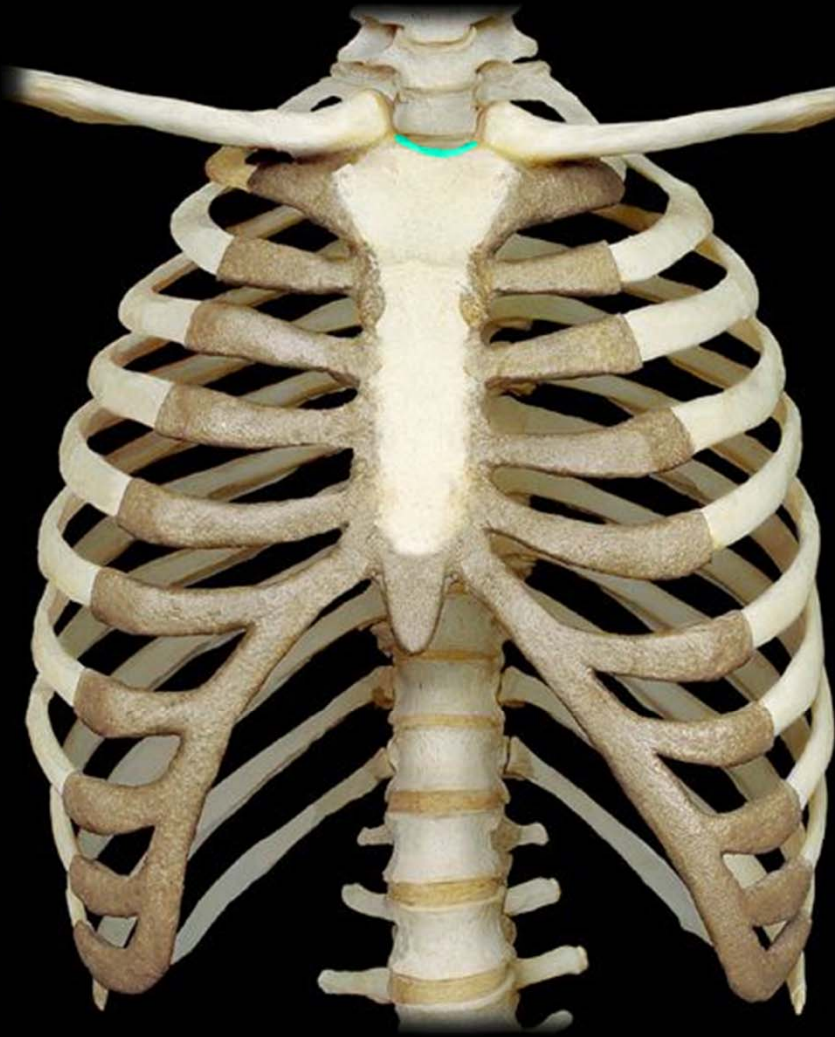

Sternal angle



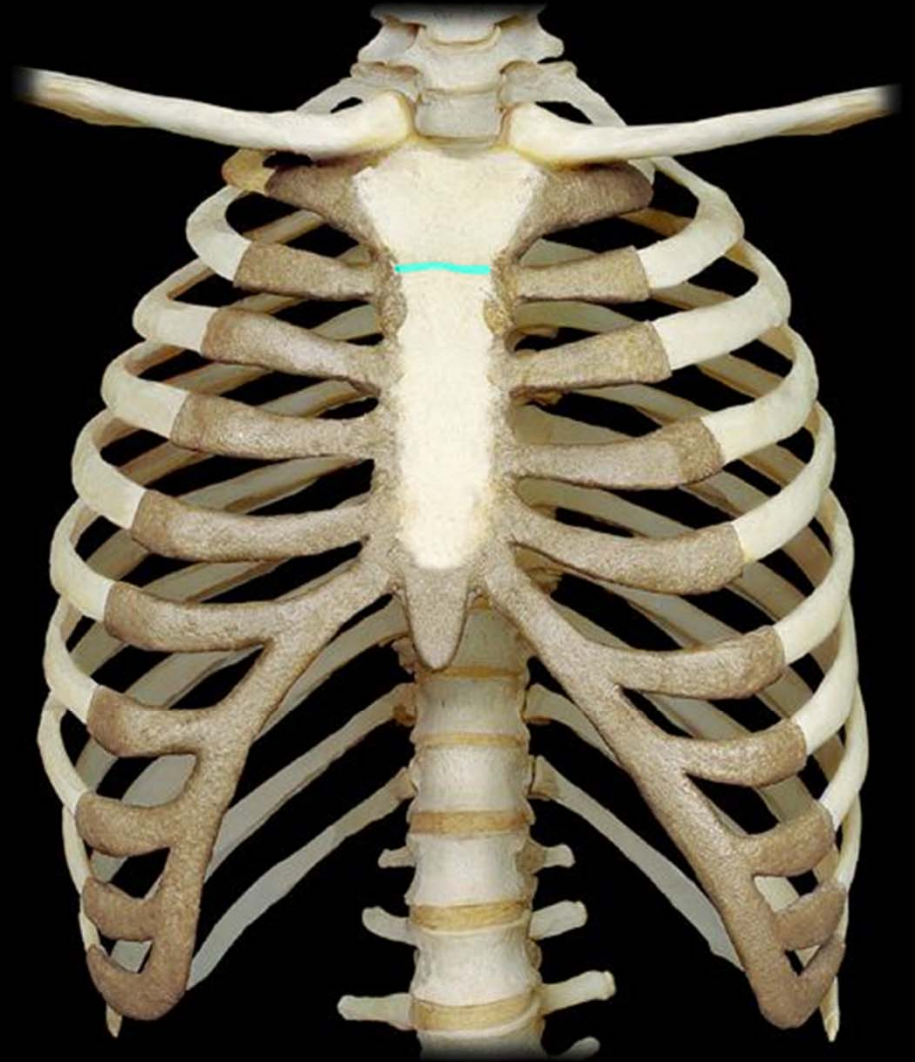

Costal Cartilages



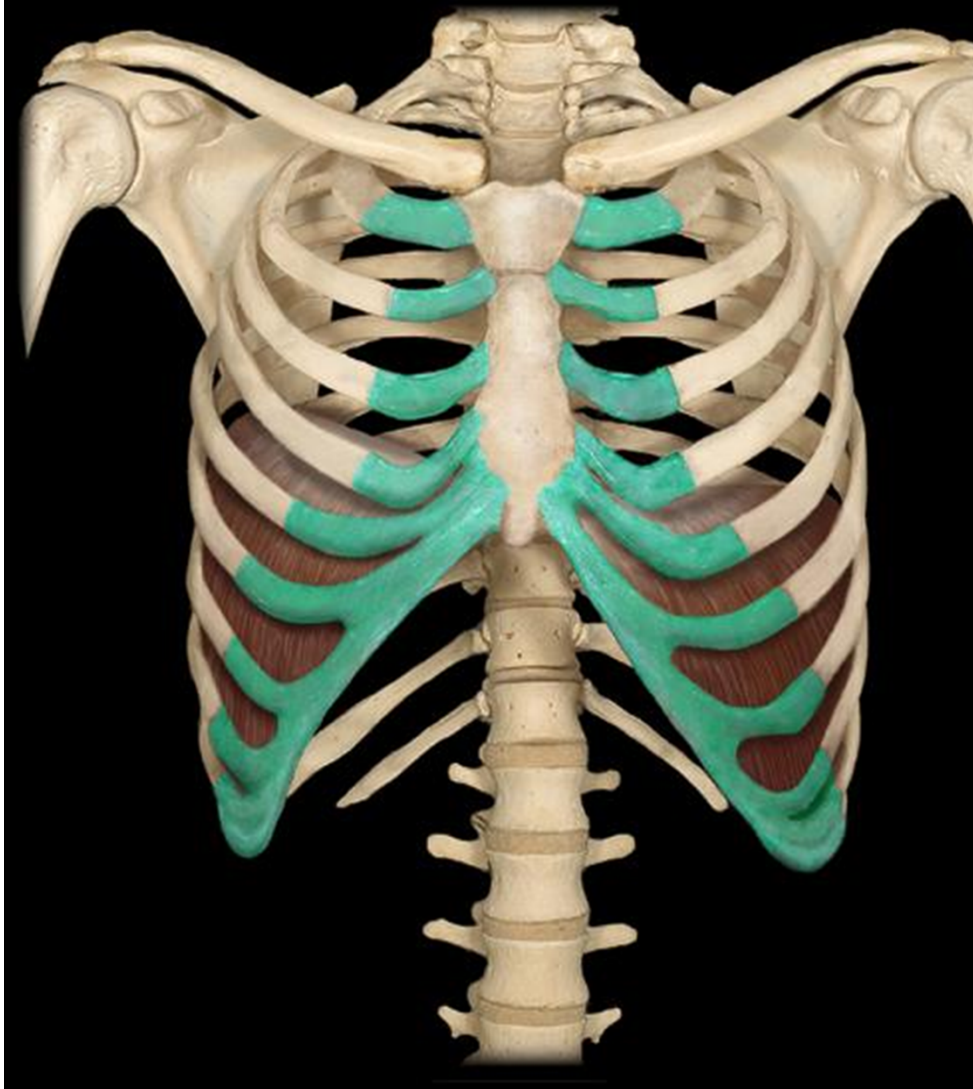

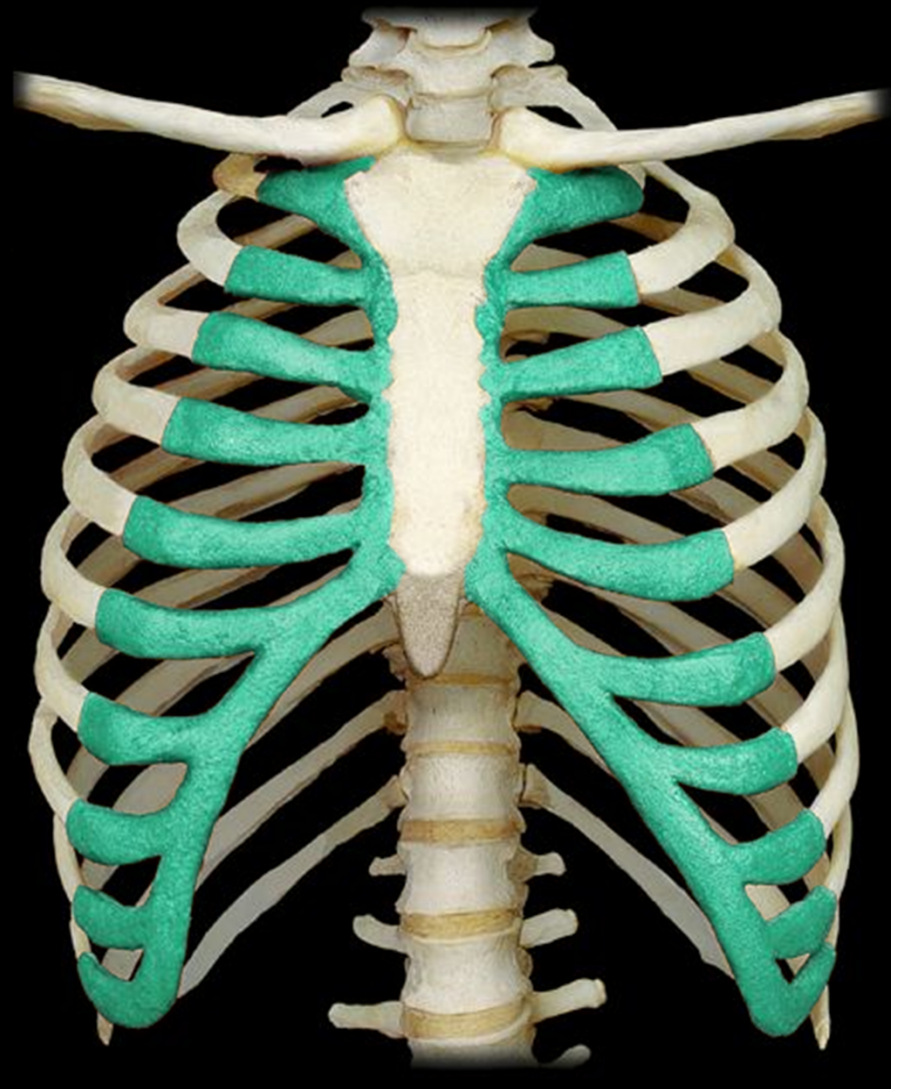

True Ribs



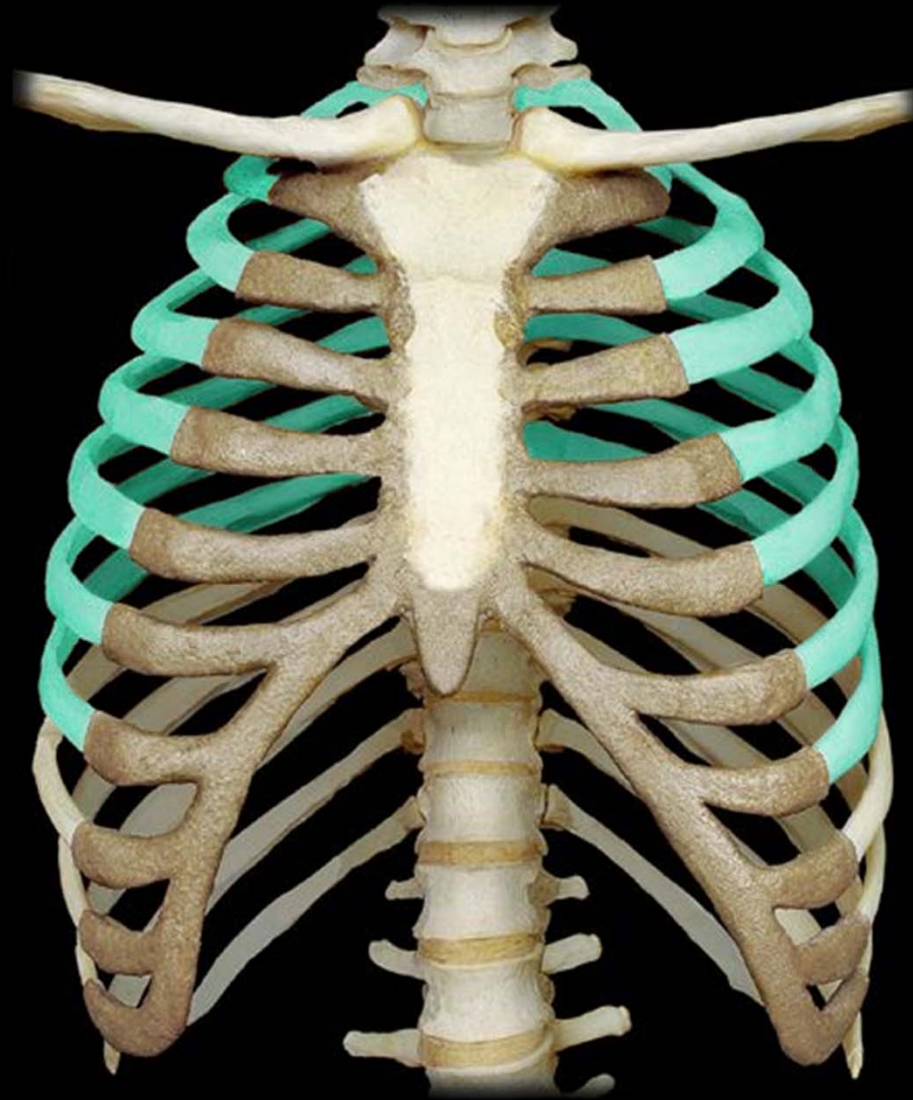

Rib Pairs 1 - 7

False Ribs



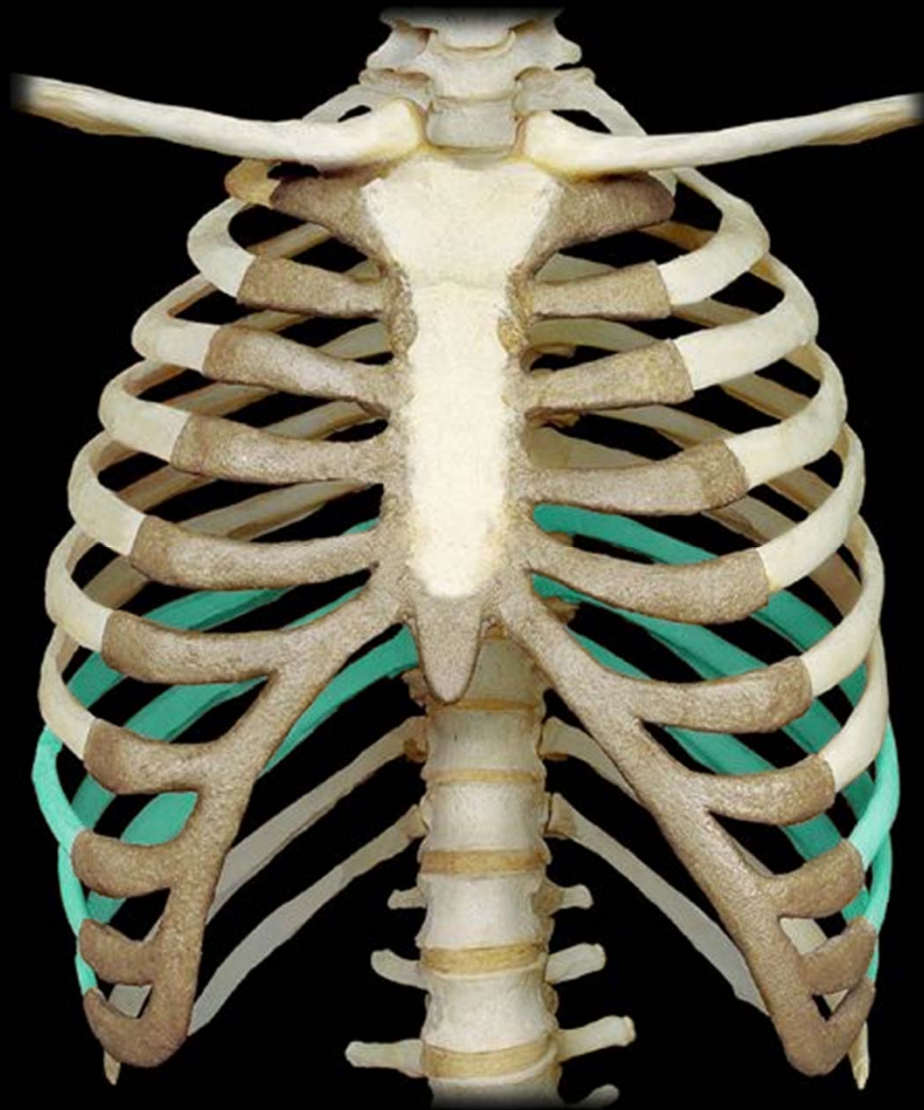

Rib Pairs 8 - 12

Floating Ribs

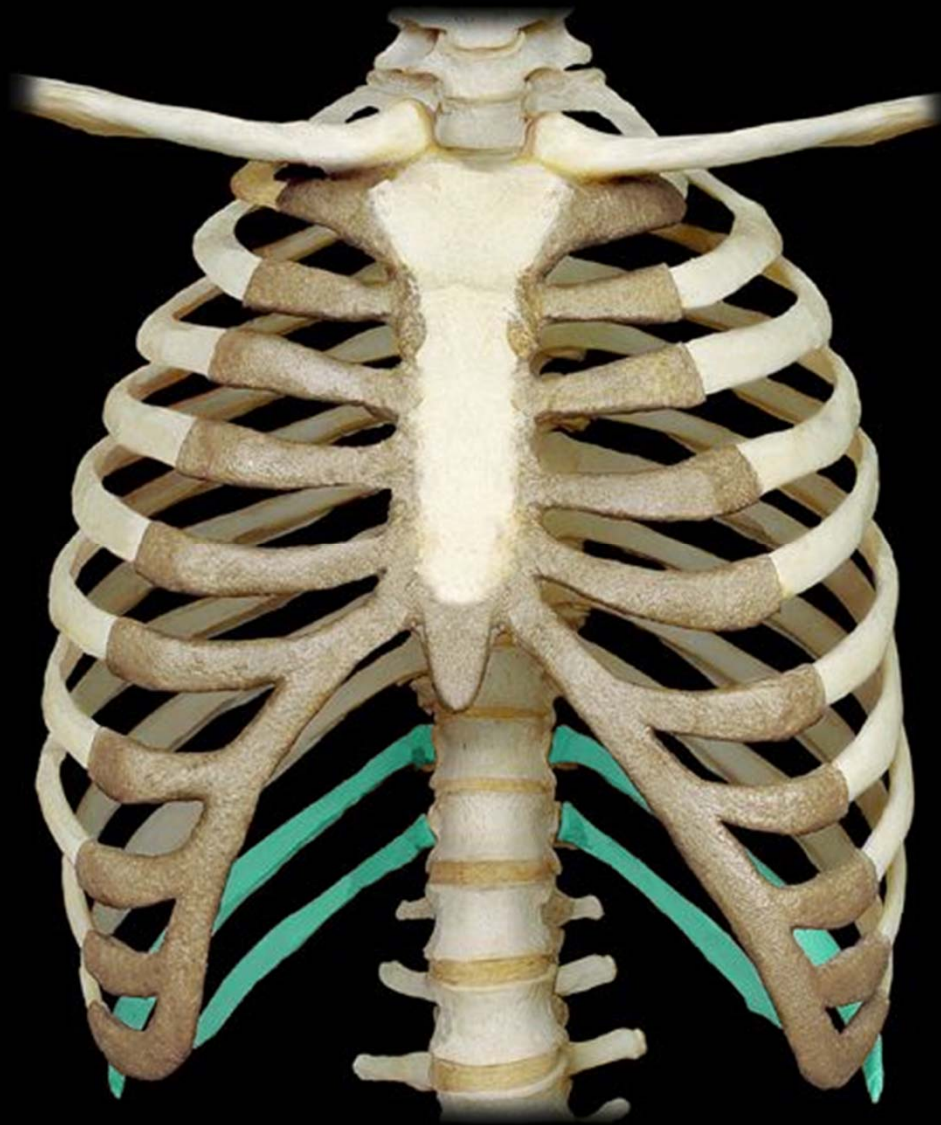

Rib Pairs 11 - 12

Appendicular Skeleton



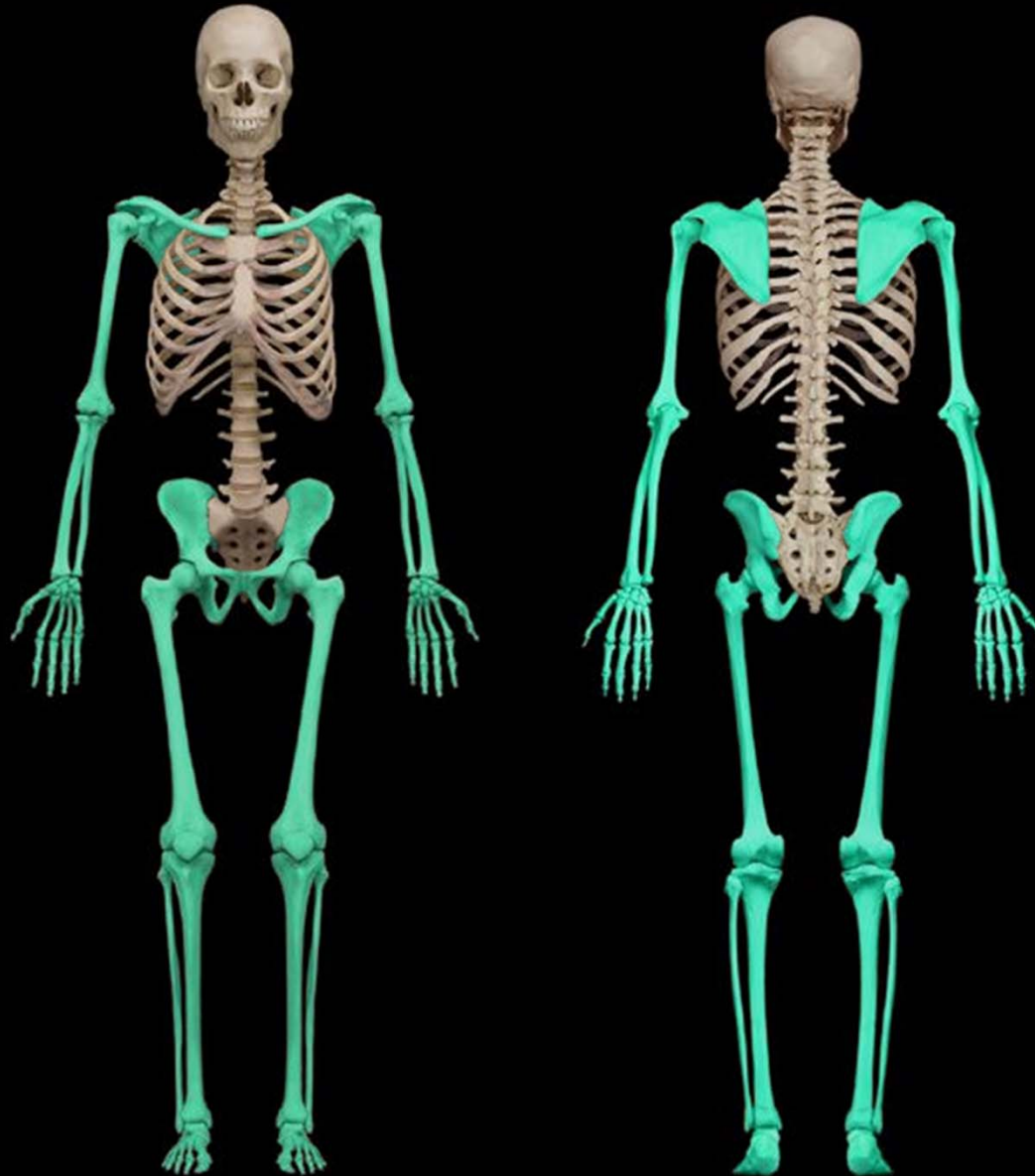

Clavicle



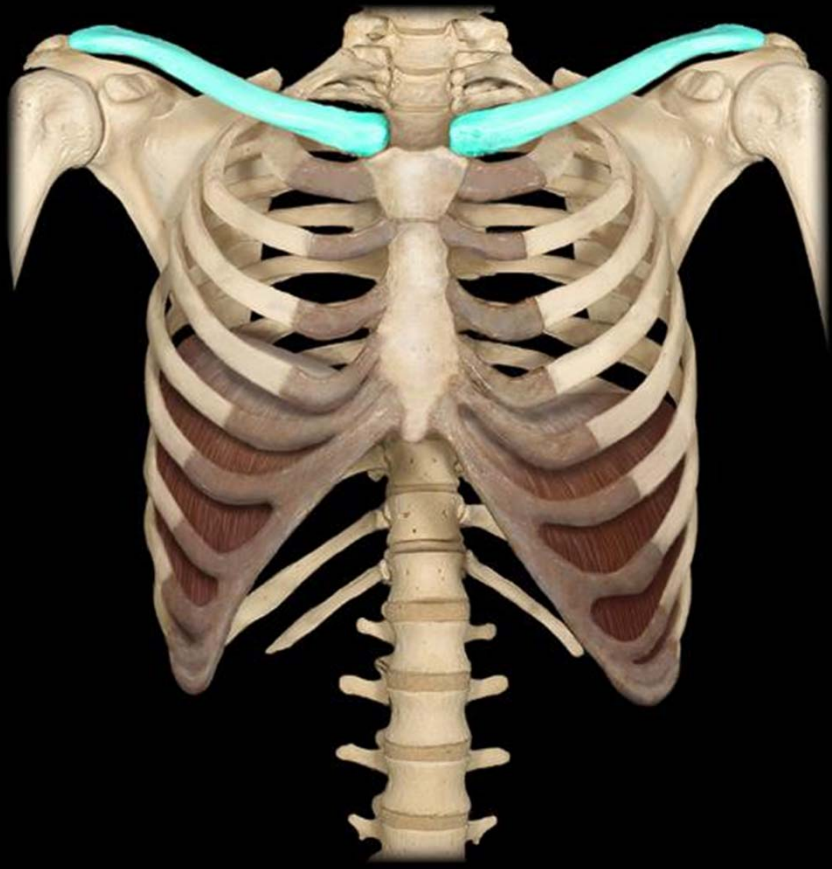

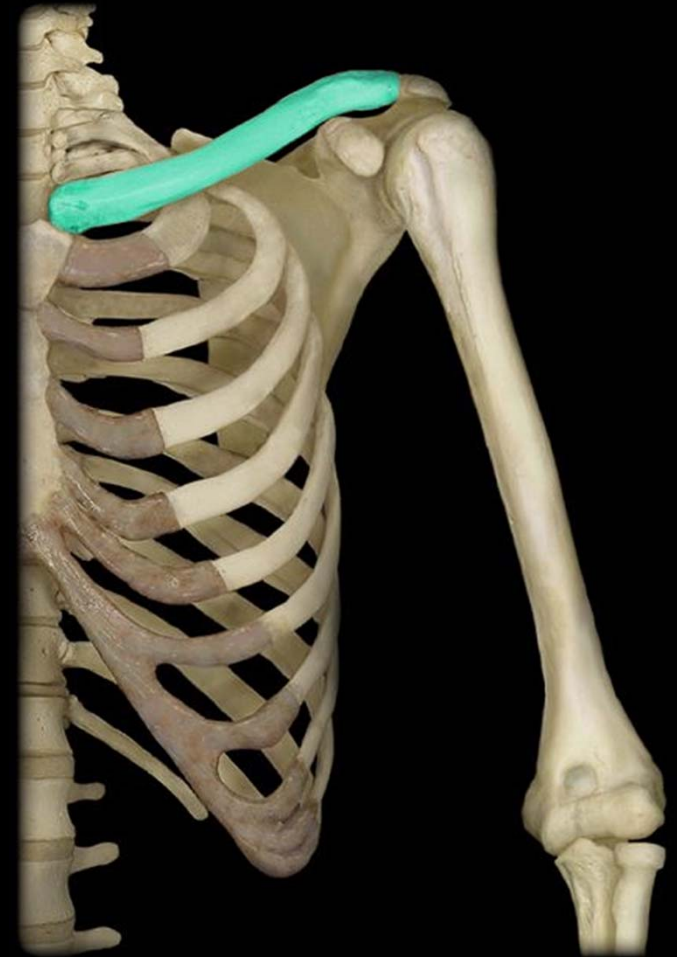

Scapula



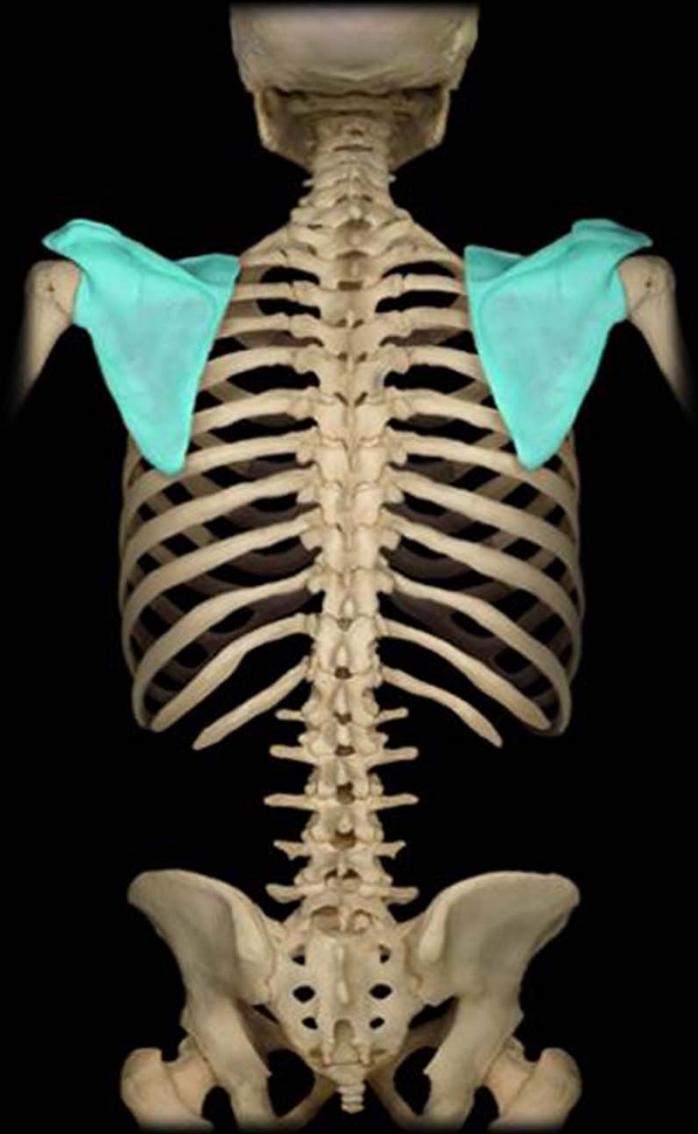

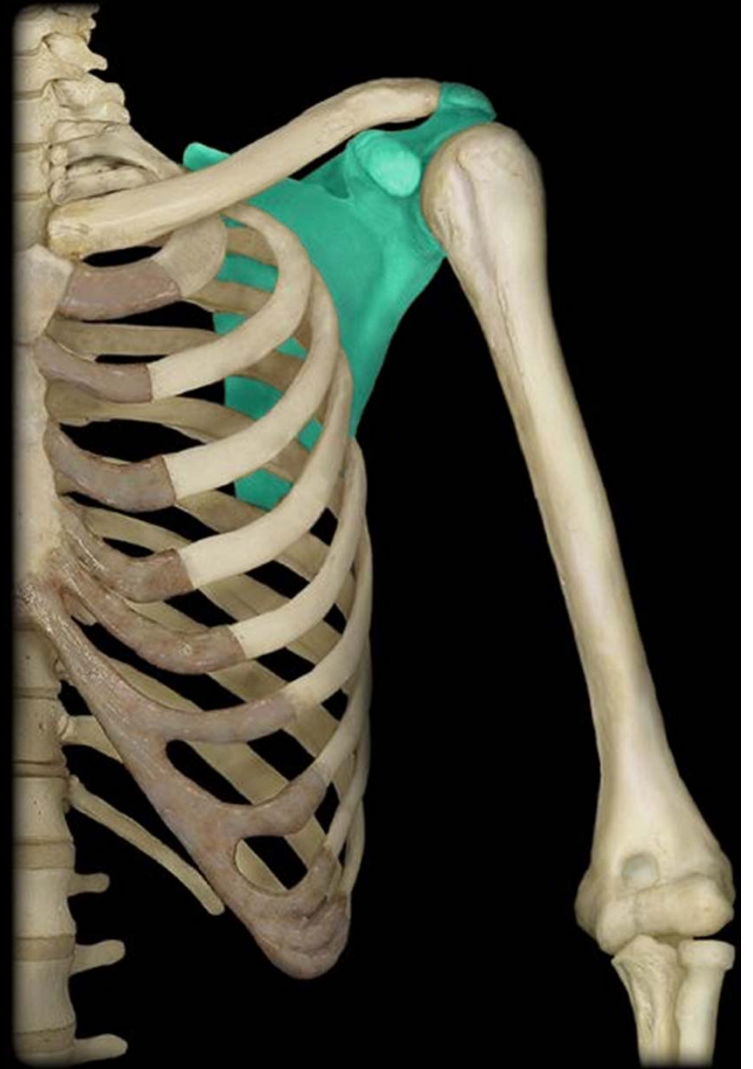

Scapula



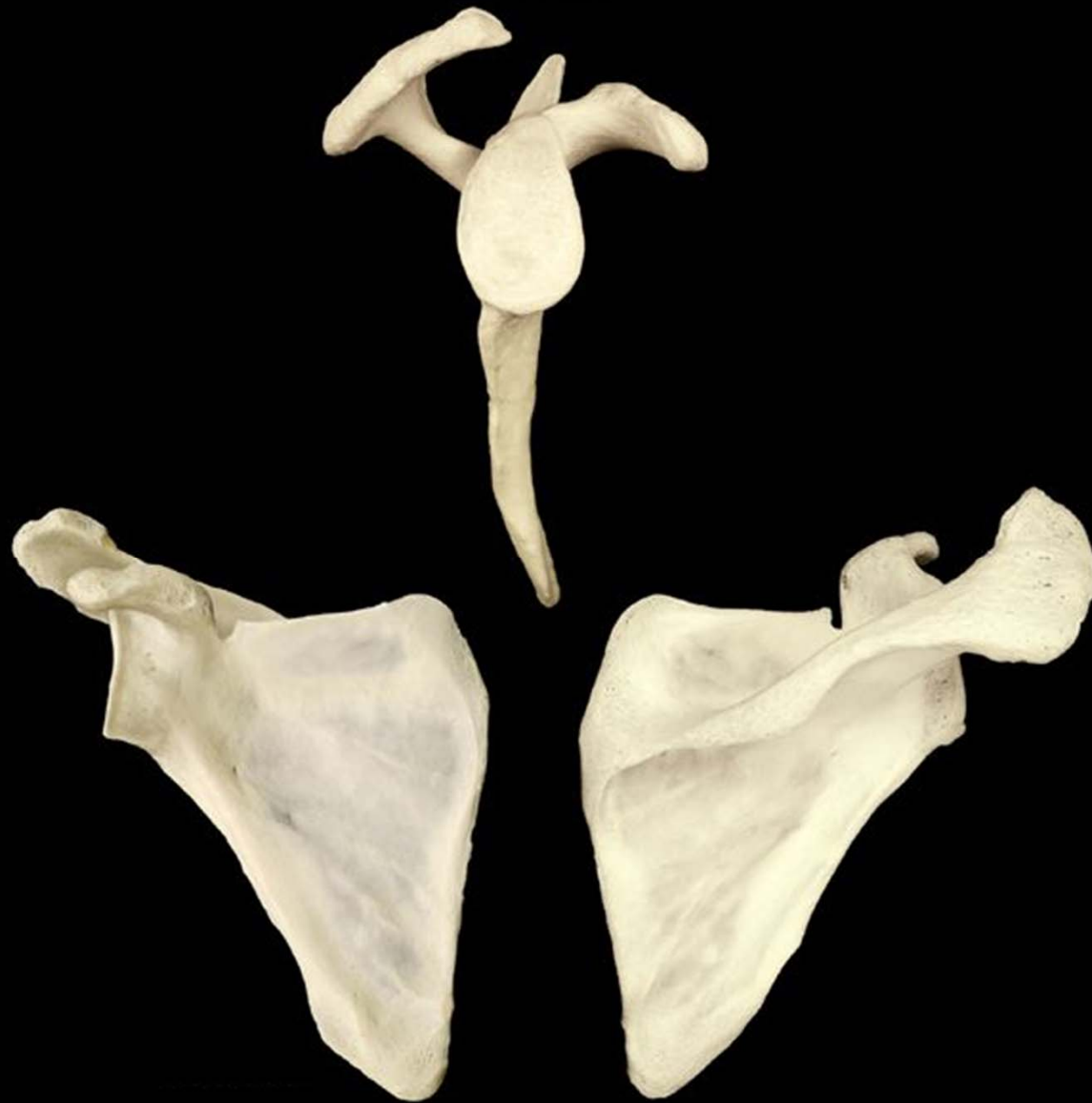

Medial Border



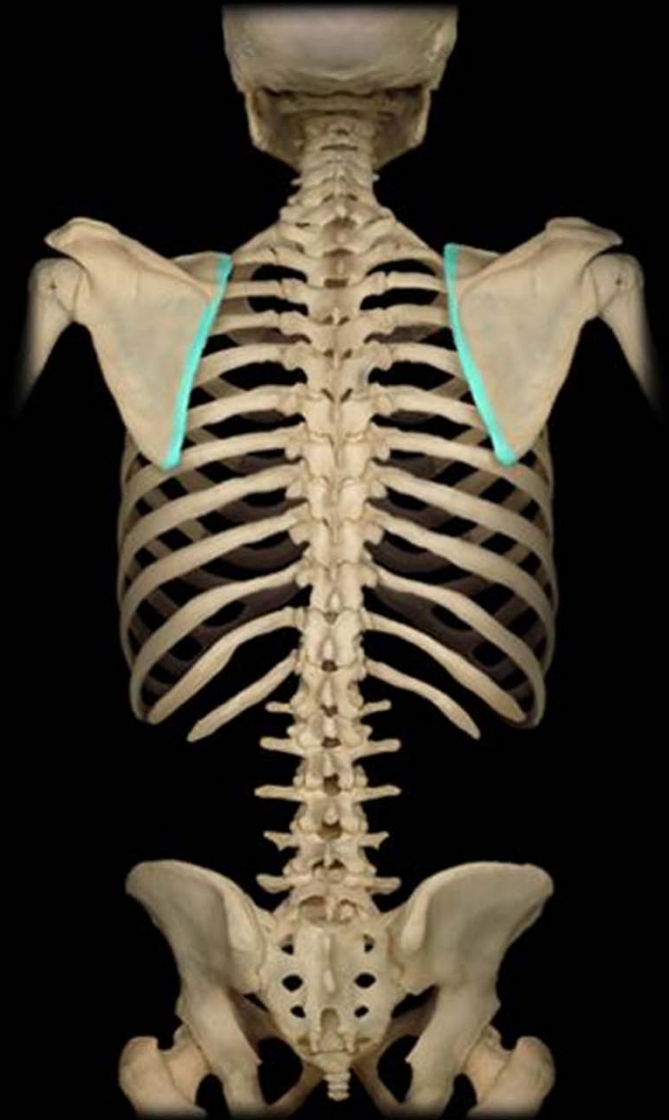

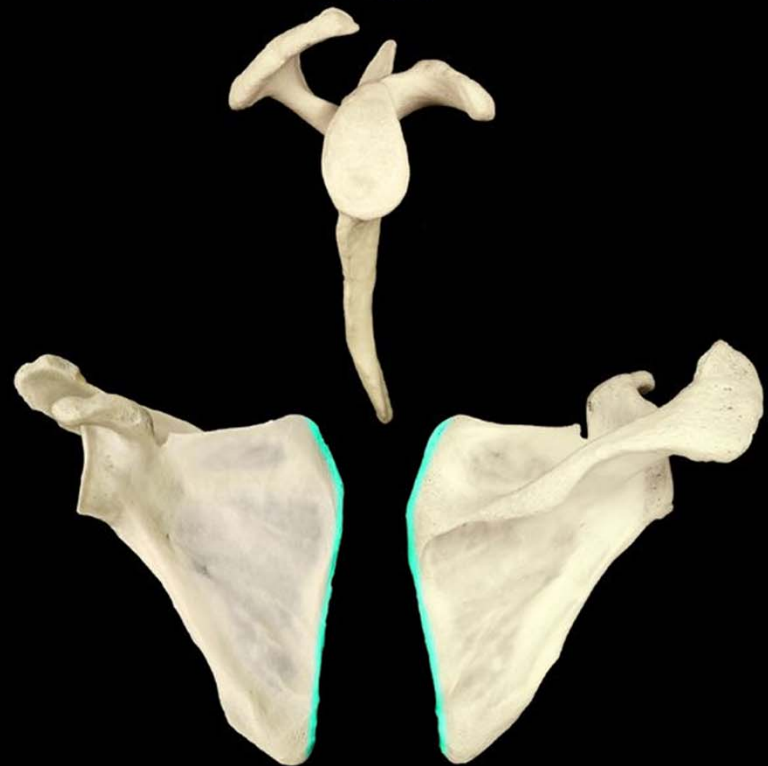

Spine



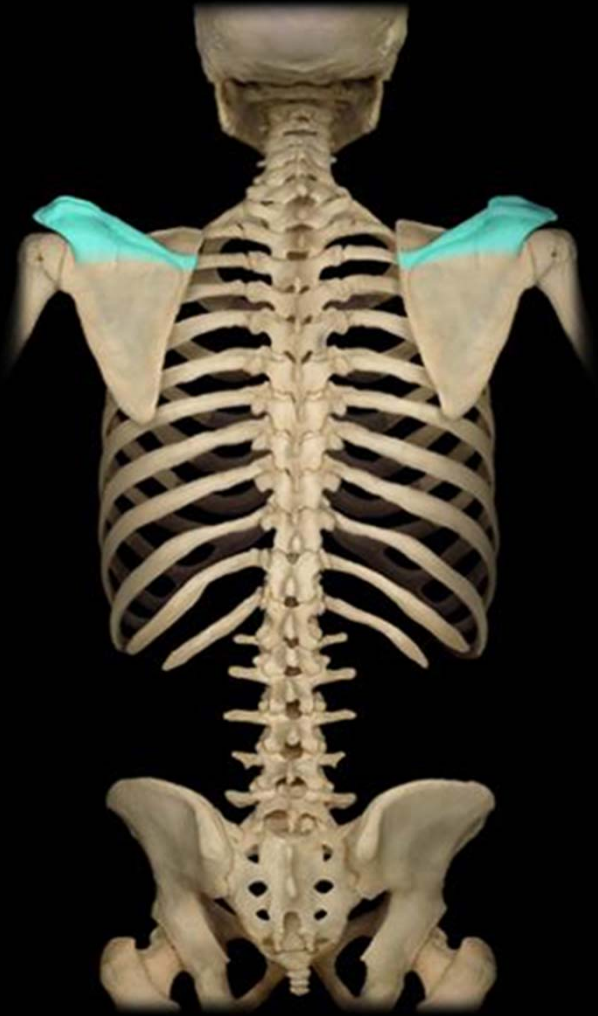

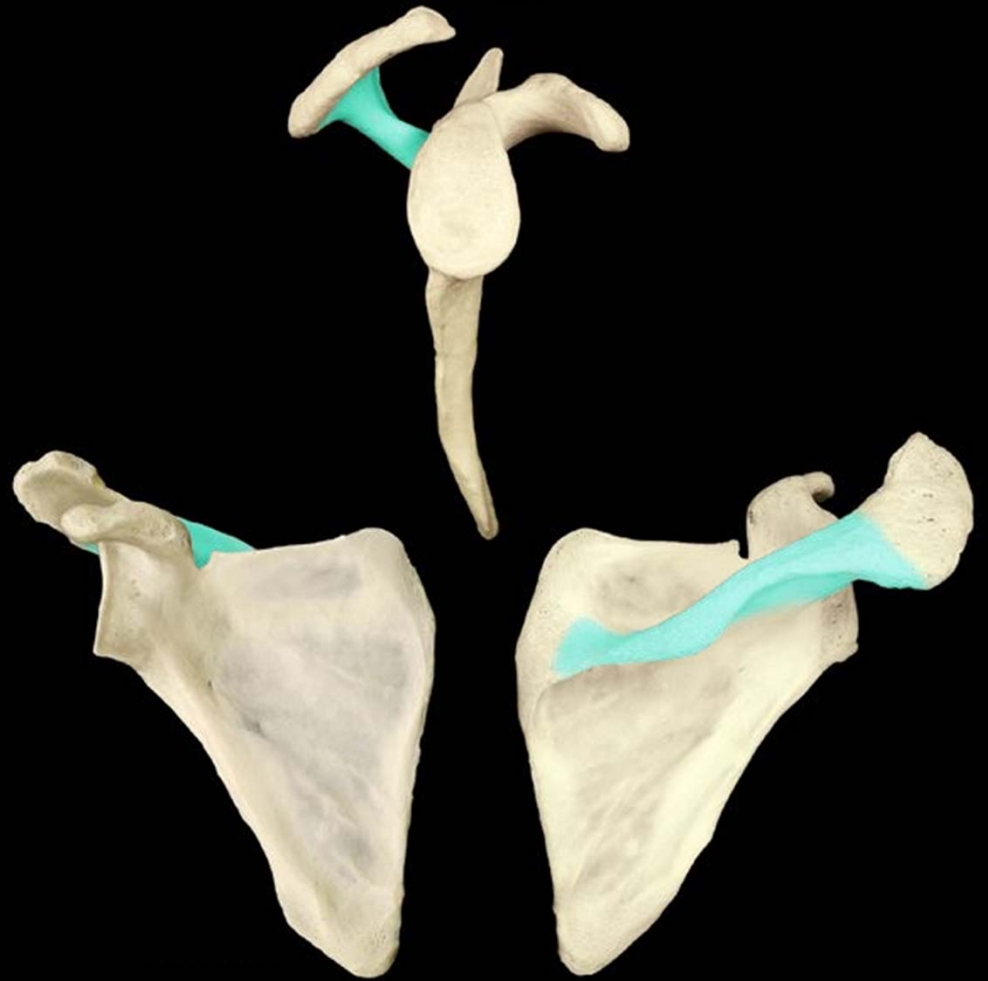

Acromion Process



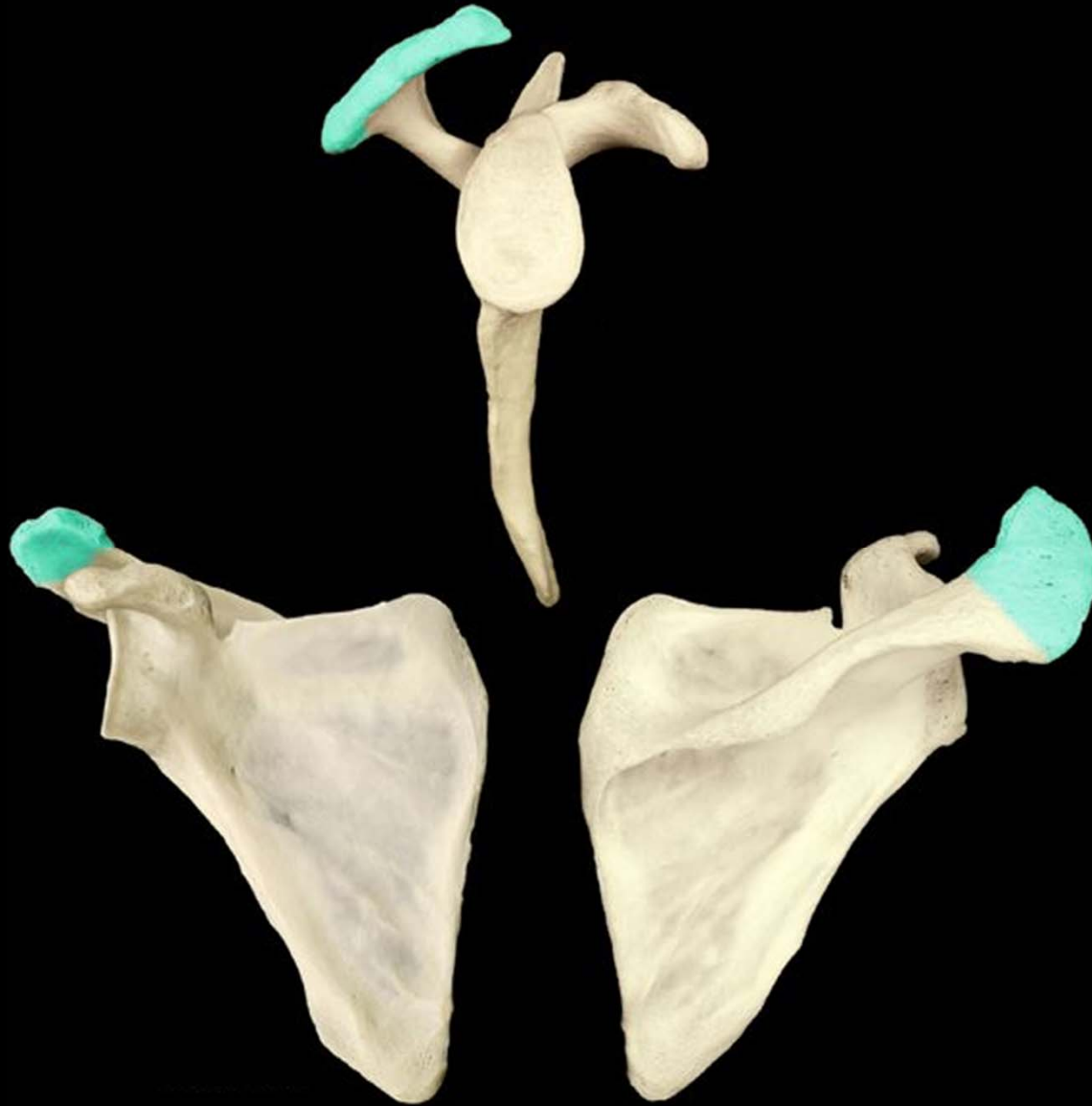

Glenoid Cavity



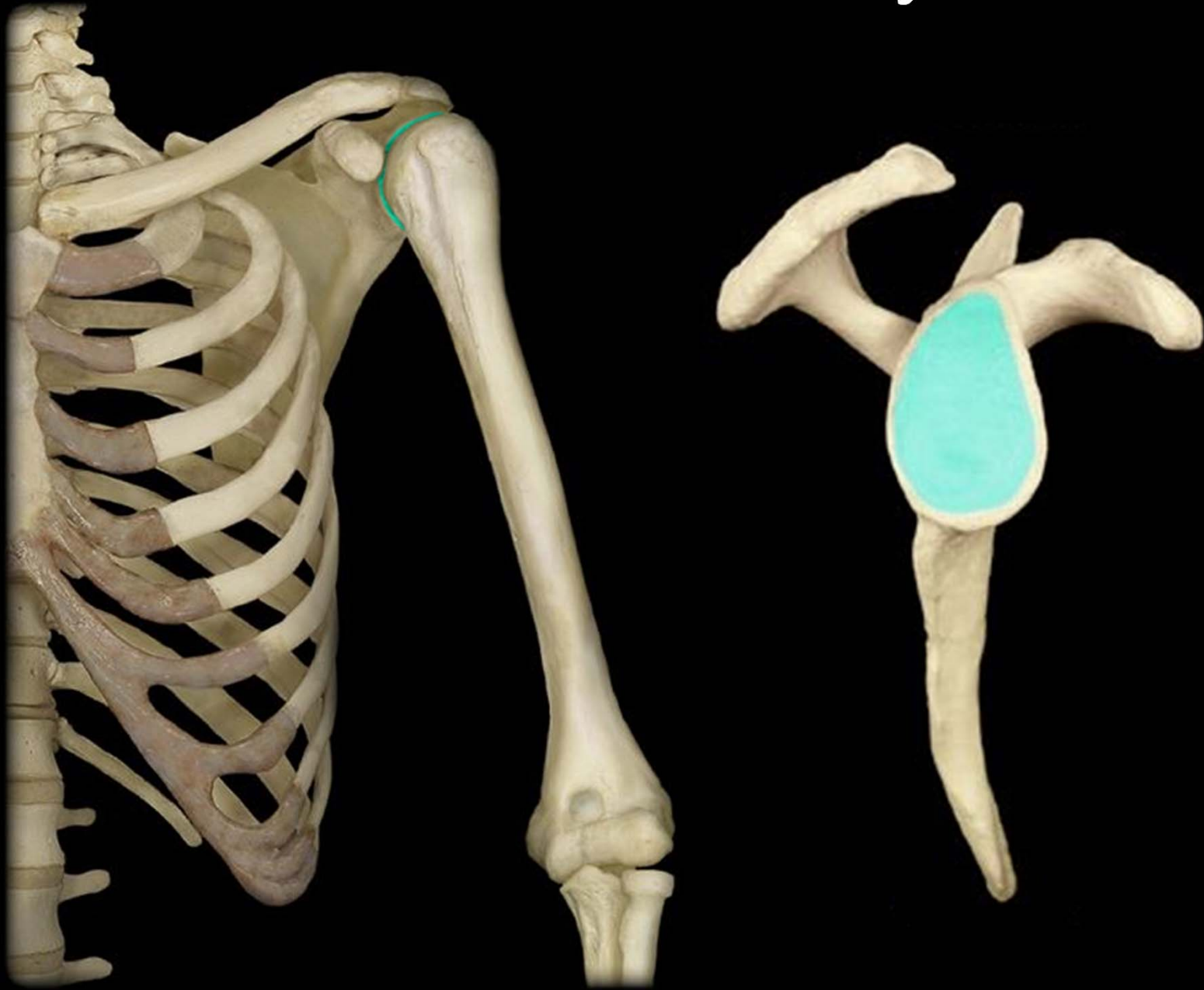

Humerus



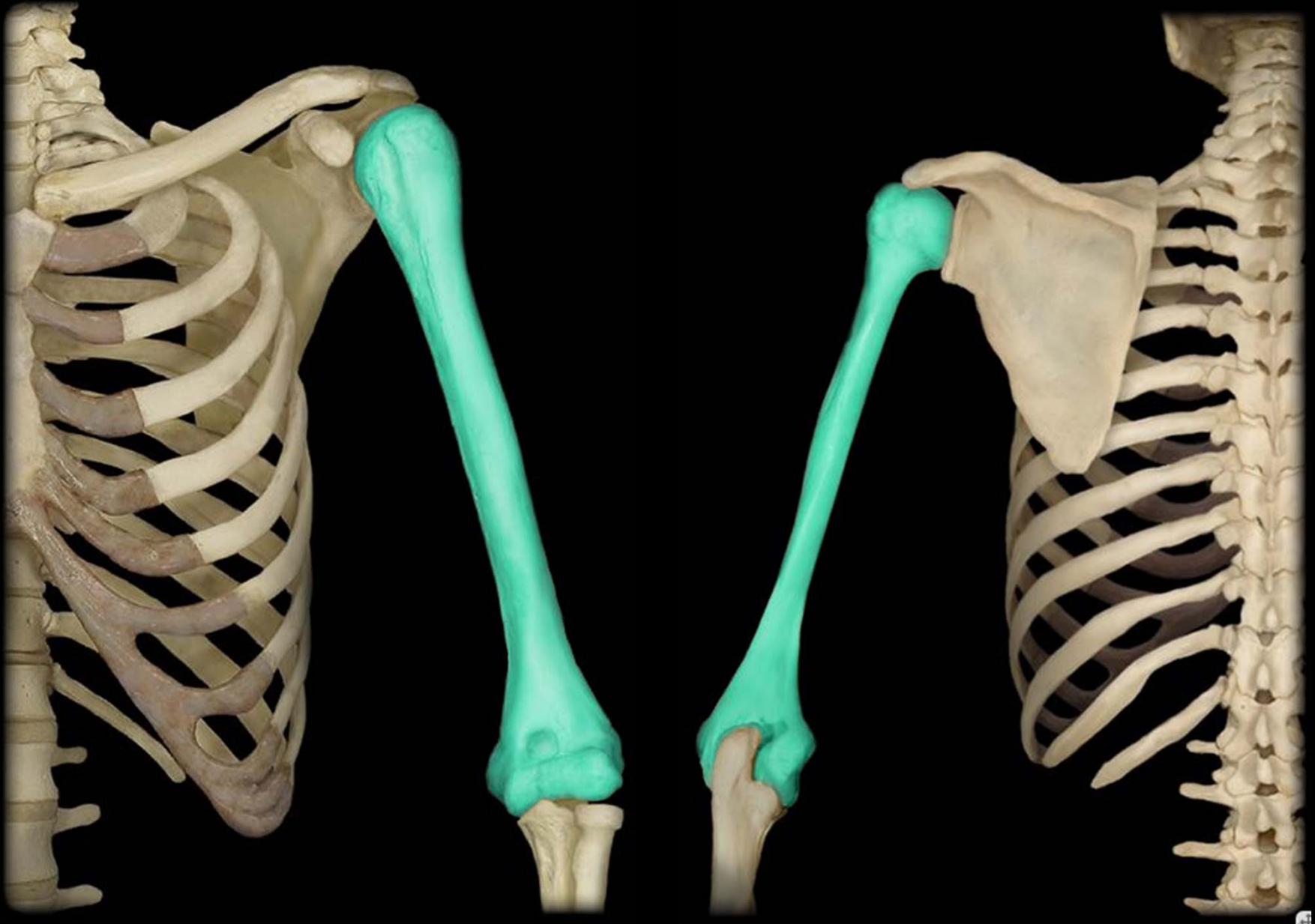

Humerus - Head



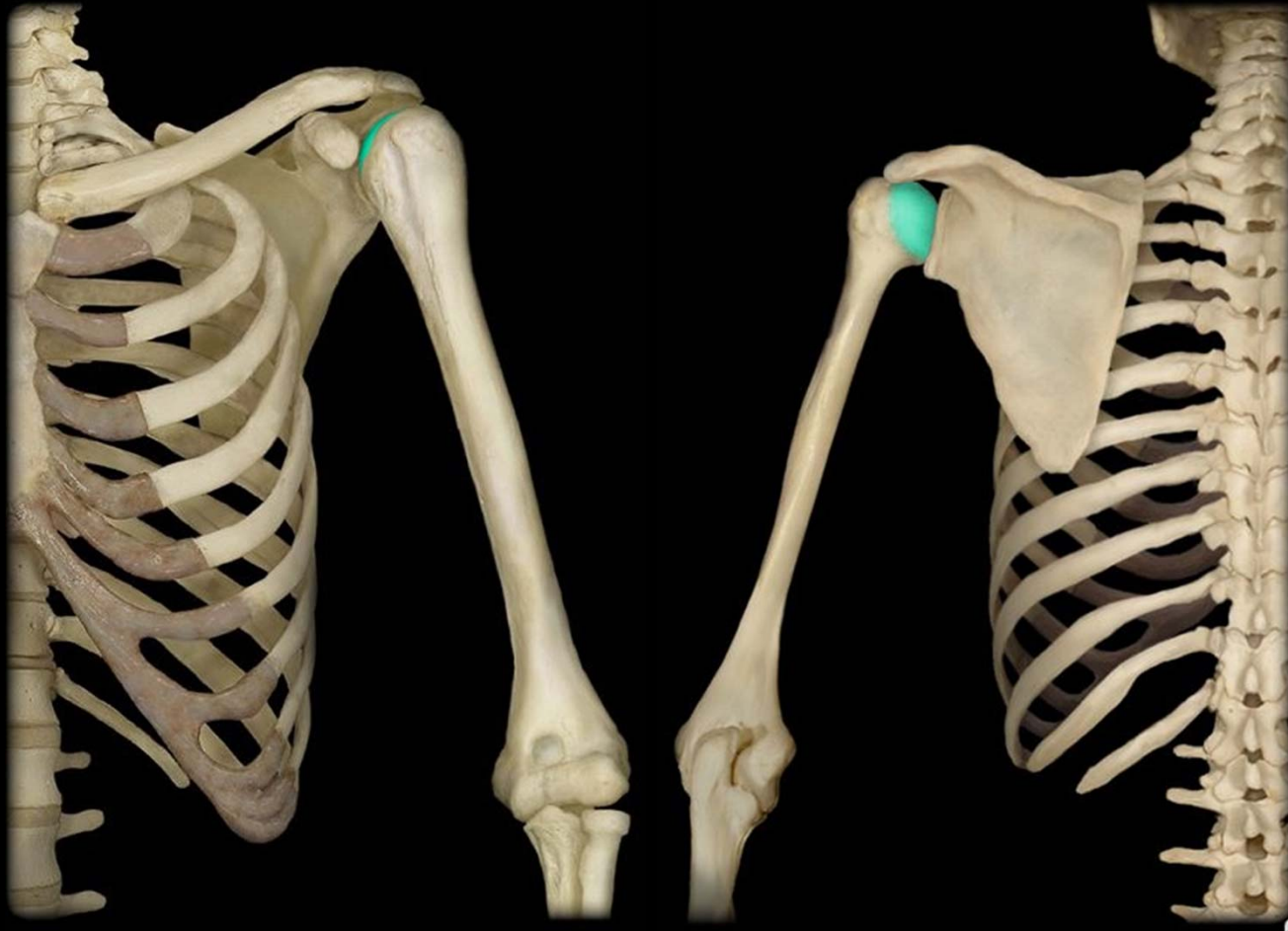

Humerus – Tubercles



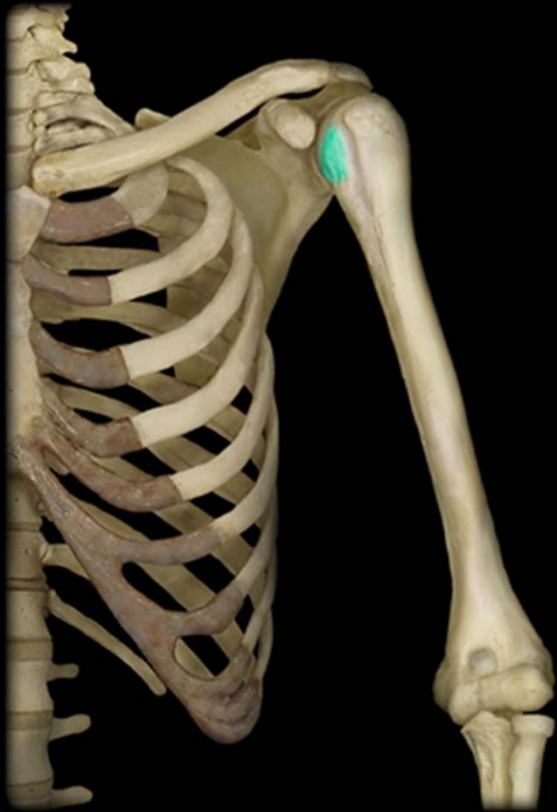

Lesser tubercle



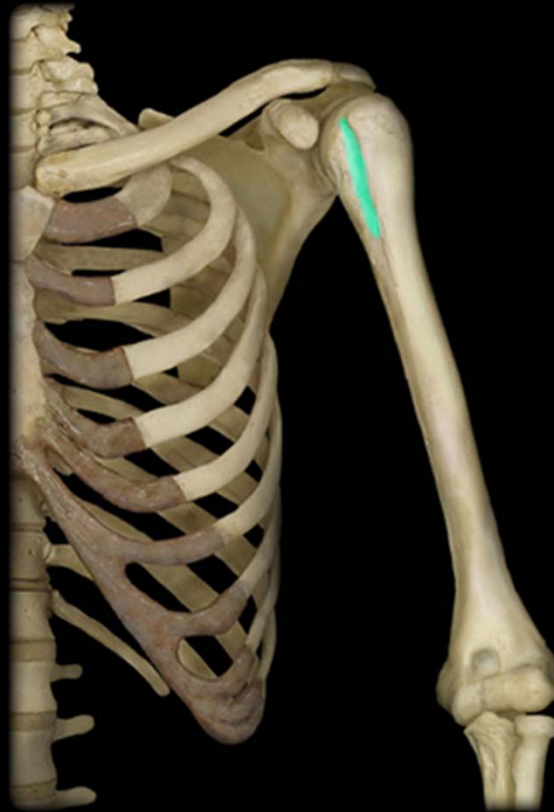

Intertubercular sulcus



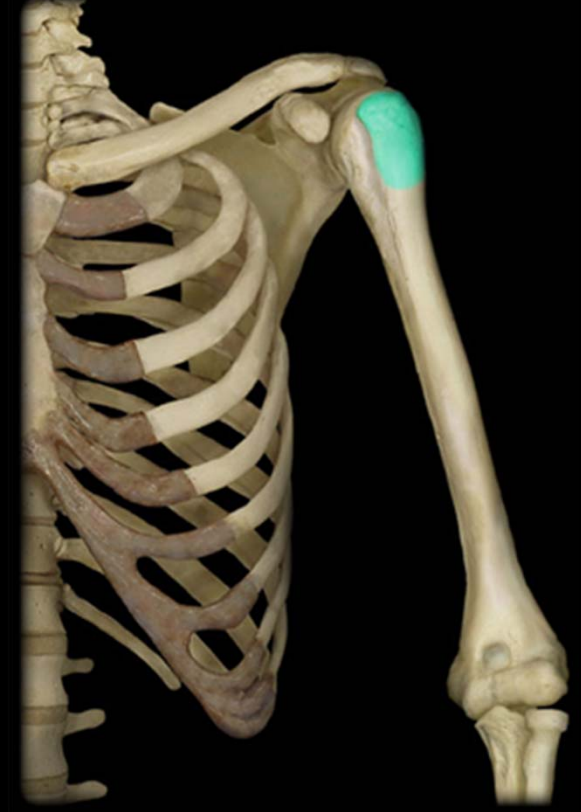

Greater tubercle

Humerus - Distal

Median
epicondyle



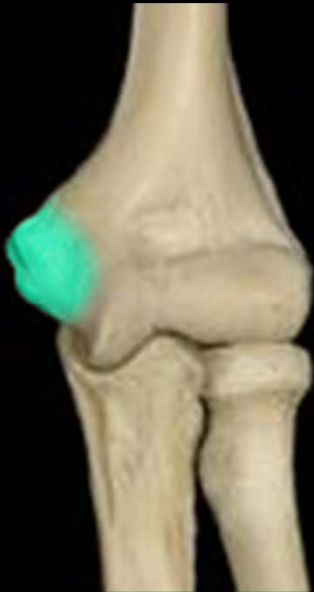

Trochlea



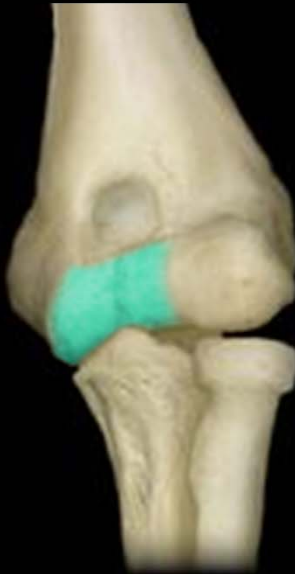

Coronoid
fossa



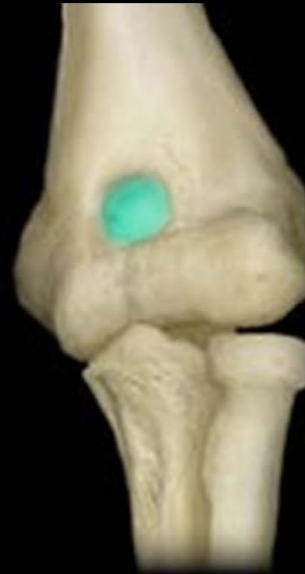

Capitulum



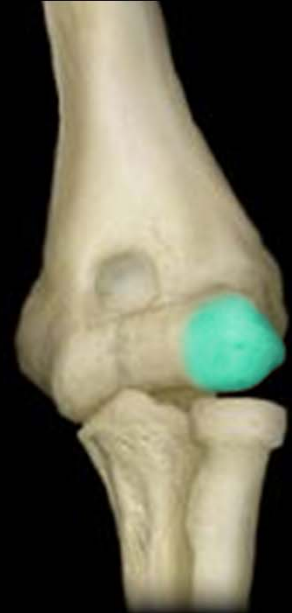

Humerus - Distal



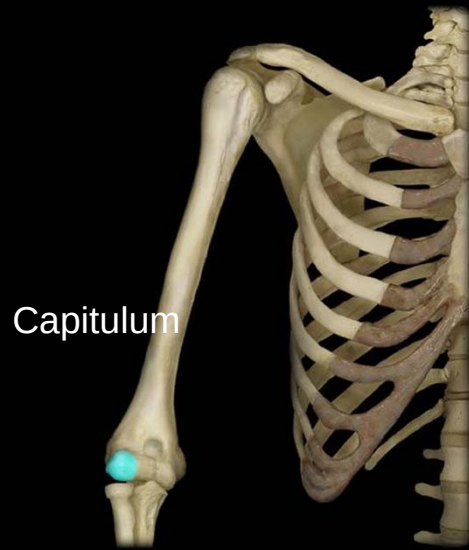

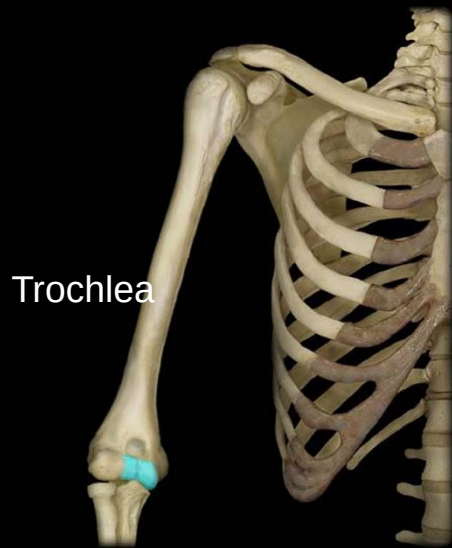

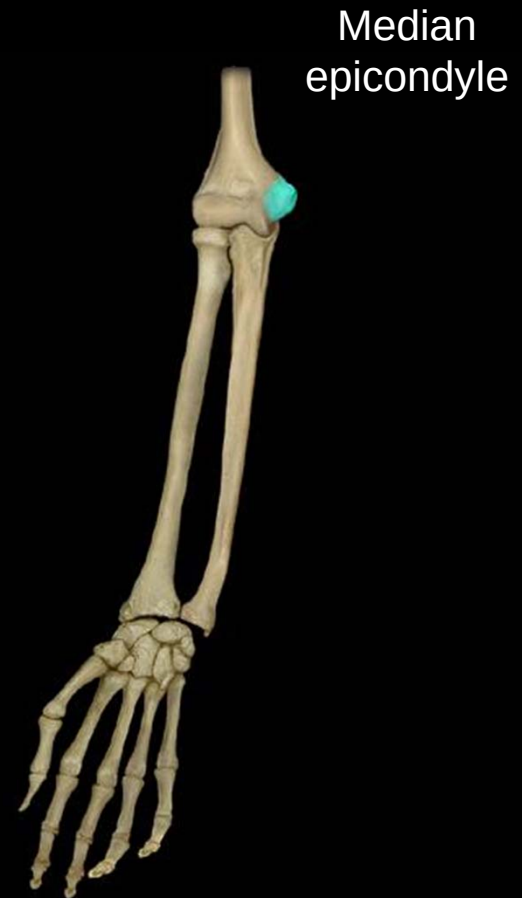

Radius



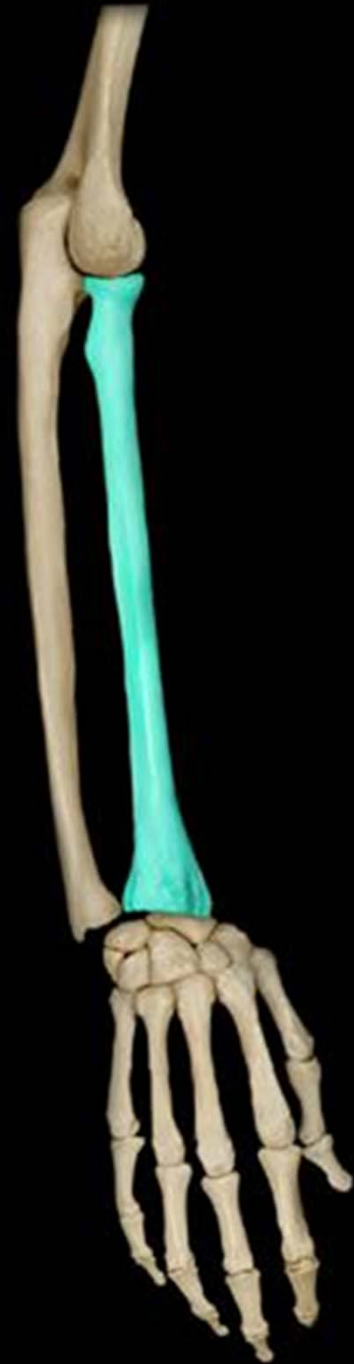

Radius

Head



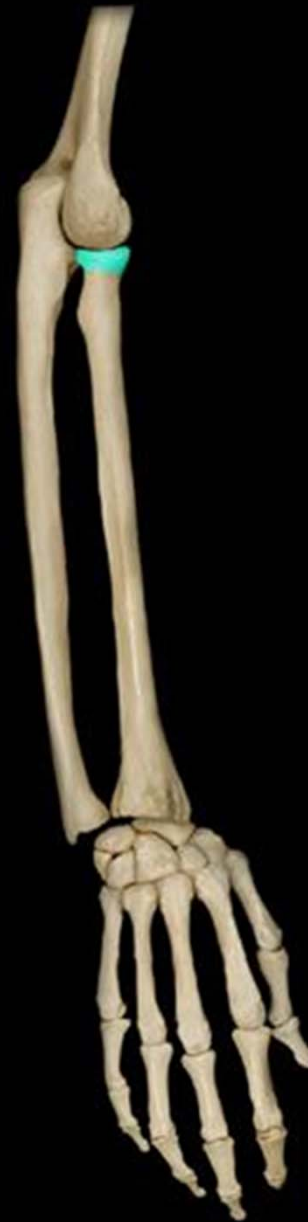

Radius

Radial
tuberosity



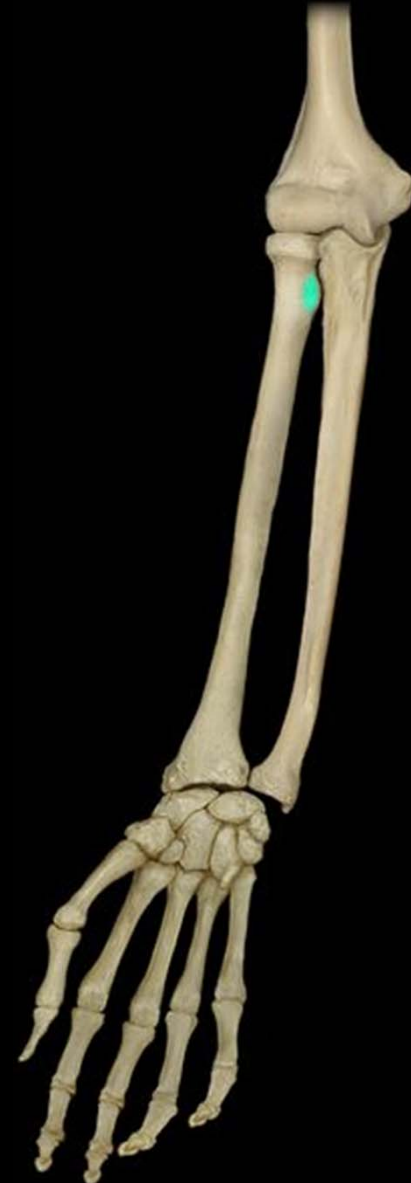

Radius



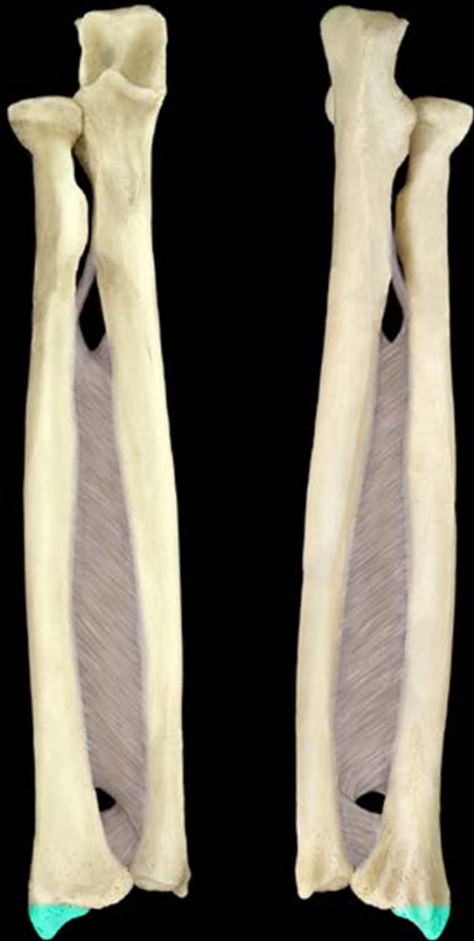

Styloid
process



Ulna



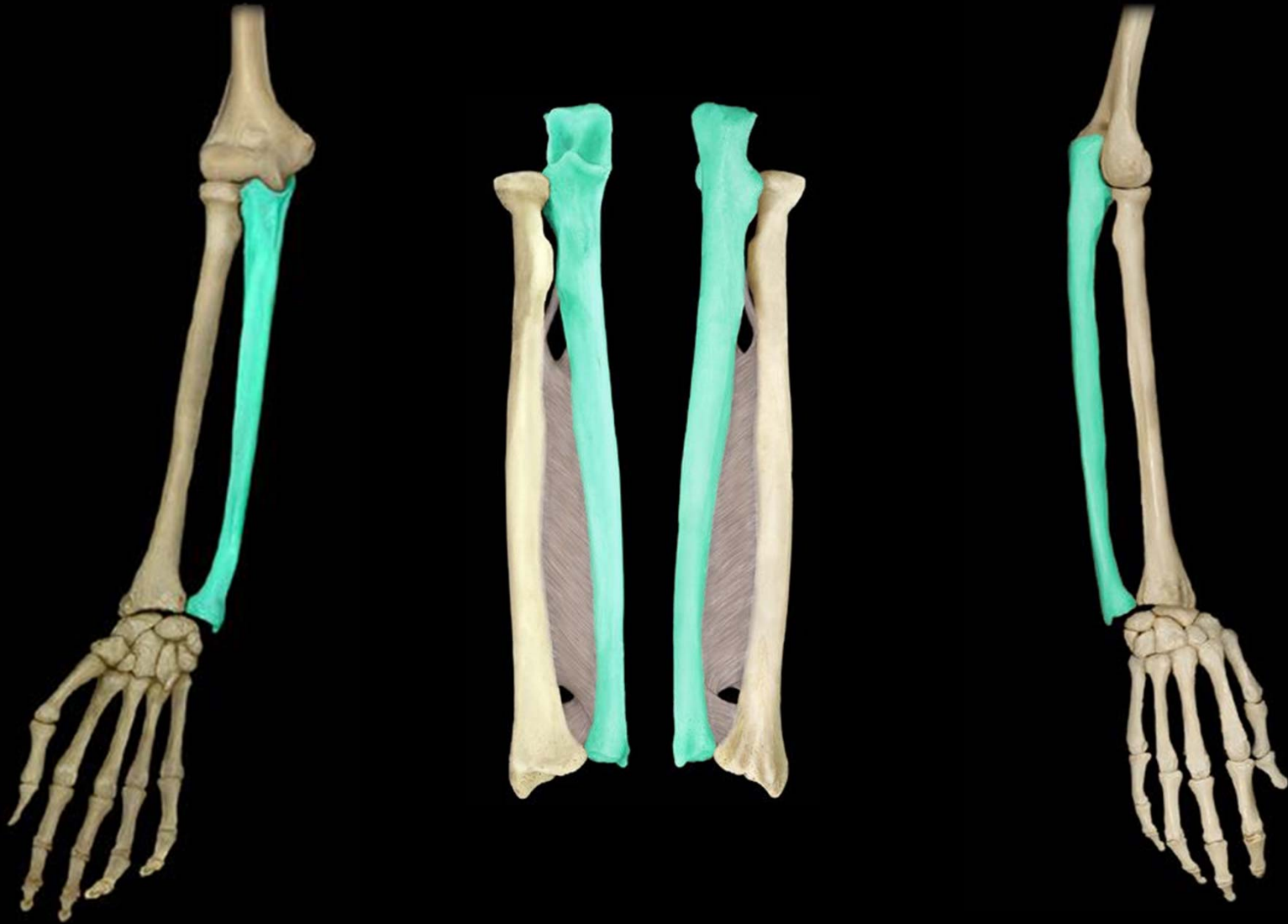

Ulna

Olecranon



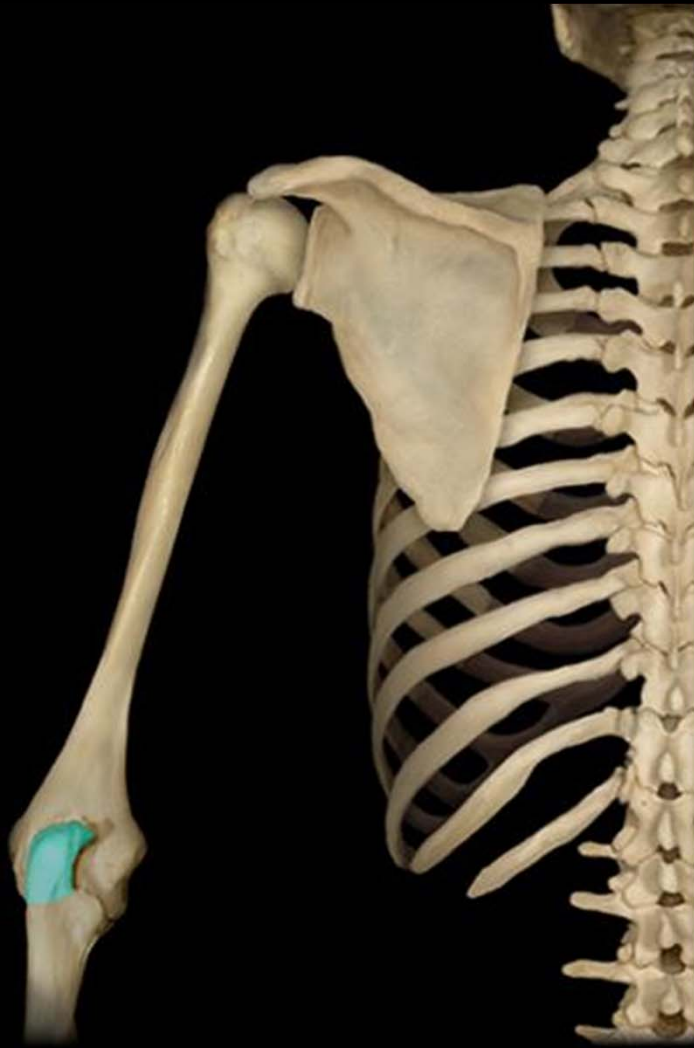

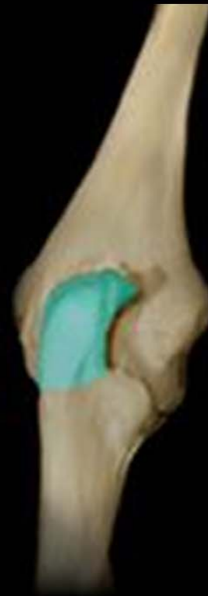

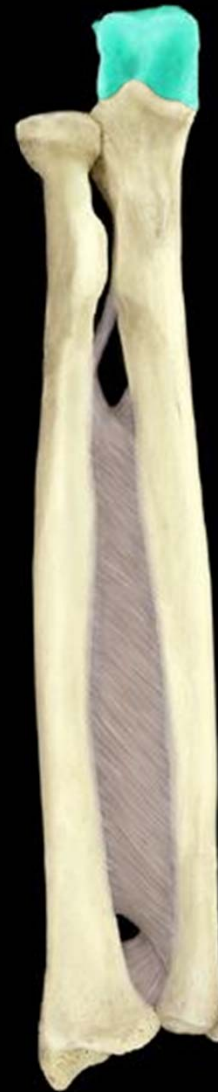

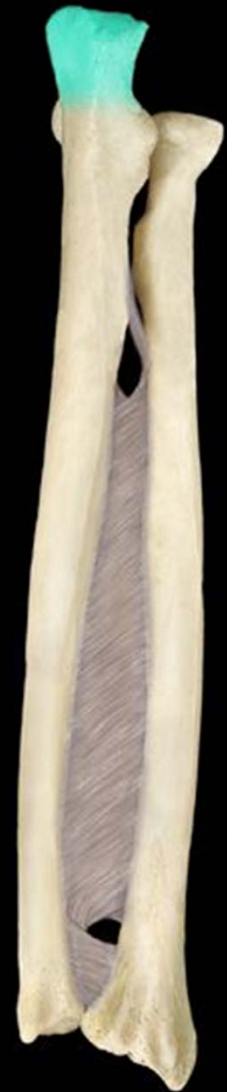

Ulna



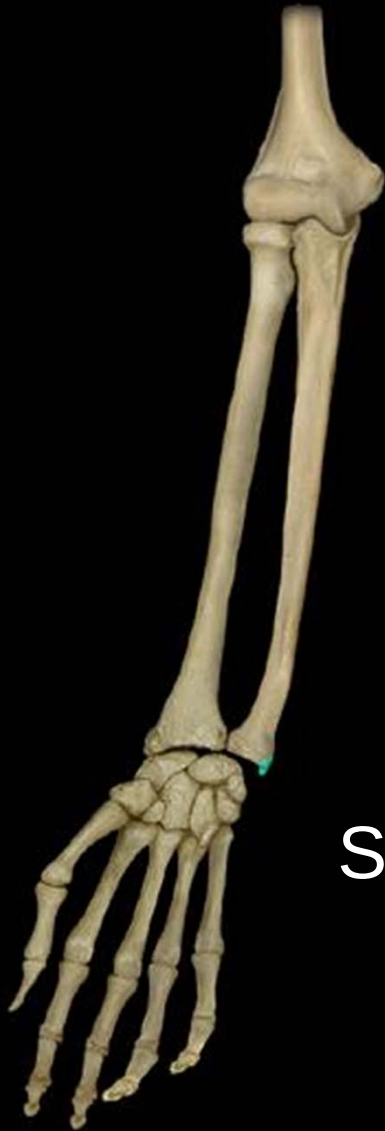

Styloid process



Carpals



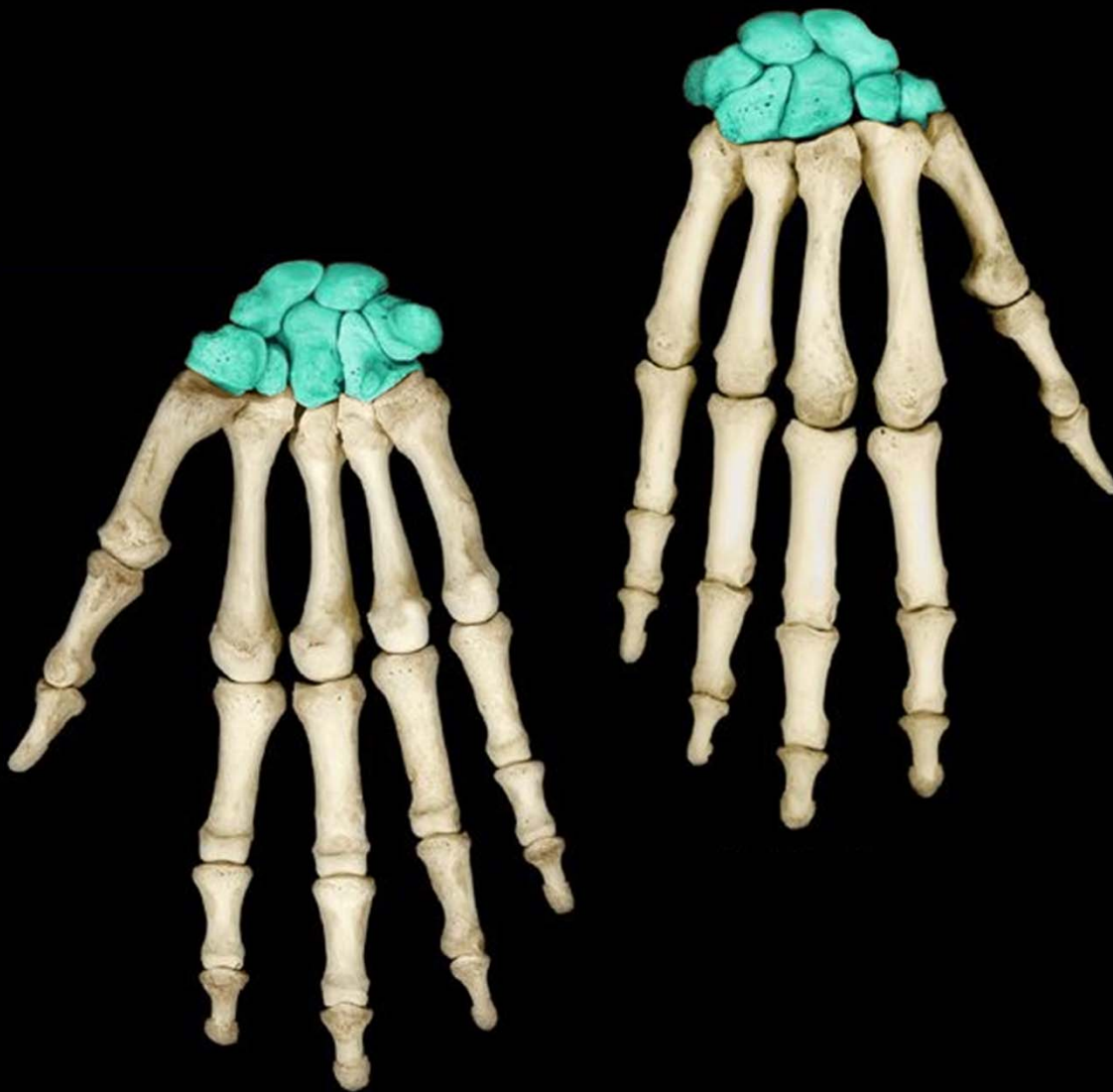

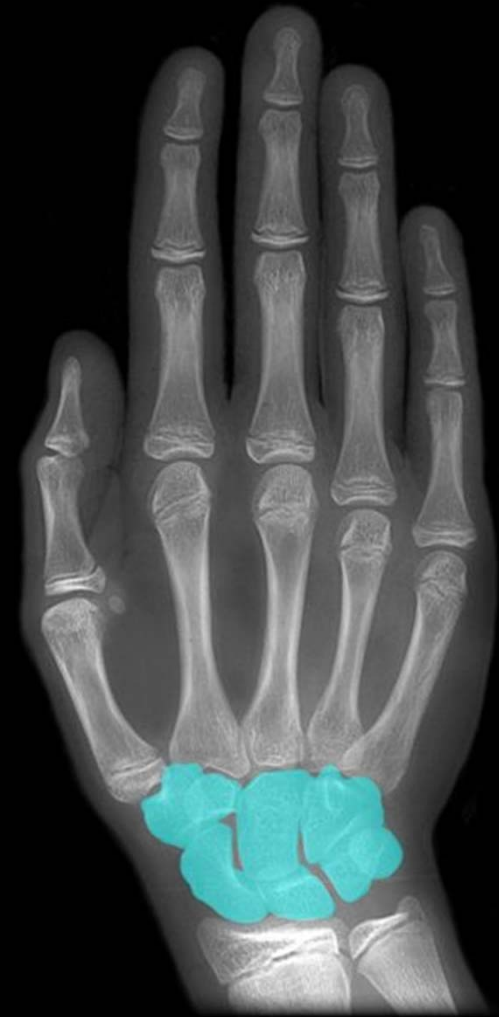

Metacarpals



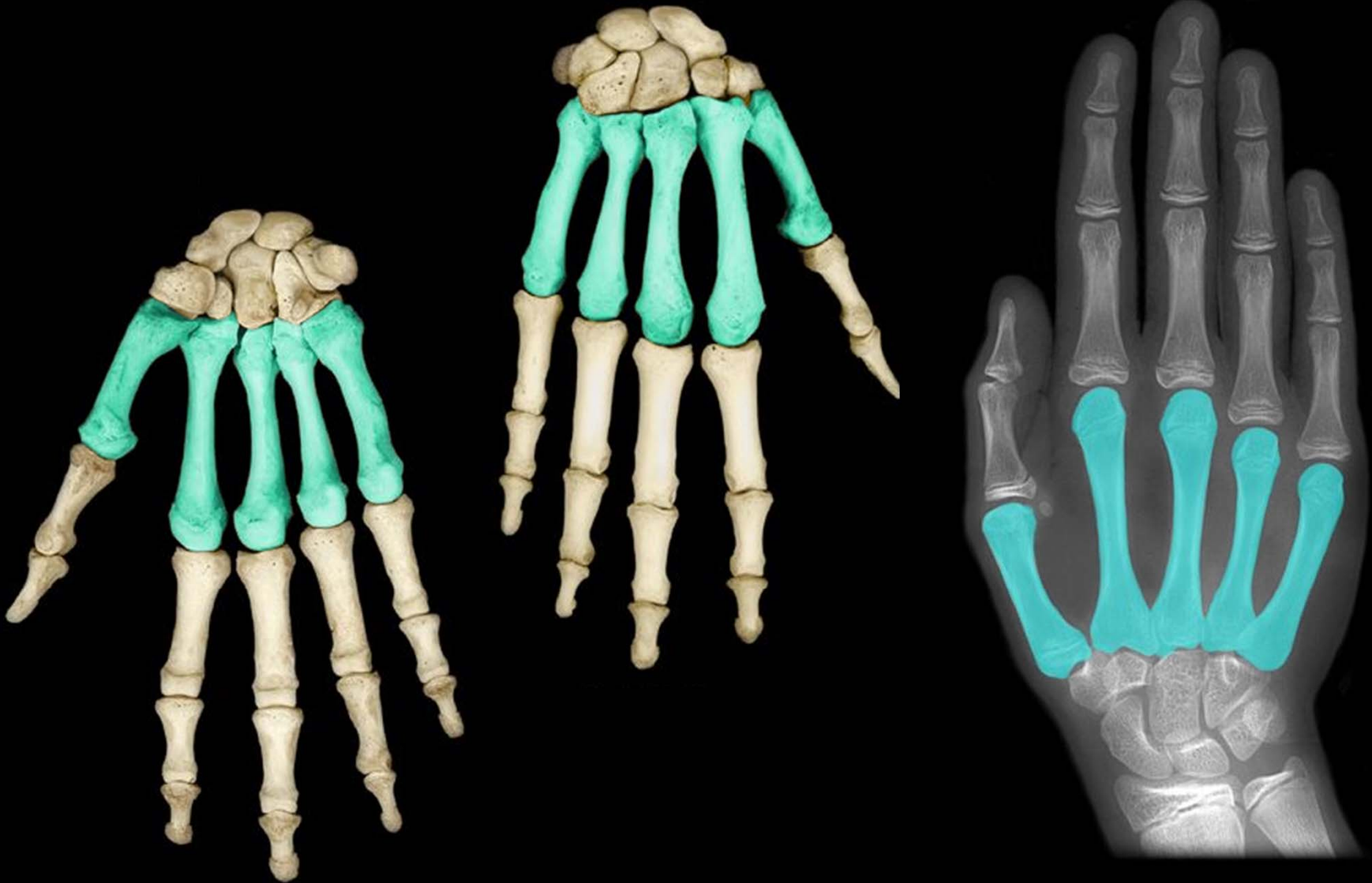

Phalanges



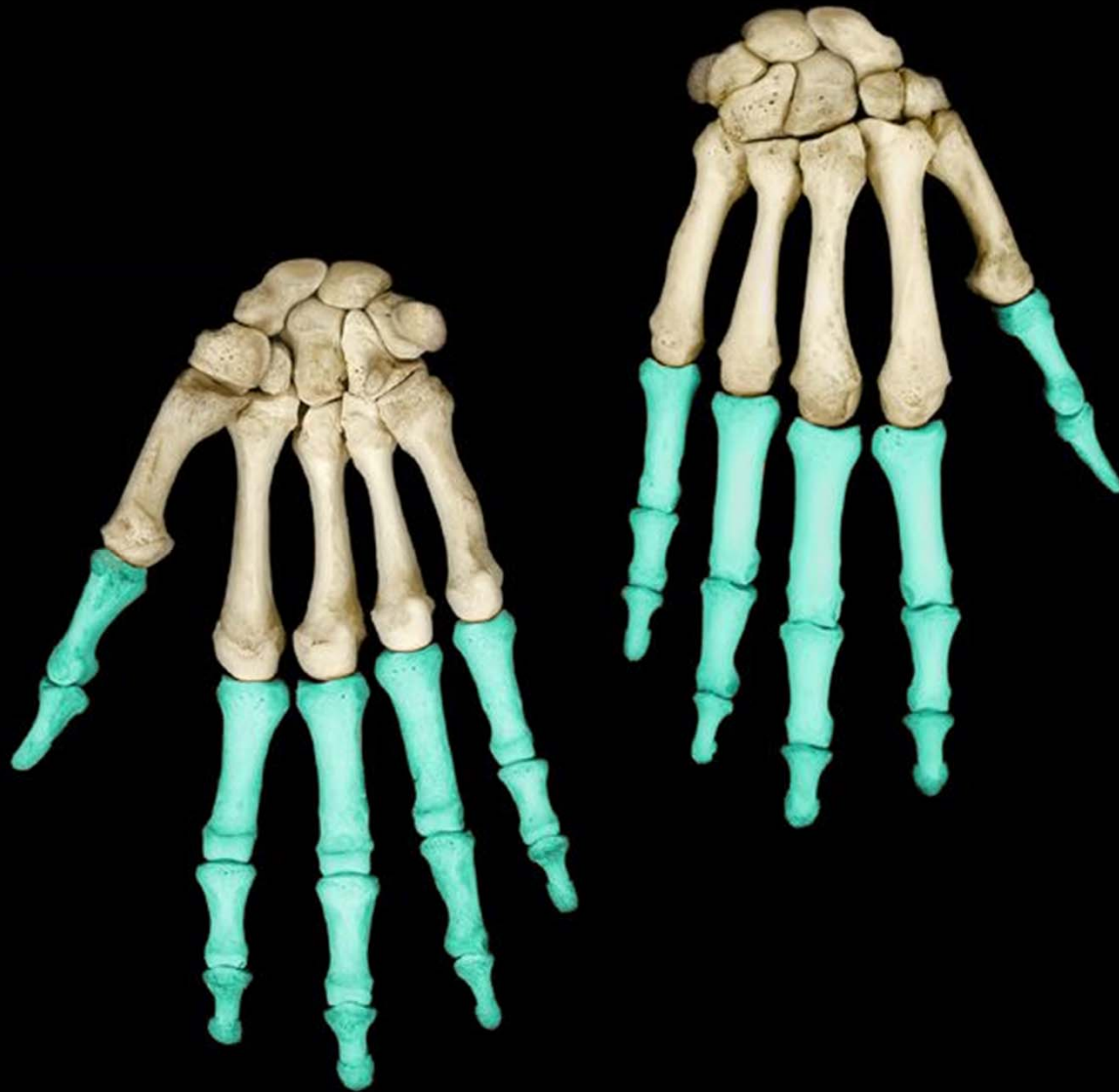

The Pelvis

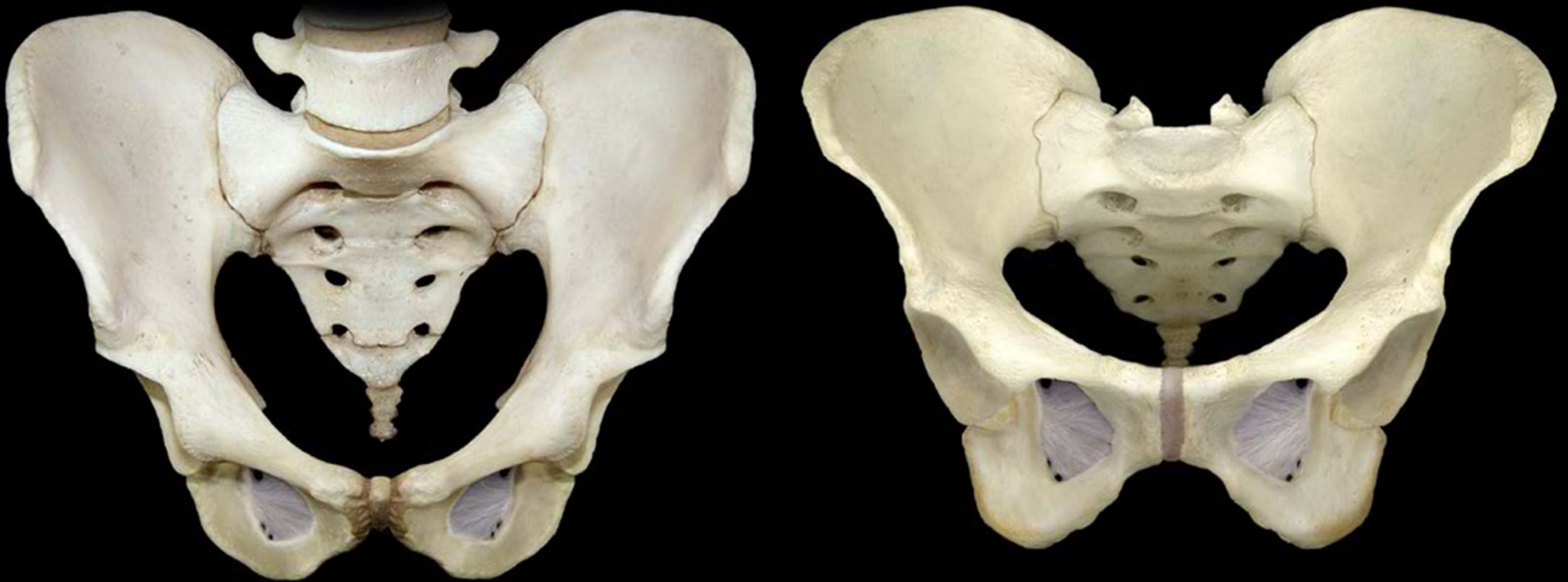

The Pelvis

Pubic symphysis



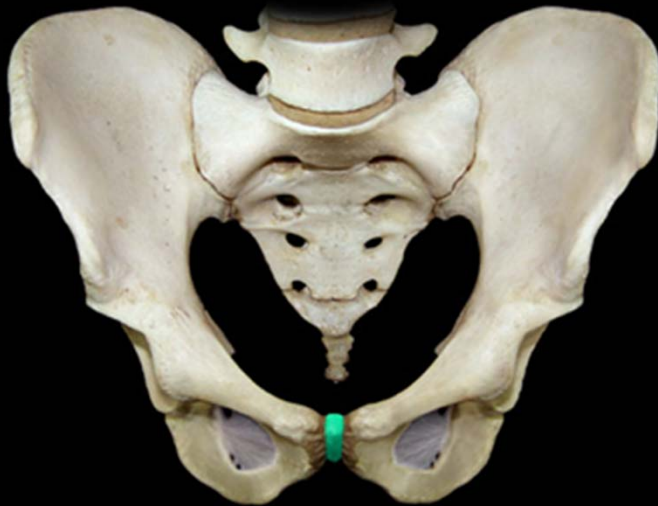

Pelvic inlet



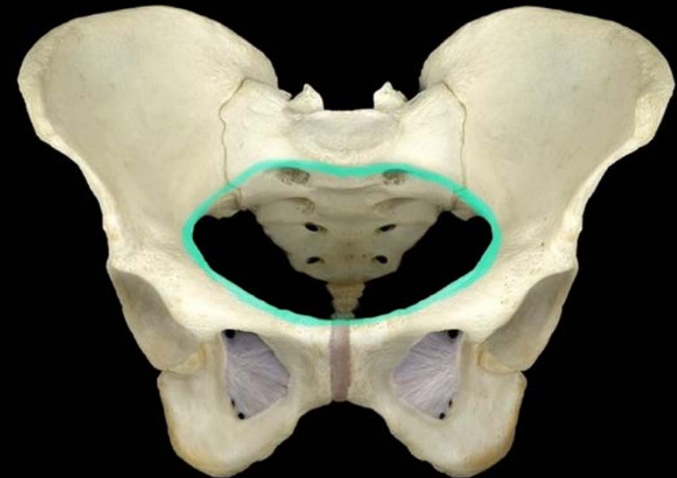

Sacroiliac joint

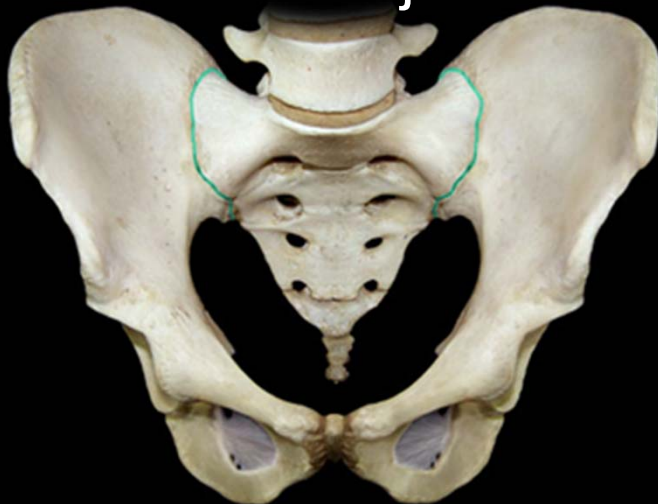

Subpubic angle

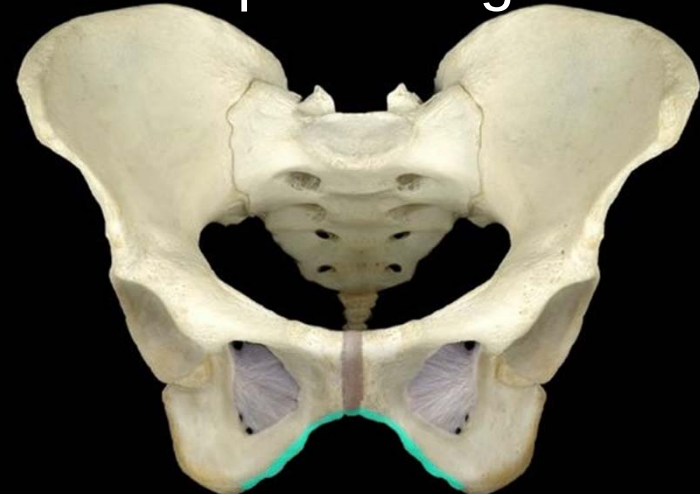

The Pelvis

Ileum



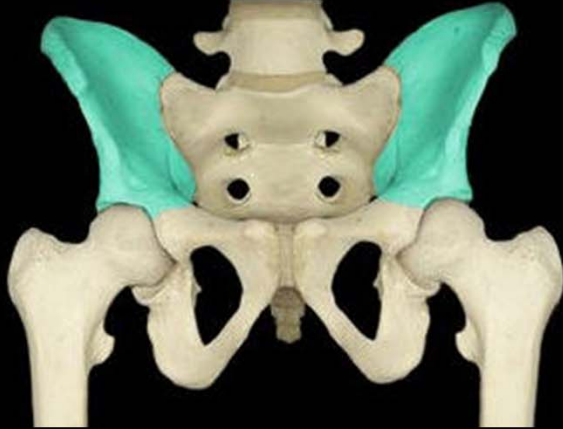

Ischium



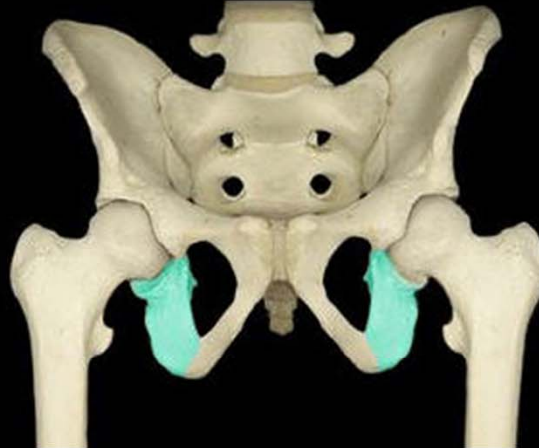

Pubis



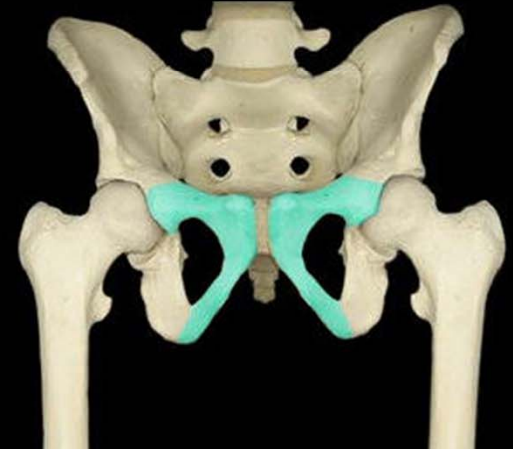

The Pelvis



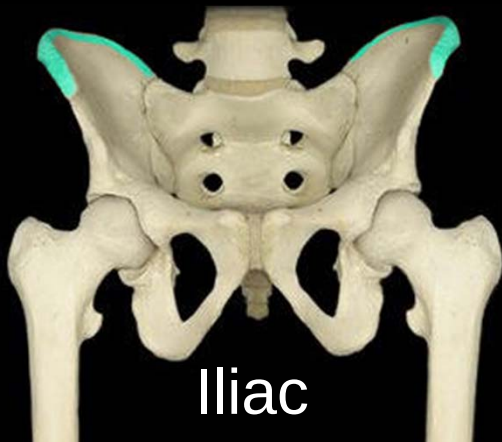

Iliac
crest



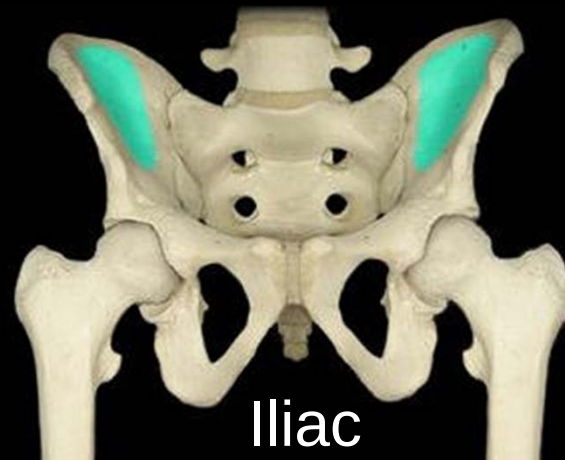

Iliac
fossa



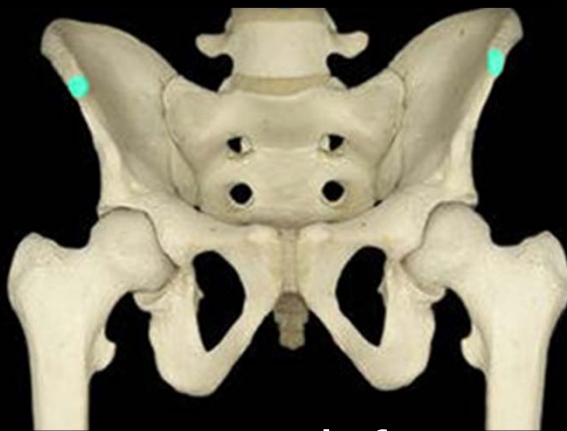

Ant. inf.
iliac spine

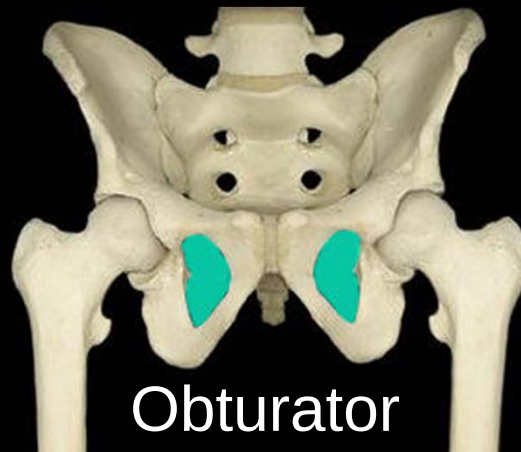

Obturator
foramen

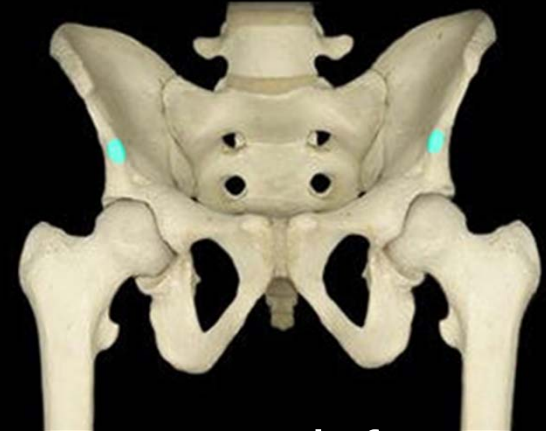

Ant. inf.
iliac spine

Femur



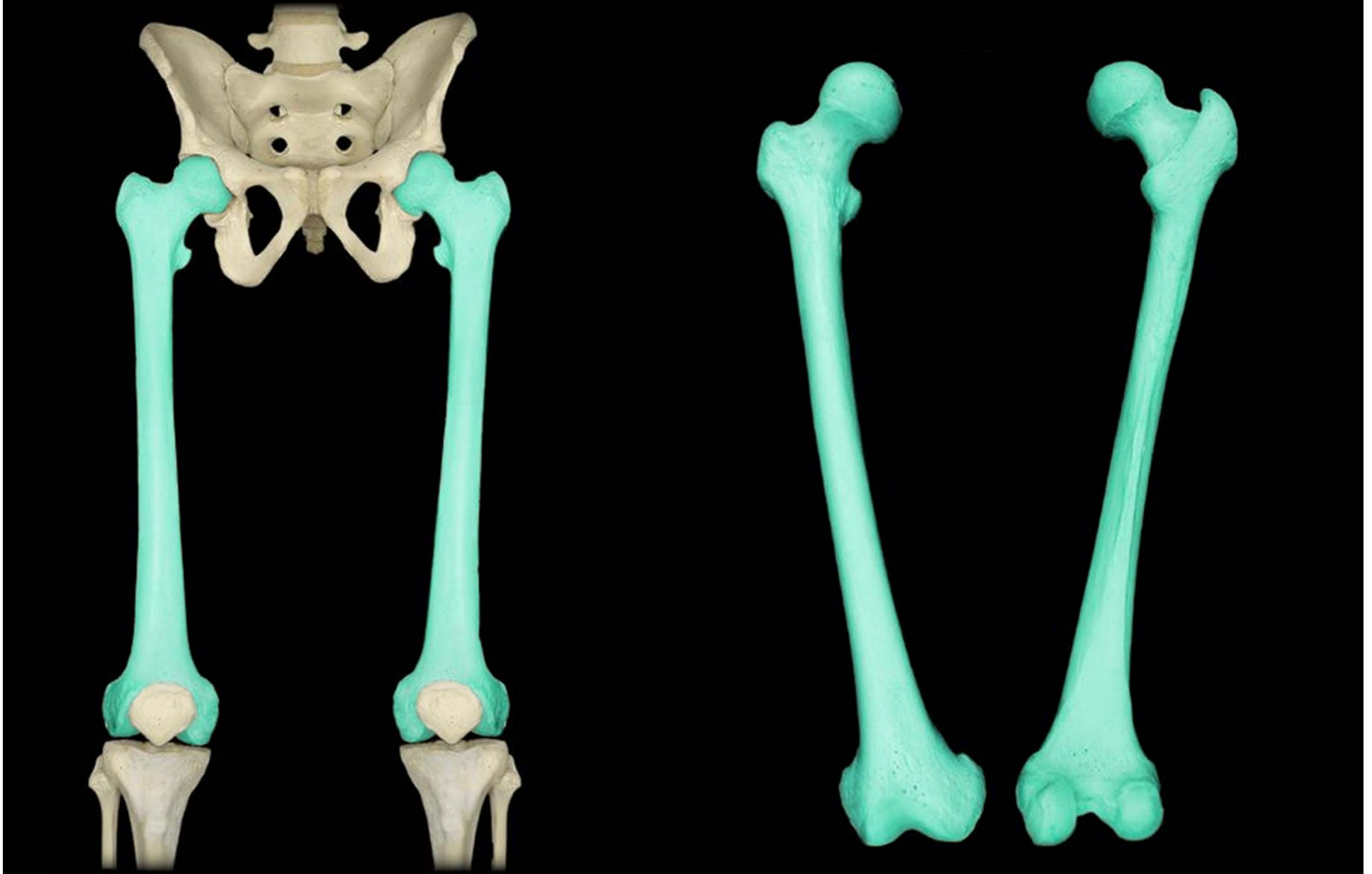

Head of the Femur



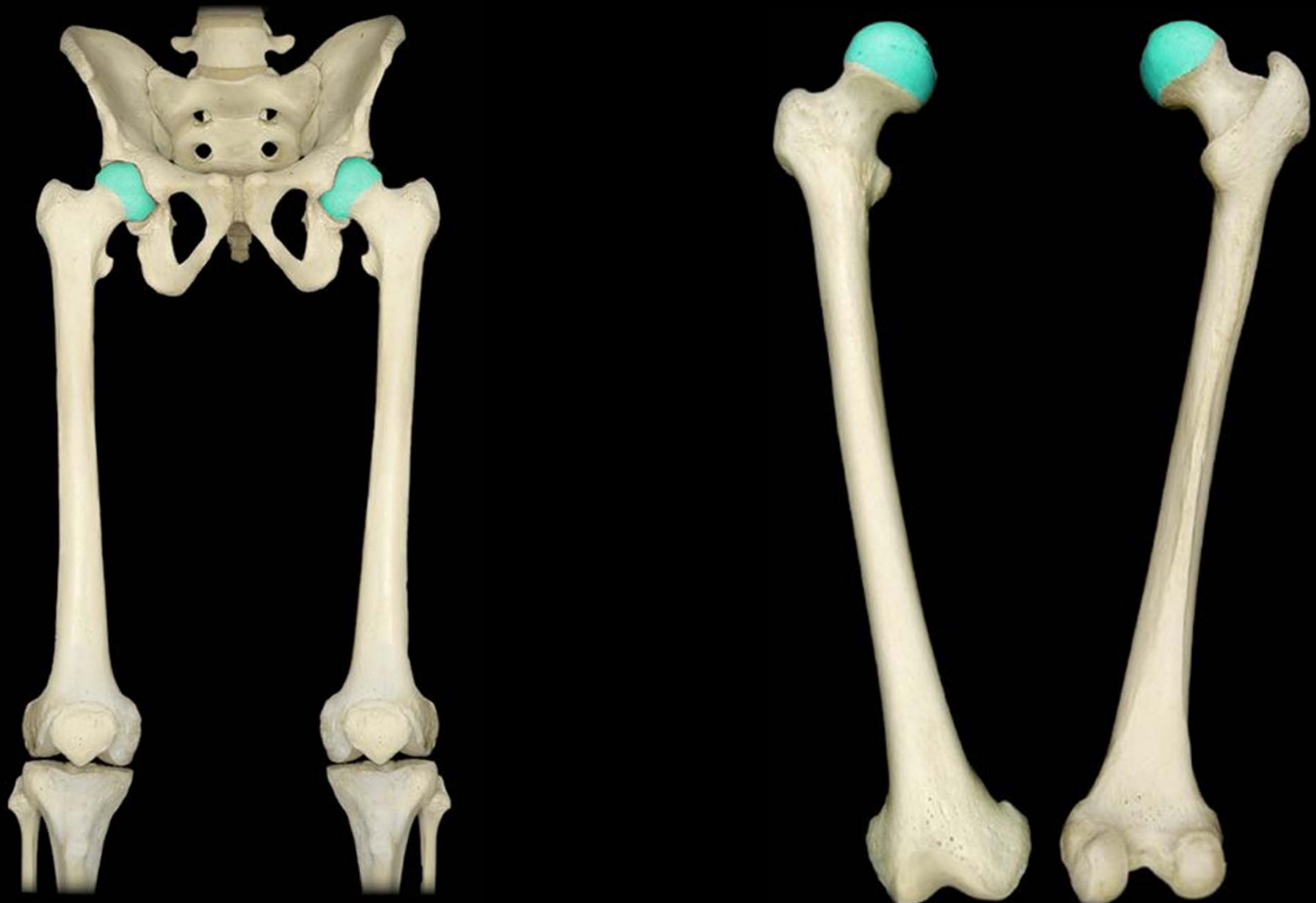

Greater & Lesser Trochanter



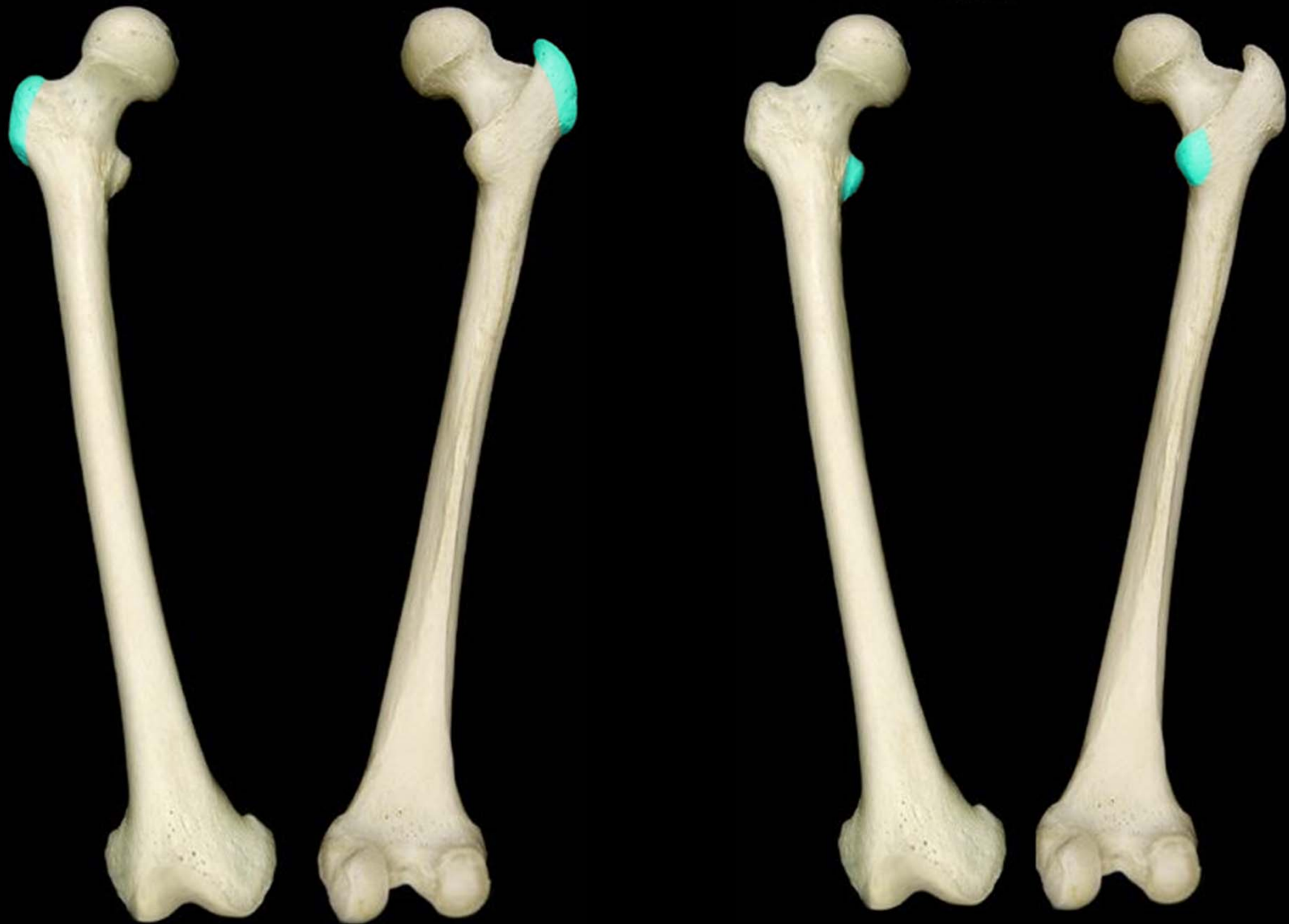

Median condyle



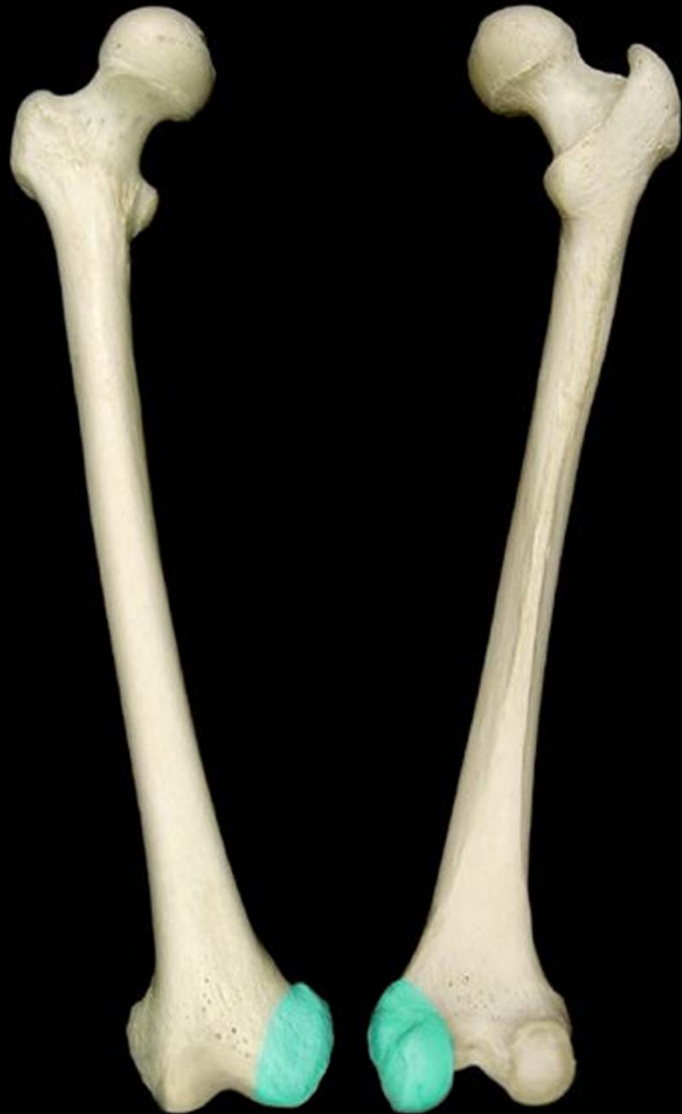

Lateral condyle



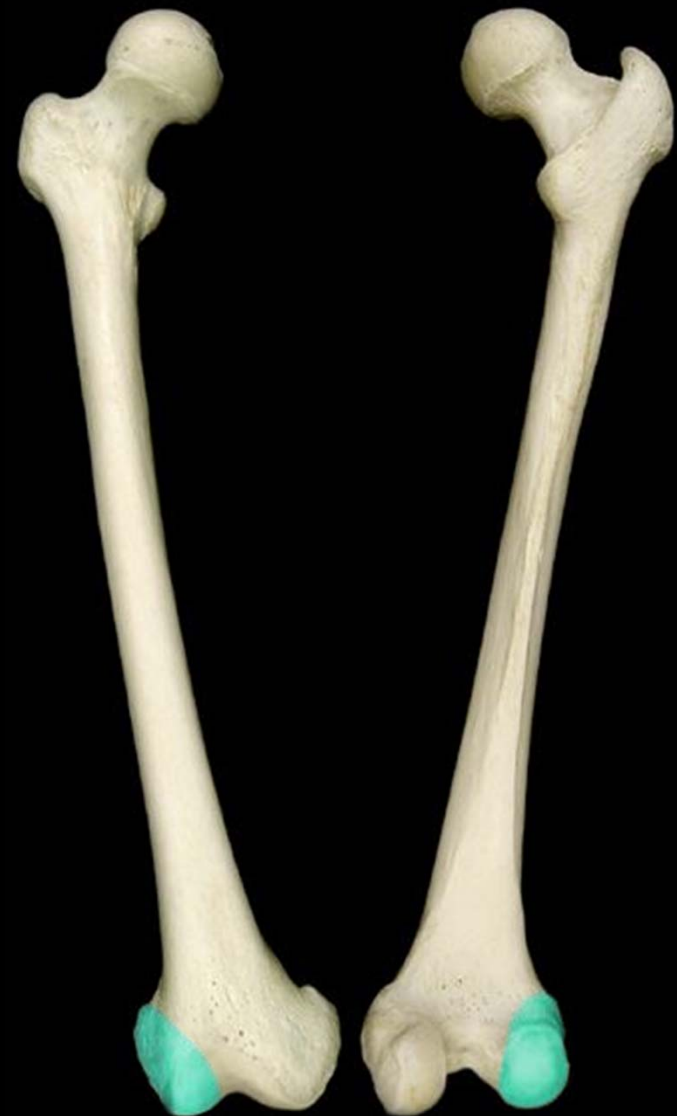

Tibia



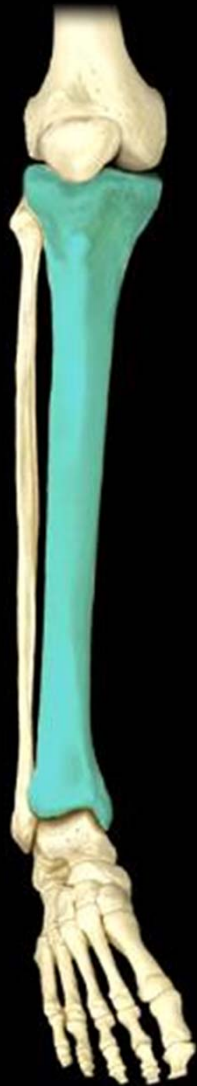

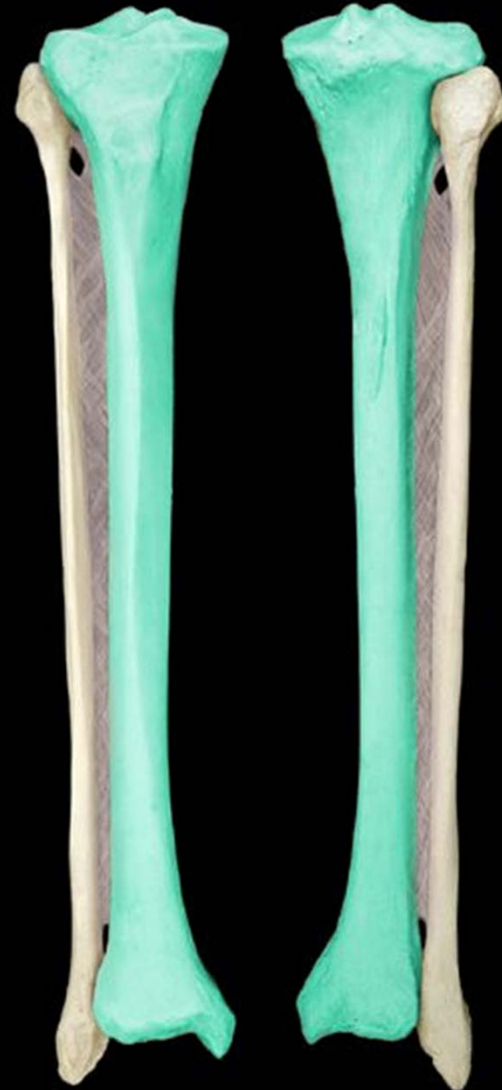

Intercondylar
eminence



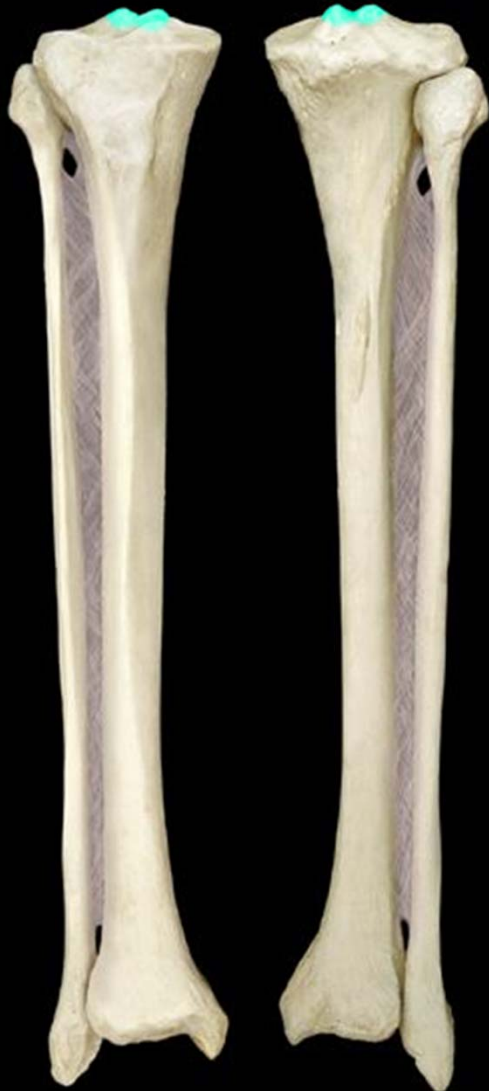

Tibia

Tibial
tuberosity



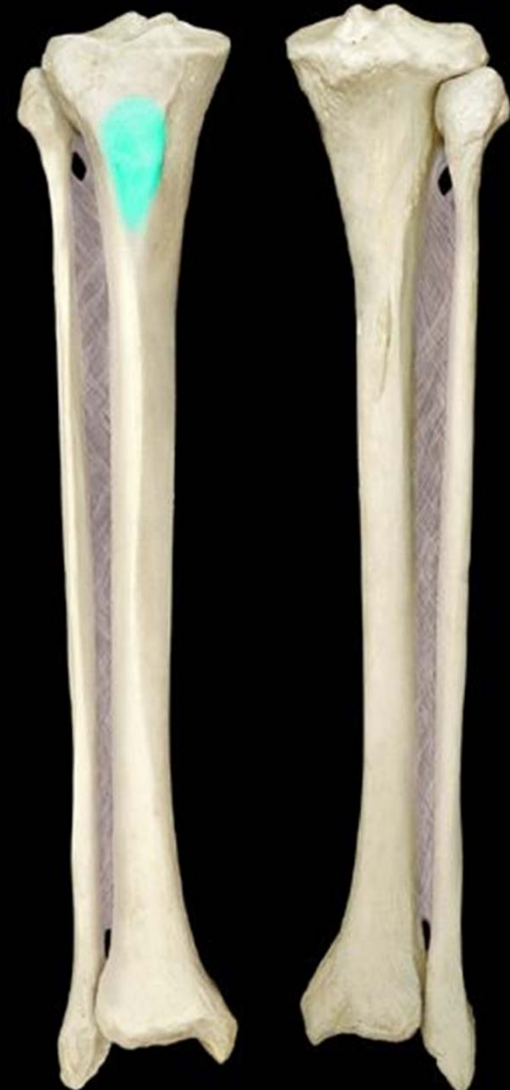

Tibia

Median
malleolus



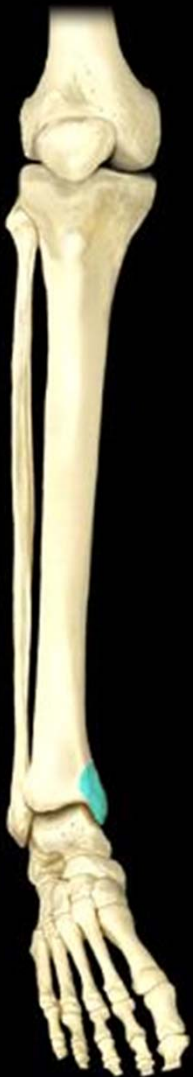

Anterior
crest



Tibial
shaft



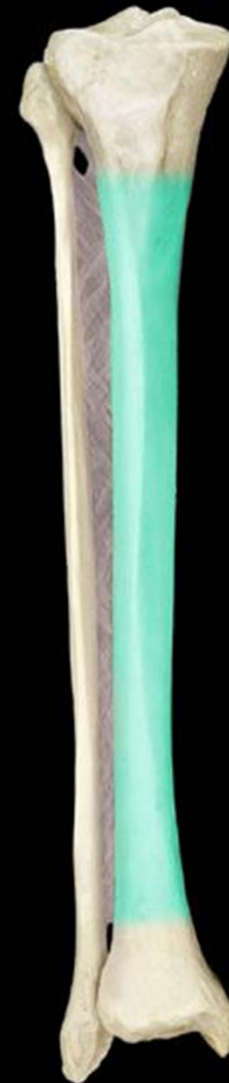

Fibula



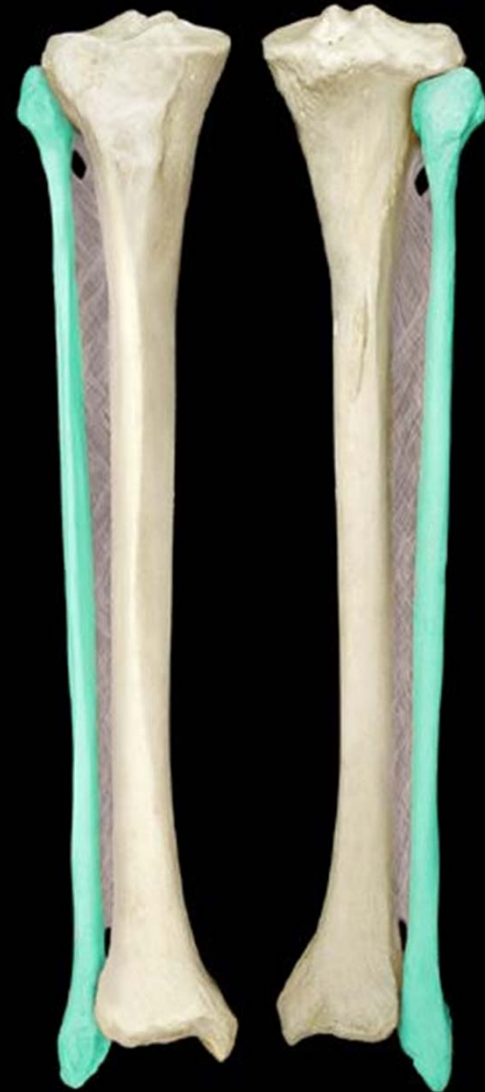

Head of Fibula



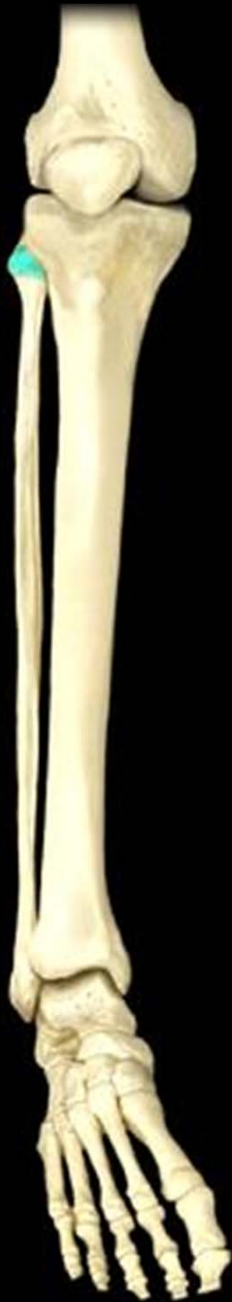

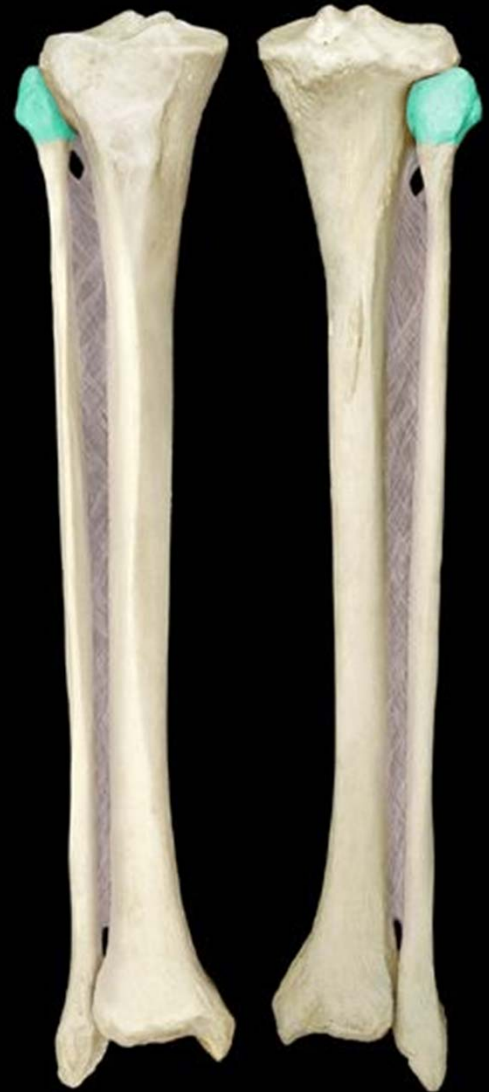

Fibula

Lateral malleolus

Shaft



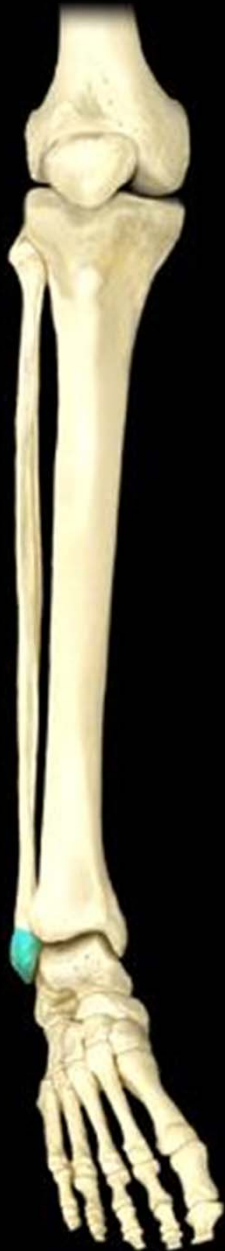

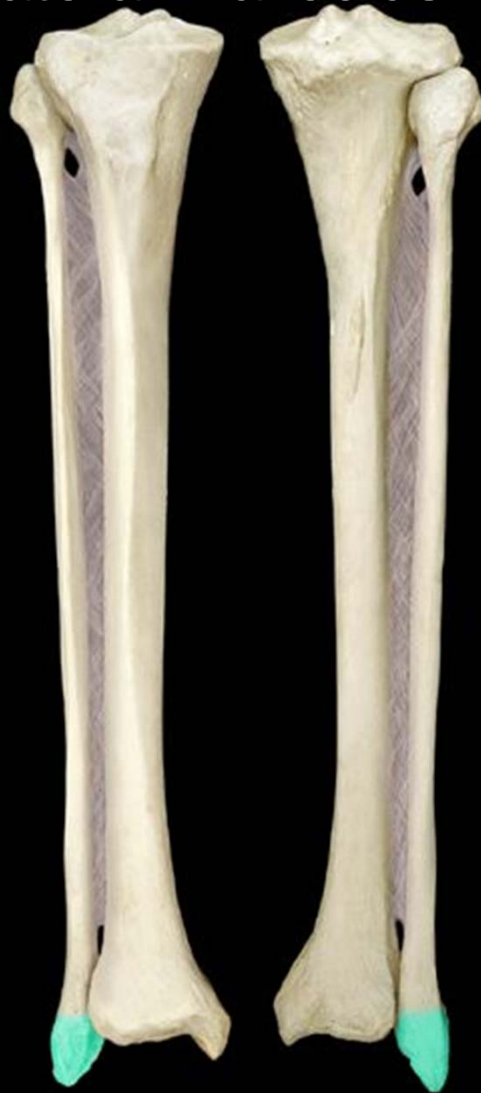

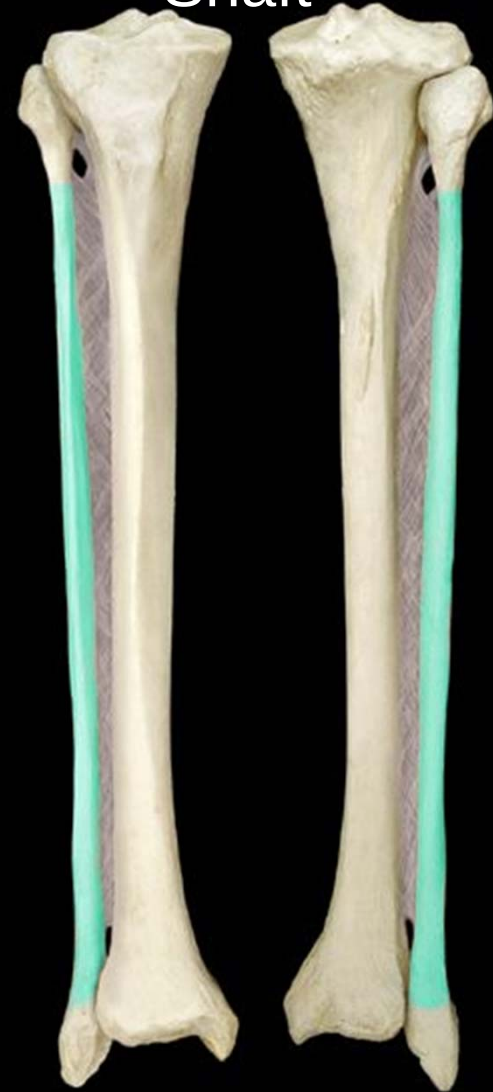

7 Tarsal Bones - Talus



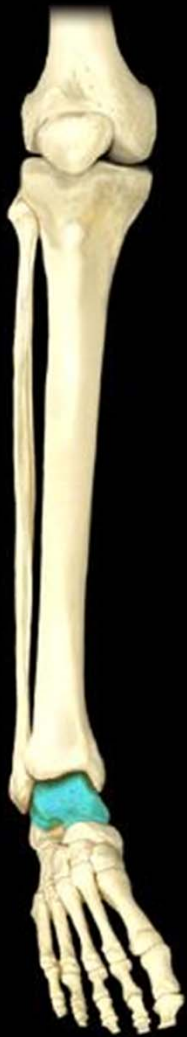

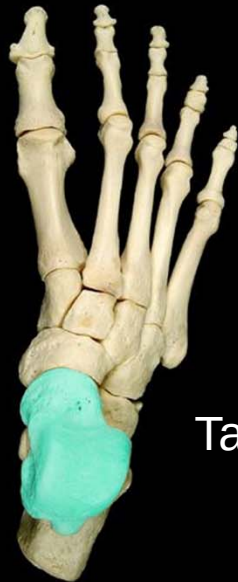

Superior view

Talus



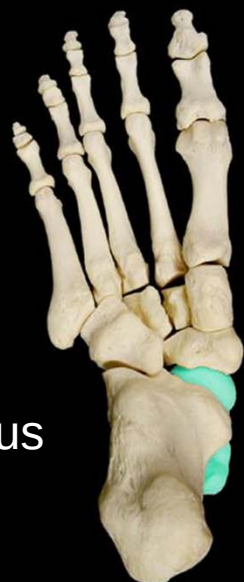

Inferior view



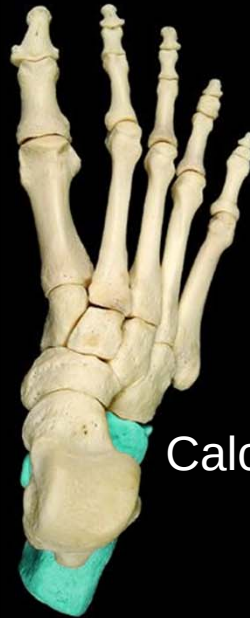

Calcaneus



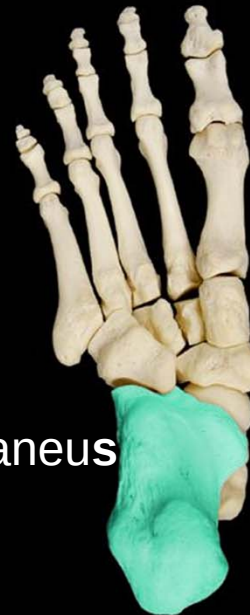

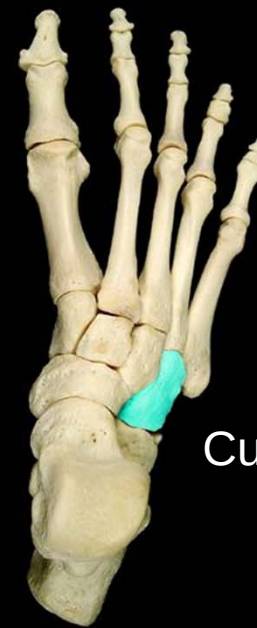

Cuboid



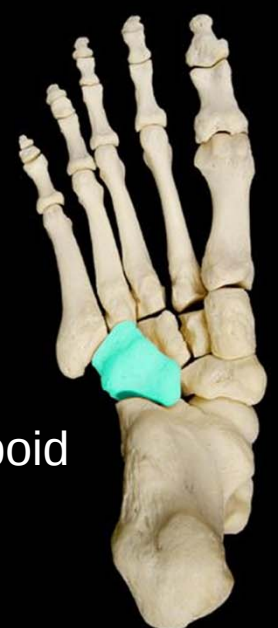

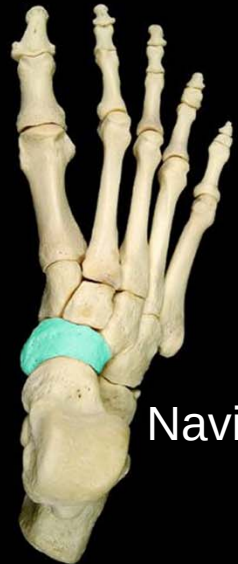

Navicular



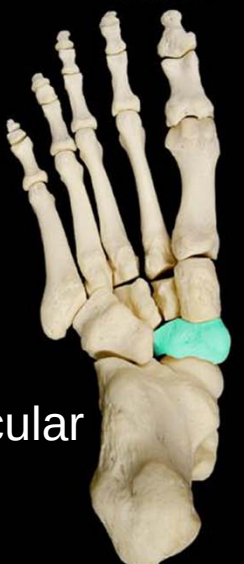

Cuneiforms



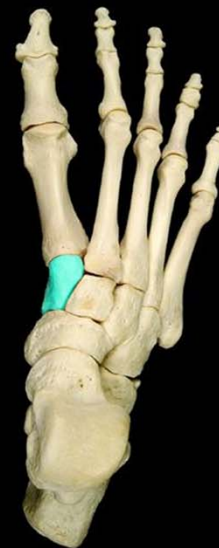

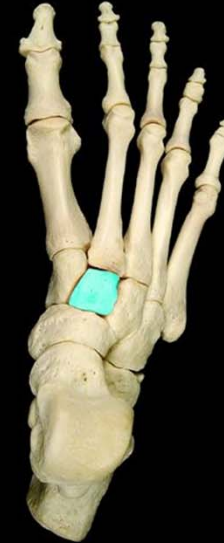

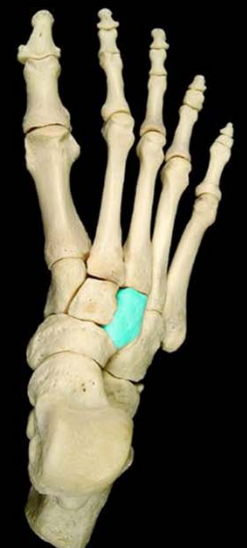

Metatarsals (I thru V)



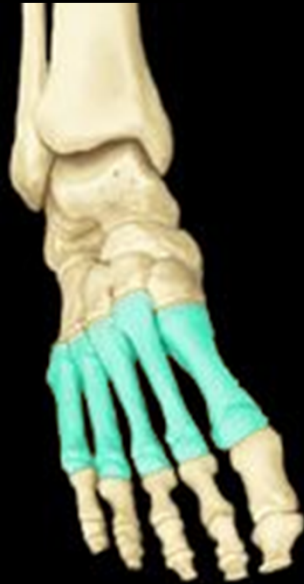

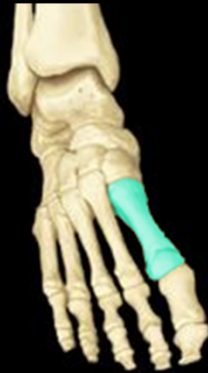

I



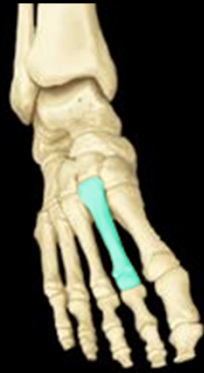

II



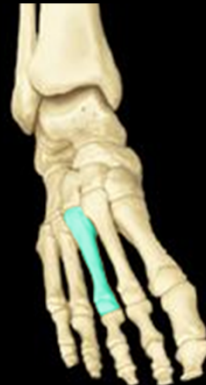

III



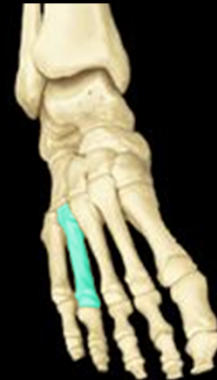

IV



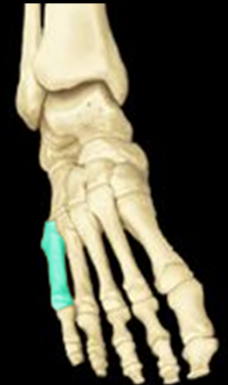

V

Phalanges (14) - pedal



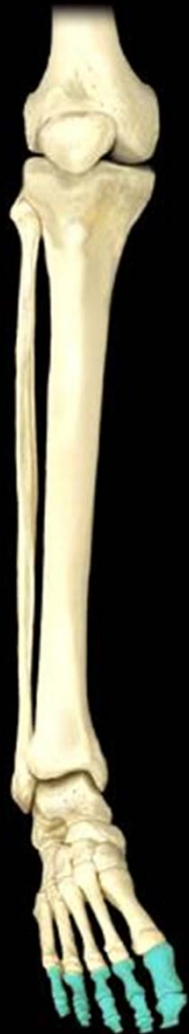

Proximal



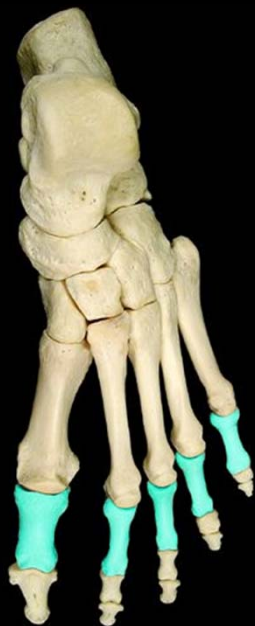

Middle



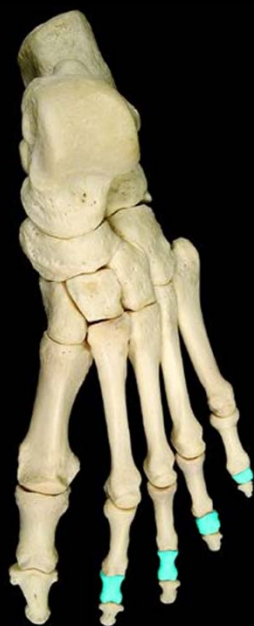

Distal



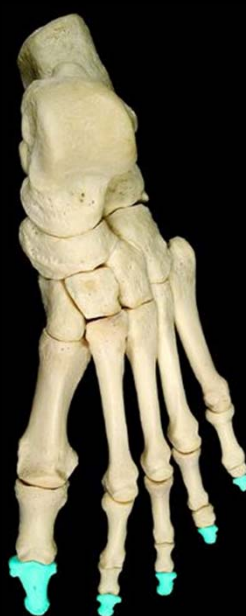

Hallux

Proximal

Distal

